データ集・医学的助言ではありません

# がんとイベルメクチン・フェンベンダゾール・メベンダゾール

## ウィリアム・マキス医師のデータ（2024〜2026年）

公開された患者体験談859件と査読論文の独自集計・分析

**859**
件の体験談を分析

**806**
件ががんに関するもの

**1**
本の査読付き転帰論文（撤回済み）

**シン・キホ（Kiho Shin）**
kihoshin.com

初版
2026年11月

# ご注意ください

**本書は医学的助言ではありません。**ウィリアム・マキス医師が公開した情報を集計・分析したものであり、がんの治療目的でイベルメクチン、フェンベンダゾール、メベンダゾールを服用することを勧めるものではありません。用量も記載していません。

本書のデータのほとんどは**患者の体験談**です。患者がマキス医師に送り、同医師が自身のSubstackで公開したもので、臨床試験で集められたデータではなく、比較対照群もなく、結果は第三者により検証されていません。

これら3剤は、世界のどの国でもがん治療薬として承認されていません。本書の内容を理由に、医師が勧めるがん治療を中止・延期・変更しないでください。これらの薬を検討する場合は、必ず事前に主治医に相談してください。イベルメクチンは他の薬と相互作用することがあり、高用量では神経症状を含む重い副作用が起こることがあります。

著者はマキス医師と関係がなく、本書の作成にあたり同医師やこれらの薬の製造・販売業者から対価を受け取っていません。

# 目次

1 ウィリアム・マキス医師について
2 査読付き論文
3 体験談データセット
4 患者の内訳
5 薬剤と服用期間
6 報告された結果
7 数字の読み方
8 結論
付録A　がん体験談の一覧
付録B　その他の疾患
出典

# 1. ウィリアム・マキス医師について

ウィリアム・マキス（William Makis）医師は、放射線診断学と核医学の研修を受けたカナダの医師です。2013〜2018年にPubMed収載誌に約45本の論文を発表しており、その多くはPET/CT画像診断や神経内分泌腫瘍の核医学治療（$^{177}$Lu-DOTATATE、$^{131}$I-MIBG）に関する症例報告です。2025年の論文では所属をアルバータ州保健サービス・クロスがん研究所（エドモントン）としています。

2023年からSubstackのニュースレター「Makis Health」（makisw.substack.com）を執筆し、2024年以降、主にがんについてのイベルメクチン、フェンベンダゾール、メベンダゾールの体験談を多数公開しています。同医師は「9,000人以上のがん患者を支援した」「1,000件以上の成功例（完全版686件、短い体験談345件）を公開している」と述べています。

本書は、マキス医師自身が公開したデータのみを使用しています。すなわち、このテーマに関する同医師の査読論文と、Substack上の体験談です。

# 2. 査読付き論文

PubMedで著者「Makis W」を検索すると（2026年11月16日実施）、これら3剤のいずれかについて患者の転帰を報告したマキス医師の論文は1本です。このほか、PubMed非収載の学術誌に治療プロトコル論文が1本あります。

## 2.1 フェンベンダゾール症例集積（2025年、撤回済み）

| 項目 | 内容 |
|---|---|
| **文献** | Makis W, Baghli I, Martinez P. *Fenbendazole as an Anticancer Agent? A Case Series of Self-Administration in Three Patients.* Case Reports in Oncology 2025;18(1):856–863. doi:10.1159/000546362. PMID 40605964 |
| **患者** | 進行がん患者3名（乳がん、前立腺がん、メラノーマ） |
| **薬剤** | フェンベンダゾール（自己判断で服用）。化学療法以外の他の治療と併用 |
| **報告された結果** | 完全寛解2名、ほぼ完全寛解1名。副作用の報告なし。経過観察期間11か月～約3年にわたり寛解を維持 |
| **著者の結論** | 「フェンベンダゾールはがん治療への転用における新たな有望な選択肢となる可能性があり、さらなる臨床研究が必要である」 |
| **現状** | 出版社と編集者により**撤回**（Case Rep Oncol 2026;19(1):169、2026年1月21日）。マキス医師は、撤回理由は未申告の利益相反があったとする指摘であり、事実ではないと反論しています。 |

> 注：この論文はフェンベンダゾールのみを扱っており、イベルメクチンは対象外です。患者は他の治療も併用していたため、どの治療が寛解をもたらしたかは示せません。

## 2.2「ハイブリッド・オーソモレキュラー・プロトコル」（2024年）

2024年9月、マキス医師はイリエス・バグリ、ポール・マリック各氏らと共著で、*Journal of Orthomolecular Medicine*に論文（報道によるタイトルは *Mitochondrial-Stem Cell Connection in Cancer Treatment: A Hybrid Orthomolecular Protocol*）を発表しました。イベルメクチン、メベンダゾール、フェンベンダゾールを含む治療プロトコルを提案するもので、プロトコルと文献レビューであり、**新たな患者転帰データは含まれていません。**ファクトチェック団体Science Feedbackは、この論文が臨床試験ではなく前臨床研究と逸話的報告に基づいていると評価しています。

## 2.3 まとめ

2026年11月時点で、マキス医師によるイベルメクチンのがんに対する査読付き臨床研究はありません。これらの薬について同医師が査読誌で報告した唯一の転帰データ（3名、フェンベンダゾール）は撤回されています。本書のその他のデータはすべてSubstackの体験談です。

# 3. 体験談データセット

## 3.1 データの収集方法

「Makis Health」の年別投稿一覧（サイトマップ）2023〜2026年分（計2,910投稿）を取得し、タイトルに「Testimonial」を含む投稿をすべて抽出しました。該当は**859件**で、2024〜2026年に公開されたものです。タイトルはほぼ一定の形式で書かれています。例：

> *"IVERMECTIN and FENBENDAZOLE Testimonial – 60 year old USA man diagnosed with Stage 4 Prostate Cancer Gleason 9 and bone metastases. PSA dropped from 141 to 0.25 in 3 months!"*
> *（イベルメクチンとフェンベンダゾールの体験談：ステージ4前立腺がん・骨転移と診断された米国の60歳男性。3か月でPSAが141から0.25に低下）*

各タイトルから、薬剤、年齢、性別、地域、がんの種類、ステージ、服用期間、*タイトルに記載された*結果を抽出しました。結果はキーワードにより5つに分類しています。

- **がん消失・寛解**：cancer-free、NED（病変なし）、remission、「消えた」などの記載
- **改善・縮小**：腫瘍の縮小、腫瘍マーカーの低下などの改善の記載
- **安定**：stable、進行なしなどの記載
- **死亡**：死亡の記載
- **記載なし**：タイトルに結果の記載がない（「6か月後の報告」など）

分析はタイトルのみに基づいています。本文には画像検査や血液検査、患者本人の言葉が含まれることが多く、一部は有料購読者限定です。本文の内容はタイトルより多くを語ることも、少なく語ることもあります。複数の短い体験談を1つのタイトルにまとめた投稿は1件として数えています。

## 3.2 データセットの規模

| | 投稿数 |
|---|---|
| 体験談の投稿（合計） | 859 |
| … うち、がんに関するもの | 806（94%） |
| … うち、その他の疾患（認知症、ライム病、乾癬、関節炎など） | 53（6%） |

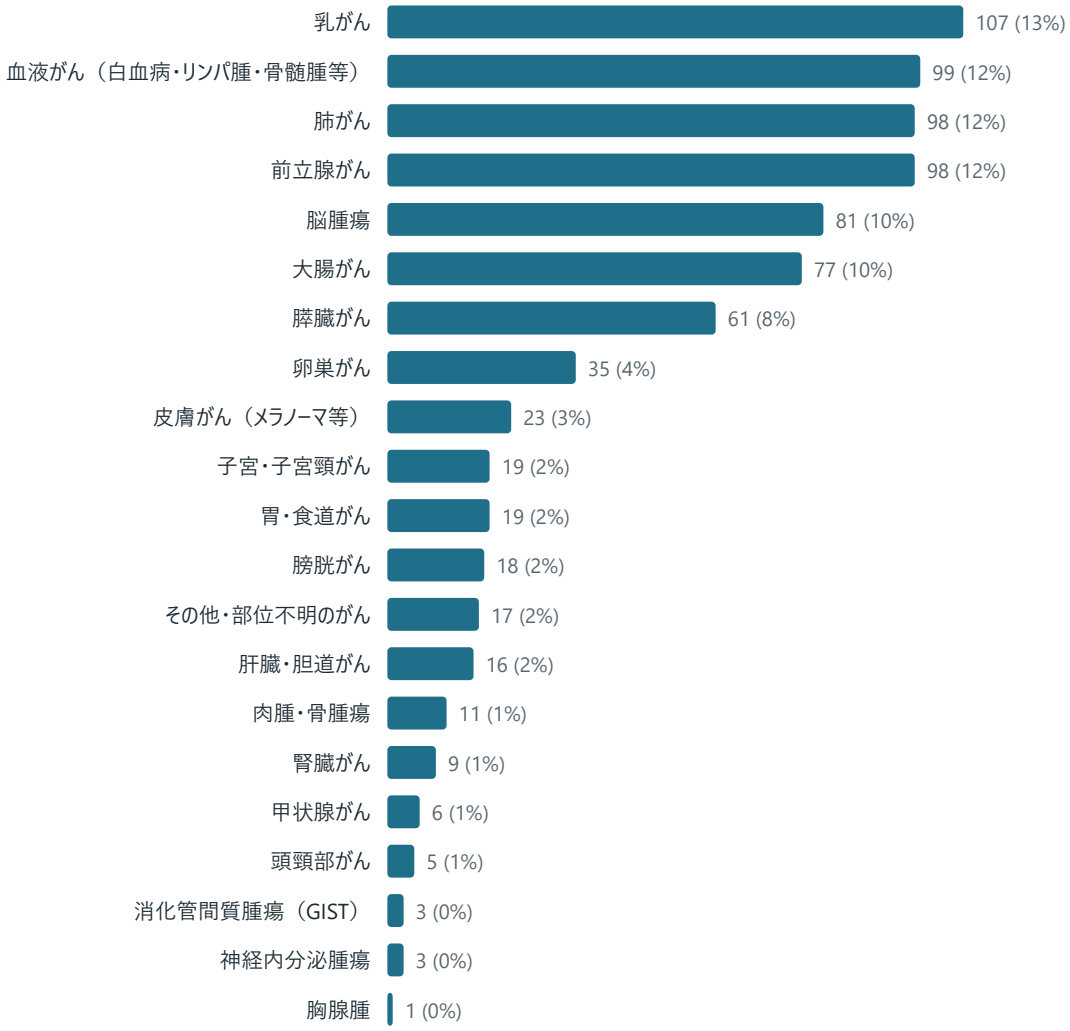



公開年別の体験談投稿数

以下では、**がんに関する体験談806件**を分析します。

# 4. 患者の内訳

## 4.1 がんの種類



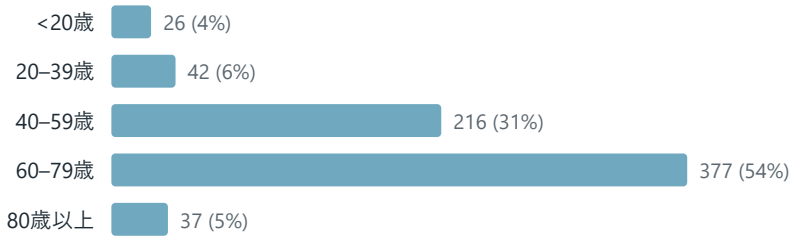

がんの種類別の体験談数（n=806）

## 4.2 ステージ

**806件中438件**（**54%**）のタイトルに**ステージ4**（転移がん）と記載されています。ステージ3は39件、ステージ2は17件、ステージ1は4件で、残る308件はステージの記載がありません。

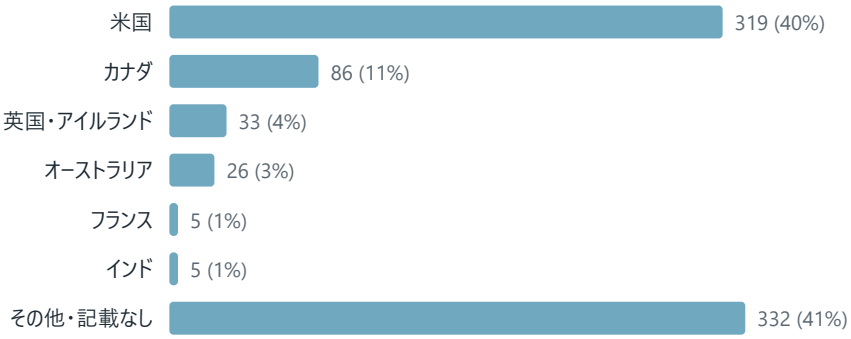
## 4.3 年齢・性別

年齢が記載されているのは698件で、中央値は**63歳**（1〜94歳）です。性別は男性343件、女性334件、記載なし129件です。




体験談の時点での年齢（n=698）

## 4.4 国・地域

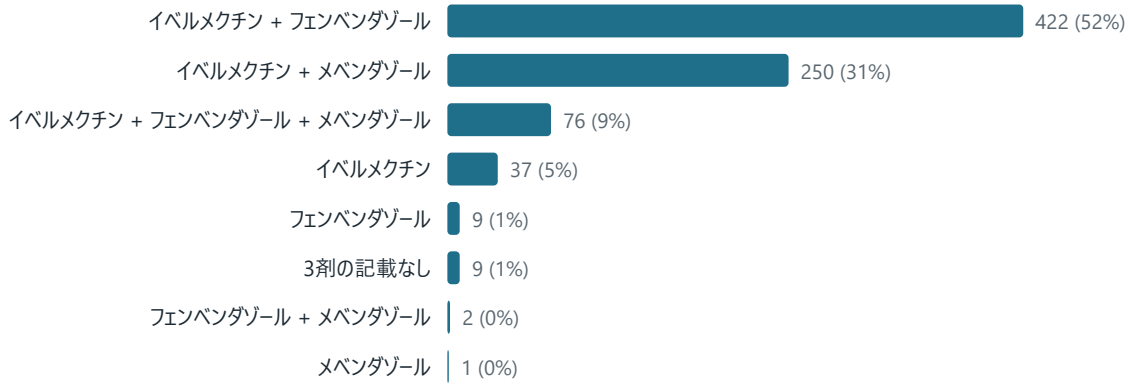



タイトルに記載された患者の所在地。米国の州は米国、カナダの州はカナダとして集計

# 5. 薬剤と服用期間

## 5.1 薬剤の組み合わせ

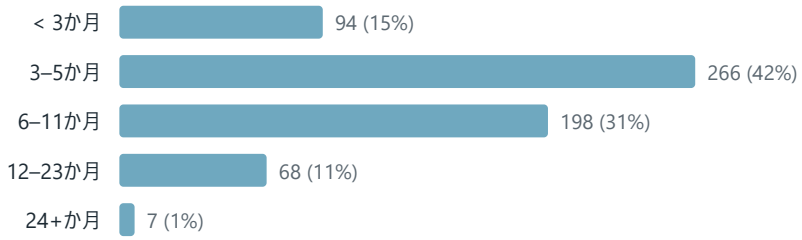
イベルメクチンは785件（97%）、フェンベンダゾールは509件（63%）、メベンダゾールは329件（41%）のタイトルに記載されています。多くの患者は2剤または3剤を併用しています。




タイトルに記載された薬剤の組み合わせ。本文ではサプリメント（DMSO、CBDオイル、クルクミン、ビタミンDなど）や標準治療の併用に触れていることが多いが、ここでは集計していない

## 5.2 報告時点での服用期間

633件のタイトルに、報告時点までの服用期間が記載されています。中央値は**5か月**です。




体験談の時点での服用期間（n=633）。生存期間ではなく経過観察期間です

# 6. 報告された結果

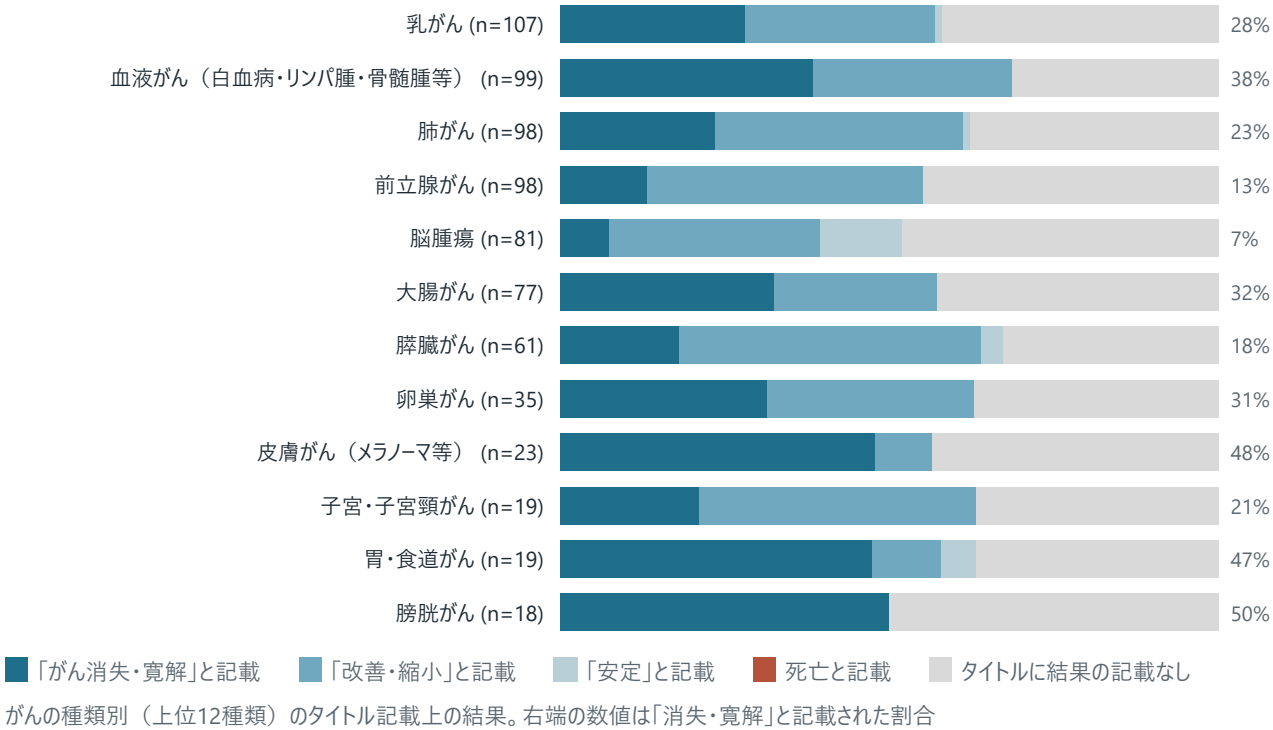
## 6.1 がんの体験談全体




投稿タイトルに記載された結果（n=806）

212件（26%）のタイトルで、患者は「がんが消失した」「寛解した」と記載されています。さらに255件（32%）が縮小やその他の改善を報告しています。324件（40%）はタイトルに結果の記載がありません。ステージ4の患者では、438件中111件（25%）が消失・寛解と記載されています。

## 6.2 がんの種類別の結果




がんの種類別（上位12種類）のタイトル記載上の結果。右端の数値は「消失・寛解」と記載された割合

## 6.3 死亡例

死亡を記載したタイトルは0件で、このデータセットには失敗例がほとんど含まれない構造になっています。マキス医師は別の場で、経過を追った約146人のがん患者のうち、約30人ががん消失、約25〜30人が死亡、約100人が治療中または経過観察中と述べています（第三者による同医師の活動のまとめで報告されたもので、元の発言は確認できませんでした）。どちらの数字も検証できませんが、体験談が全体の記録ではなく、良好な結果を選んだものであることを示しています。

# 7. 数字の読み方

これらの数字は、*公開された*内容を表しており、これらの薬を服用したがん患者に実際に何が起こるかを表すものではありません。データには次のような性質があり、薬が効くかどうかには答えられません。

1. **選択バイアス。**体験談を送るかどうかは患者が決め、何を公開するかはマキス医師が決めています。結果が悪かった人や亡くなった人が体験談を送ることはまれです。同医師は9,000人以上を支援したと述べており、がんの体験談806件はその約9%にあたります。
2. **比較対照群がない。**薬を服用しなかった同条件の患者群がないため、服用しなくても同じ経過をたどった人がどれだけいたかは分かりません。
3. **他の治療との併用。**多くの患者は手術、化学療法、放射線治療、ホルモン療法、免疫療法も受けていました。併用中の画像や腫瘍マーカーの改善を、1つの要素だけに帰することはできません。
4. **自己申告で検証なし。**画像検査や検査値は患者や家族が報告し、マキス医師が要約したものです。診断、ステージ、効果を標準的な基準（RECISTなど）で第三者が確認していません。
5. **観察期間が短い。**報告は服用開始から中央値約5か月の時点です。数か月時点の「がん消失」は長期的な治癒と同じではなく、その後の経過は体系的に公開されていません。
6. **タイトルに基づく分類。**本分析は投稿タイトルを読んだものであり、一部を誤分類している可能性があり、本文のみに書かれた情報は反映していません。

これらの限界は、体験談が虚偽であることを意味しません。体験談は**仮説を生み出すもの**であり、きちんとした臨床試験で検証する価値があるものを示唆することはできても、イベルメクチン、フェンベンダゾール、メベンダゾールががんを治療することを示すことはできません。

## 8. 結論

マキス医師は2024～2026年に859件の体験談を公開し、うち806件ががんに関するものです。その多くは進行がん（ステージ4）で、イベルメクチンとフェンベンダゾールまたはメベンダゾールの併用です。タイトルの記載上、26%が寛解、さらに32%が改善を報告しています。

これらの薬について同医師が査読誌で報告した唯一の転帰データである3名のフェンベンダゾール症例集積は、2026年1月に撤回されました。マキス医師によるイベルメクチン、フェンベンダゾール、メベンダゾールのがんに対する比較対照臨床試験は発表されていません。体験談は規模が大きく詳細な逸話の集まりであり、決定的な検証であるランダム化比較試験はまだ行われていません。

# 付録A　がん体験談の一覧

がんに関する体験談806件を、がんの種類別に掲載しています。タイトルは公開時の英語原文のままです。結果欄は本書によるタイトルの分類で、各タイトルは元の投稿にリンクしています。

## 乳がん (107)

| # | 年 | 結果 | タイトル（原文） |
|---|---|---|---|
| 1 | 2024 | 寛解 | IVERMECTIN Testimonial in Breast Cancer - after 4 months of high dose Ivermectin, patient is cancer free. Now what? |
| 2 | 2024 | 寛解 | IVERMECTIN and FENBENDAZOLE Testimonial - 70s year old Breast Cancer patient now "Cancer Free" after ignoring Radiation Oncologist advice to STOP Ivermectin during Radiation Therapy! |
| 3 | 2024 | — | IVERMECTIN and MEBENDAZOLE Testimonial - 69 year old USA Stage 4 Breast Cancer patient with metastases to liver and bones on Enhertu |
| 4 | 2024 | — | IVERMECTIN and MEBENDAZOLE Testimonial - my 36 year old European patient clears aggressive 3.5cm breast lesion in 3 months! |
| 5 | 2025 | — | IVERMECTIN Testimonial - 80 year old woman post breast cancer lumpectomy was on maintenance Ivermectin - unexpectedly, she defeated Rheumatoid Arthritis and Crohn's Disease complications |
| 6 | 2025 | — | IVERMECTIN and FENBENDAZOLE Testimonial - 42 year old Canadian woman with Stage 4 Breast Cancer metastatic to bones reports after 6 months |
| 7 | 2025 | — | IVERMECTIN and FENBENDAZOLE Testimonial - 46 year old patient Stage 4 Breast Cancer metastatic to bone not responding to mainstream or Integrative therapy, sees massive drop in cancer blood markers |
| 8 | 2025 | 寛解 | IVERMECTIN and FENBENDAZOLE Testimonial - 49 year old Australian woman with Stage 4 Breast Cancer is cancer free after 6 weeks! |
| 9 | 2025 | — | IVERMECTIN and FENBENDAZOLE Testimonial - 49 year old Australian woman with Stage 4 Breast Cancer to liver and bones who failed Kisqali, has full metabolic response on PET after only 6 weeks! |
| 10 | 2025 | — | IVERMECTIN and FENBENDAZOLE Testimonial - 53 year old UK woman with Stage 4 Breast Cancer tumor of 12cm, has incredible response after 2 months! |
| 11 | 2025 | 寛解 | IVERMECTIN and FENBENDAZOLE Testimonial - 53 year old UTAH woman with Stage 4 Breast Cancer gets to remission in 11 months!! |
| 12 | 2025 | — | IVERMECTIN and FENBENDAZOLE Testimonial - 54 year old Illinois woman with Stage 4 Breast Cancer to bones has excellent response! |
| 13 | 2025 | 寛解 | IVERMECTIN and FENBENDAZOLE Testimonial - 57 year old California woman with Stage 4 Breast Cancer goes from progressing metastases to "CANCER FREE" in 3 months! |
| 14 | 2025 | — | IVERMECTIN and FENBENDAZOLE Testimonial - 65 year old MN, USA patient with Stage 3 Breast Cancer, 5cm tumor and lymph nodes reports after 7 months |
| 15 | 2025 | 改善 | IVERMECTIN and FENBENDAZOLE Testimonial - 66 year old Stage 2 Breast Cancer patient (nurse) shrinks her tumor by more than half in 2 months before mastectomy (no chemo)! |
| 16 | 2025 | — | IVERMECTIN and FENBENDAZOLE Testimonial - 67 Year old Wisconsin woman with Stage 4 Breast Cancer metastatic to lymph nodes and bones (recurrence after J&J COVID-19 Vaccine) reports after 5 months |
| 17 | 2025 | — | IVERMECTIN and FENBENDAZOLE Testimonial - Virginia woman with 8cm Breast Cancer, poorly differentiated, has no chemo side effects! |
| 18 | 2025 | 寛解 | IVERMECTIN and FENBENDAZOLE and METHYLENE BLUE Testimonial - Stage 4 Breast Cancer patient with bone metastases has a dramatic response, breast tumor shrinks, lymph node and lung metastases disappear! |
| 19 | 2025 | 改善 | IVERMECTIN and MEBEDAZOLE Testimonial - 61 year old Florida woman with Stage 4 Breast Cancer metastatic to lungs, liver, and bones, has dramatic response in 2 months - 83% tumor shrinkage! |
| 20 | 2025 | 改善 | IVERMECTIN and MEBENDAZOLE Testimonial - 34 year old Arizona woman with Stage 3 Breast Cancer has 80% tumor shrinkage of primary and 100% resolution of axillary nodes after 3.5 months! |
| 21 | 2025 | 改善 | IVERMECTIN and MEBENDAZOLE Testimonial - 35 year old American woman with Stage 4 Breast cancer metastatic to lymph nodes and bones sees dramatic improvement! |
| 22 | 2025 | 改善 | IVERMECTIN and MEBENDAZOLE Testimonial - 37 year old woman in JORDAN with Stage 4 Breast Cancer and nodal and bone metastases reports after 3 months - shrinking tumors |
| 23 | 2025 | — | IVERMECTIN and MEBENDAZOLE Testimonial - 42 year old Cambridge, UK woman with Stage 1 Breast Cancer Triple Negative - after 4 months, she has no cancer on pathology after surgery! |

| # | 年 | 結果 | タイトル（原文） |
|---|---|---|---|
| 24 | 2025 | 改善 | IVERMECTIN and MEBENDAZOLE Testimonial - 45 year old California woman with Stage 4 Breast Cancer reports after 2 months - also uses Castor Oil and DMSO to shrink tumors!! |
| 25 | 2025 | 改善 | IVERMECTIN and MEBENDAZOLE Testimonial - 46 year old GA woman with Stage 4 Triple Negative Breast Cancer recurrence to liver & ascites, has dramatic improvement after only 2.5 months! |
| 26 | 2025 | — | IVERMECTIN and MEBENDAZOLE Testimonial - 46 year old Stage 4 Breast Cancer patient clears bone metastases in 3 months!! Confirmed on PET/CT! |
| 27 | 2025 | 改善 | IVERMECTIN and MEBENDAZOLE Testimonial - 46 year old Texas woman with Early Breast Cancer - Tumor shrinks 5.2cm to 1.8cm in 4 months! No CHEMO |
| 28 | 2025 | — | IVERMECTIN and MEBENDAZOLE Testimonial - 46 year old Texas woman with Stage 2 Breast Cancer ER/PR Positive reports after 7 months |
| 29 | 2025 | 寛解 | IVERMECTIN and MEBENDAZOLE Testimonial - 47 year old UK woman with Stage 4 Invasive Lobular Breast Cancer metastatic to lymph nodes, bones (and pituitary gland) becomes cancer free after 4 months! |
| 30 | 2025 | 改善 | IVERMECTIN and MEBENDAZOLE Testimonial - 47 year old woman with Breast Cancer sees 95% tumor volume reduction after 4 months! |
| 31 | 2025 | 寛解 | IVERMECTIN and MEBENDAZOLE Testimonial - 48 year old California woman with Stage 3 Metaplastic Triple Negative Breast Cancer reports after 2 months - remission achieved |
| 32 | 2025 | 改善 | IVERMECTIN and MEBENDAZOLE Testimonial - 48 year old Pennsylvania woman with Stage 4 Breast Cancer has miraculous result after 3 months - tumor shrinks 99.2% |
| 33 | 2025 | — | IVERMECTIN and MEBENDAZOLE Testimonial - 50 year old Nebraska woman with Stage 4 Breast Cancer TNBC to bones reports after 6 months |
| 34 | 2025 | 改善 | IVERMECTIN and MEBENDAZOLE Testimonial - 51 year old American Woman shrinks her Breast cancer 99% prior to surgery!! Breast surgeon hasn't seen this in 30 years of practice! |
| 35 | 2025 | — | IVERMECTIN and MEBENDAZOLE Testimonial - 52 year old New Zealand Woman with Stage 4 Breast Cancer metastatic to liver, lung and bones fails conventional therapy but gets a 2nd chance! |
| 36 | 2025 | — | IVERMECTIN and MEBENDAZOLE Testimonial - 53 year old Canadian woman with Stage 2 Breast Cancer TNBC with 7.8cm tumor, has no cancer on surgical pathology 7 months later (photos) !!! |
| 37 | 2025 | 改善 | IVERMECTIN and MEBENDAZOLE Testimonial - 61 year old NY woman with Stage 2 Triple Negative Breast Cancer sees tumor shrinkage from 4.0 to 1.2cm in only 3 months! |
| 38 | 2025 | 改善 | IVERMECTIN and MEBENDAZOLE Testimonial - 63 year Canadian woman with Stage 3 Breast Cancer after 4 months: 91% reduction of breast mass, 100% elimination of large axillary lymph nodes up to 3.6cm |
| 39 | 2025 | 改善 | IVERMECTIN and MEBENDAZOLE Testimonial - 66 year old North Carolina woman with Stage 4 Breast Cancer metastatic to bones reports after 1 month (tumor shrinkage by over 50%) |
| 40 | 2025 | 改善 | IVERMECTIN and MEBENDAZOLE Testimonial - 67 year old Ontario patient with Stage 4 Breast Cancer metastatic to lungs and bones has a stunning turnaround after only 2 months! Up to 99.7% tumor shrinkage |
| 41 | 2025 | 改善 | IVERMECTIN and MEBENDAZOLE Testimonial - 67 yo Canadian woman with Stage 4 Breast cancer metastatic to bones and lungs sees dramatic improvement in quality of life |
| 42 | 2025 | — | IVERMECTIN and MEBENDAZOLE Testimonial - 69 year old woman with Stage 4 Breast Cancer metastatic to liver & progressing - Amazing response on CEA and CA27-29 after 2 months! |
| 43 | 2025 | — | IVERMECTIN and MEBENDAZOLE Testimonial - 75 year old Oklahoma woman with Stage 1 Breast Cancer (TNBC Metaplastic) reports after 4 months - no cancer! |
| 44 | 2025 | 寛解 | IVERMECTIN and MEBENDAZOLE Testimonial - 75 year old patient with Breast cancer 10 years ago, has 5 new breast masses. They almost completely disappear after 4 months on protocol! |
| 45 | 2025 | — | IVERMECTIN and MEBENDAZOLE Testimonial - From the Brink - 35 year old Stage 4 Breast Turbo Cancer patient with "little time left to live" to "no active disease" - the miracle PET/CT scan at 6 months! |
| 46 | 2025 | — | IVERMECTIN and MEBENDZOLE Testimonial - 67 year old California woman with Stage 4 Breast Cancer to bones and liver reports after 9 months |
| 47 | 2025 | — | IVERMECTIN, FENBENDAZOLE Testimonial - 62 year old Florida woman with multiple Breast Cancer masses shares a Thanksgiving message of gratitude |
| 48 | 2025 | — | IVERMECTIN, FENBENDAZOLE and MEBENDAZOLE Testimonial - 63 year old California woman with Stage 1 Breast Cancer 1cm tumor has surgery after 4 months - No Cancer found!! |
| 49 | 2025 | — | IVERMECTIN, FENBENDAZOLE and MEBENDAZOLE Testimonial - 66 year old California Woman with Stage 4 Breast Cancer metastatic everywhere reports after 6 months |
| 50 | 2025 | 寛解 | IVERMECTIN, FENBENDAZOLE and MEBENDAZOLE Testimonial - 80 year old retired nurse with Stage 4 Triple Negative Breast Cancer with lung metastases and axillary nodes gets to "Cancer Free" after 1 year. |

| # | 年 | 結果 | タイトル（原文） |
|---|---|---|---|
| 51 | 2025 | — | IVERMECTIN, FENBENDAZOLE and MEBENDAZOLE Testimonial: 52 year old Louisiana woman with Stage 4 Breast Cancer (after 2 Pfizer jabs) reports almost complete resolution of metastases after 2.5 months! |
| 52 | 2025 | 改善 | IVERMECTIN, FENBENDAZOLE, MEBENDAZOLE and DMSO Testimonial - 49 year old woman in Puerto Rico with Stage 3 Breast Cancer has >50% tumor shrinkage in 4 weeks! Oncologist left speechless... |
| 53 | 2025 | — | IVERMECTIN, MEBENDAZOLE Testimonial - 75 year old Tennessee woman with Stage 4 Breast Cancer extensive metastases to nodes and bones reports after 3 months |
| 54 | 2025 | 寛解 | TOPICAL IVERMECTIN Testimonial - 77 year old Ontario Nurse with a new breast mass, which disappears by the time she is to get a biopsy |
| 55 | 2026 | — | IVERMECTIN and ALBENDAZOLE Testimonial - 53 year old SERBIAN Woman with Stage 4 Breast Cancer TNBC, reports after 8 months with something unprecedented - her tumor pathology has changed! |
| 56 | 2026 | 改善 | IVERMECTIN and FENBENDAZOLE Testimonial (Topical Castor Oil and Fenbendazole Cream) - 52 year old woman in ROMANIA with Stage 4 Breast Cancer reports after 3 months...Cancer markers improving! |
| 57 | 2026 | 寛解 | IVERMECTIN and FENBENDAZOLE Testimonial - 40 year old Australian Police Officer with Stage 3 Breast Cancer TNBC reports after 10 months - Cancer Free!! |
| 58 | 2026 | 改善 | IVERMECTIN and FENBENDAZOLE Testimonial - 58 year old woman in NETHERLANDS with Stage 4 Breast Cancer reports after 7 months: 95% tumor shrinkage! |
| 59 | 2026 | 寛解 | IVERMECTIN and FENBENDAZOLE Testimonial - 59 year old woman from BRAZIL with Stage 4 Breast Cancer who failed Kisqali after 12 months, reports after 2 months: Remission!! |
| 60 | 2026 | 寛解 | IVERMECTIN and FENBENDAZOLE Testimonial - 59 year old woman in BRAZIL with Stage 4 Breast Cancer reports after 3 months: from 6cm tumor to Cancer Free! |
| 61 | 2026 | 改善 | IVERMECTIN and FENBENDAZOLE Testimonial - 62 year old woman in MOLDOVA with Breast Cancer reports after 5 months: tumor shrinks 40% and can now have surgery! |
| 62 | 2026 | — | IVERMECTIN and FENBENDAZOLE Testimonial - 72 year old Ohio woman with Stage 4 Breast Cancer reports after 6 months |
| 63 | 2026 | 寛解 | IVERMECTIN and FENBENDAZOLE Testimonial - 76 year old California woman with Stage 3 Breast Cancer reports after 3 months - Cancer Free! |
| 64 | 2026 | — | IVERMECTIN and FENBENDAZOLE Testimonial, 42 year old Canadian woman with Stage 4 Breast Cancer metastatic to bones reports after 8 months. |
| 65 | 2026 | 改善 | IVERMECTIN and MEBENDAZOLE Testimonial - 34 year old CALIFORNIA woman with Stage 3 Breast Cancer reports after 6 weeks: 4cm tumor shrinks to nothing!! |
| 66 | 2026 | 改善 | IVERMECTIN and MEBENDAZOLE Testimonial - 40 year old FLORIDA woman with multifocal Breast Cancer (hormone positive) reports after 2 months: 72% tumor shrinkage!! |
| 67 | 2026 | 改善 | IVERMECTIN and MEBENDAZOLE Testimonial - 40 year old woman in ISRAEL with Stage 4 Breast Cancer reports after 3 months - 7cm tumor shrunk until Oncologist couldn't feel it! |
| 68 | 2026 | 改善 | IVERMECTIN and MEBENDAZOLE Testimonial - 43 year old Canadian woman with Stage 3 Breast Cancer multifocal reports 3 months after refusing chemotherapy: tumors shrink significantly |
| 69 | 2026 | 寛解 | IVERMECTIN and MEBENDAZOLE Testimonial - 44 year old UZBEKISTAN woman with Stage 4 Breast Cancer metastatic to lungs, liver and bones reports after 4 months: IN REMISSION! |
| 70 | 2026 | 寛解 | IVERMECTIN and MEBENDAZOLE Testimonial - 45 year old UZBEKISTAN woman with Stage 4 Breast Cancer metastatic to bones, lungs, reports after 6 months: Cancer Free! |
| 71 | 2026 | — | IVERMECTIN and MEBENDAZOLE Testimonial - 48 year old Pennsylvania woman with a 4.5cm Breast Cancer metastatic to axilla and lungs reports after 6 months - mastectomy shows NO TUMOR!! |
| 72 | 2026 | 寛解 | IVERMECTIN and MEBENDAZOLE Testimonial - 48 year old TEXAS woman with Early Stage Breast Cancer reports after 12 months - No Evidence of disease but Oncologist is not happy with the result! |
| 73 | 2026 | 改善 | IVERMECTIN and MEBENDAZOLE Testimonial - 51 year old South Carolina woman with Stage 4 Breast Cancer reports after 3 months: tumors shrinking! |
| 74 | 2026 | 寛解 | IVERMECTIN and MEBENDAZOLE Testimonial - 51 year old South Carolina woman with Stage 4 Breast Cancer reports after 4 months. From 2.5cm metastasis to Cancer Free! |
| 75 | 2026 | 改善 | IVERMECTIN and MEBENDAZOLE Testimonial - 52 year old Canadian doctors wife with Stage 4 Breast cancer and Leptomeningeal spread reports after 10 month: Improving!! |
| 76 | 2026 | — | IVERMECTIN and MEBENDAZOLE Testimonial - 53 year old Ohio woman with Stage 4 Breast Cancer recurrence to bones reports after 4 months |
| 77 | 2026 | 寛解 | IVERMECTIN and MEBENDAZOLE Testimonial - 53 year old woman in GEORGIA with Early Stage TNBC Breast Cancer, poorly differentiated, reports after 8 months: Cancer Free headed into Surgery! |

| # | 年 | 結果 | タイトル（原文） |
|---|---|---|---|
| 78 | 2026 | 改善 | IVERMECTIN and MEBENDAZOLE Testimonial - 57 year old man in England with Stage 4 Breast Cancer reports after 2 months - lung metastases shrinking! |
| 79 | 2026 | 安定 | IVERMECTIN and MEBENDAZOLE Testimonial - 60 year old Australian woman with Stage 4 Breast Cancer reports after 6 months: Stable! |
| 80 | 2026 | 寛解 | IVERMECTIN and MEBENDAZOLE Testimonial - 61 year old Illinois woman with Stage 4 Breast Cancer reports after 6 months - Cancer Free! |
| 81 | 2026 | 改善 | IVERMECTIN and MEBENDAZOLE Testimonial - 61 year old Ontario, Canada woman with Stage 4 Breast Cancer reports after 3 months: tumors shrinking! |
| 82 | 2026 | — | IVERMECTIN and MEBENDAZOLE Testimonial - 61 year old Pennsylvania woman with Breast Cancer and Paget's disease reports after 3 months |
| 83 | 2026 | 寛解 | IVERMECTIN and MEBENDAZOLE Testimonial - 63 year old Louisiana woman with Stage 4 Breast Cancer and peritoneal metastases reports after 9 months - Cancer Free! |
| 84 | 2026 | — | IVERMECTIN and MEBENDAZOLE Testimonial - 63 year old woman in the VIRGIN ISLANDS with Stage 4 Breast Cancer reports after 3 months: Most bone metastases healed! |
| 85 | 2026 | 寛解 | IVERMECTIN and MEBENDAZOLE Testimonial - 64 year old Florida woman with New Breast Cancer reports after 3 months - Cancer Free |
| 86 | 2026 | — | IVERMECTIN and MEBENDAZOLE Testimonial - 65 year old Texas woman with Stage 4 Breast Cancer fails $100k+ Kisqali Treatment at MD Anderson Cancer Center - but we turn things around in 4 months!! |
| 87 | 2026 | — | IVERMECTIN and MEBENDAZOLE Testimonial - 67 year old California woman with Stage 4 Breast Cancer metastatic to bones reports after 11 months! |
| 88 | 2026 | — | IVERMECTIN and MEBENDAZOLE Testimonial - 68 year old Canadian woman with breast cancer reports after 9 months: breast tumors shrank by 92% and 96% |
| 89 | 2026 | 寛解 | IVERMECTIN and MEBENDAZOLE Testimonial - 71 year old Kansas woman with Breast Cancer recurrence in axilla was on Ivermectin for 2.5 years and added Mebendazole 8 months ago -> 90% of cancer gone |
| 90 | 2026 | 寛解 | IVERMECTIN and MEBENDAZOLE Testimonial - 75 year old Tennessee woman with Stage 4 Breast Cancer metastatic to bone reports after 6 months: Cancer Free! |
| 91 | 2026 | 寛解 | IVERMECTIN and MEBENDAZOLE Testimonial - 76 year old CALIFORNIA woman with Stage 3 Breast Cancer reports after 3 months - Cancer Free!! |
| 92 | 2026 | — | IVERMECTIN and MEBENDAZOLE Testimonial - 78 year old Canadian woman with Stage 4 Breast Cancer metastatic to nodes reports after 10 months |
| 93 | 2026 | — | IVERMECTIN and MEBENDAZOLE Testimonial - 81 year old North Carolina woman with Stage 4 Triple Negative Breast cancer reports after 18 months!!! |
| 94 | 2026 | — | IVERMECTIN, FENBENDAZOLE and MCP Testimonial - 73 year old Canadian Prairie woman with Stage 4 Breast Cancer reports after 2.5 years!! |
| 95 | 2026 | — | IVERMECTIN, FENBENDAZOLE and MEBENDAZOLE Testimonial - 63 year old Colombian woman with Breast Cancer reports after 10 months: Tumor downgrade!! |
| 96 | 2026 | — | IVERMECTIN, FENBENDAZOLE and NICLOSAMIDE Testimonial - Woman in Russia with aggressive TNBC Breast Cancer: never give up! |
| 97 | 2026 | — | IVERMECTIN, FENBENDAZOLE, HBOT, High dose Vitamin C Testimonial - 52 year old North Carolina Woman with Neuroendocrine Breast Cancer reports after 12 months |
| 98 | 2026 | 寛解 | IVERMECTIN, MEBENDAZOLE Testimonial - 51 year old South Carolina woman with Stage 4 Breast Cancer reports after 3 months: Nodal metastasis shrinks 2.5cm to 0.8cm, Cancer free with 0 ctDNA! |
| 99 | 2026 | 改善 | IVERMECTIN, MEBENDAZOLE and Chlorine Dioxide Testimonial - 62 year old Texas Woman with Stage 3 Breast Cancer Reports after 5 months: tumors shrinking, no conventional treatment! |
| 100 | 2026 | 寛解 | IVERMECTIN, MEBENDAZOLE and FENBENDAZOLE Testimonial - 49 year old Utah woman with Stage 3 Breast Cancer (BRCA2 mutation) reports after 5 months: cancer free! |
| 101 | 2026 | — | IVERMECTIN, MEBENDAZOLE and FENBENDAZOLE Testimonial - 53 year old GEORGIA woman with Breast Cancer Triple Negative 2.5cm tumor reports after 4 months - Oncologist and Breast Surgeon are SHOCKED! |
| 102 | 2026 | — | IVERMECTIN, MEBENDAZOLE and FENBENDAZOLE Testimonial - 73 year old woman in Israel with Stage 4 Breast Cancer TNBC has almost complete resolution after 7 months! |
| 103 | 2026 | 改善 | IVERMECTIN, MEBENDAZOLE and Modified Citrus Pectin Testimonial - 77 year old ARKANSAS woman with Stage 4 Breast Ca reports after 12 months: dramatic improvement! Shocked Oncologist & Radiologist! |
| 104 | 2026 | 寛解 | IVERMECTIN, MEBENDAZOLE, CBD, MCP Testimonial - 45 year old California woman with Stage 4 Breast Cancer reports after 18 months: NED |

| # | 年 | 結果 | タイトル（原文） |
|---|---|---|---|
| 105 | 2026 | 改善 | IVERMECTIN, MEBENDAZOLE, MCP, CBD Testimonial - 65 year old VIRGINIA woman with Stage 4 Breast Cancer metastatic to lymph nodes and lungs reports after 10 months: tumor shrunk 4.6cm to 1.7cm!! |
| 106 | 2026 | — | IVERMECTIN, MEBENDAZOLE, MCP, CBD Testimonial - 70 year old woman in BC, Canada with Stage 4 Breast Cancer reports after 16 months |
| 107 | 2026 | 寛解 | OZONE, MELATONIN, CBD OIL Testimonial - 42 year old Italian woman with Stage 4 Triple Negative Breast Cancer achieves COMPLETE REMISSION! |

## 血液がん（白血病・リンパ腫・骨髄腫等） (99)

| # | 年 | 結果 | タイトル（原文） |
|---|---|---|---|
| 1 | 2024 | 改善 | IVERMECTIN AND FENBENDAZOLE Testimonial - 70s yo Stage 4 Lung Cancer patient to liver: all lesions shrinking after 7 weeks |
| 2 | 2024 | — | IVERMECTIN TESTIMONIAL - Stage 4 Cervical Cancer patient sees first dramatic drop in blood cancer markers after a few weeks of adjusting Ivermectin & Fenbendazole doses! |
| 3 | 2024 | — | IVERMECTIN and FENBENDAZOLE Testimonial - 70s year old patient with Diffuse Large B-Cell Lymphoma - dramatic impact in first two weeks |
| 4 | 2024 | 寛解 | IVERMECTIN and MEBENDAZOLE Testimonial - Stage 3/4 Diffuse Large B-Cell Lymphoma - all lymph nodes shrink and one disappears after 1.5 months of Ivermectin Protocol! |
| 5 | 2024 | — | IVERMECTIN and MEBENDAZOLE Testimonial - Young European woman with Large B-Cell Lymphoma cleared of cancer in 2 months! |
| 6 | 2025 | — | FENBENDAZOLE Testimonial - Wife of UK Architect shares an incredible B-cell Non-Hodgkin Lymphoma success story! |
| 7 | 2025 | 寛解 | IVERMECTIN Paste Testimonial - Gastric problems after acquiring chickens, chronic sinusitis of 20+ years, prostate problems - all disappeared... |
| 8 | 2025 | — | IVERMECTIN Testimonial - 94 year old man with Large T-Cell Lymphoma and a mass on his foot refused radiation (before and after photos included!) |
| 9 | 2025 | 寛解 | IVERMECTIN Testimonial - 94 year old man with T-Cell Lymphoma mass on his foot that was breaking through the skin and bleeding - daughter convinces dad to take Ivermectin, mass almost disappears |
| 10 | 2025 | 寛解 | IVERMECTIN and FENBENDAZOLE Testimonial - 26 year old man with a 9.4cm Large B-Cell Grey Zone Lymphoma mass, CANCER FREE after 5 months! |
| 11 | 2025 | 寛解 | IVERMECTIN and FENBENDAZOLE Testimonial - 46 yo Canadian man with Stage II Hodgkin Lymphoma (9x7x11cm mediastinal mass) goes into remission after 3 months with Ivermectin, Fenbendazole and Radiation! |
| 12 | 2025 | 寛解 | IVERMECTIN and FENBENDAZOLE Testimonial - 49 year old Georgia man with Stage 4 Diffuse Large B-Cell Lymphoma in mesentery has almost complete response after 3 months and NO CHEMO! |
| 13 | 2025 | — | IVERMECTIN and FENBENDAZOLE Testimonial - 52 year old Ontario woman with Stage 3 NHL Follicular Lymphoma with 5cm neck node reports after 2 months |
| 14 | 2025 | — | IVERMECTIN and FENBENDAZOLE Testimonial - 56 year old Illinois man with Chronic Myeloid Leukemia (CML Leukemia) - after 3 months doctor says "someone told me you had leukemia but I can't find it" |
| 15 | 2025 | 改善 | IVERMECTIN and FENBENDAZOLE Testimonial - 56 year old North Carolina man with Stage 0 Chronic Lymphocytic Leukemia (CLL) normalizes blood counts after 4 months |
| 16 | 2025 | 改善 | IVERMECTIN and FENBENDAZOLE Testimonial - 60 year old Oregon woman with Mantle Cell Lymphoma has up to 96% tumor shrinkage |
| 17 | 2025 | 寛解 | IVERMECTIN and FENBENDAZOLE Testimonial - 62 year old Ontario man with Multiple Myeloma reports after 3 months - remission |
| 18 | 2025 | — | IVERMECTIN and FENBENDAZOLE Testimonial - 65 year old Canadian Man with T-cell Anaplastic Lymphoma of the tonsils reports after 3 months |
| 19 | 2025 | 寛解 | IVERMECTIN and FENBENDAZOLE Testimonial - 67 year old New Jersey man with Multiple Myeloma and extensive bone lesions achieves remission after 6 months! |
| 20 | 2025 | 改善 | IVERMECTIN and FENBENDAZOLE Testimonial - 68 year old man in India with Stage 4 Lung Cancer baffles doctors as all tumors shrink by up to 94% after 2 months!! |
| 21 | 2025 | 改善 | IVERMECTIN and FENBENDAZOLE Testimonial - 71 year old Alberta, Canada patient with MYELOFIBROSIS sees dramatic improvement in blood counts, no longer needs transfusions, in 2 months! |
| 22 | 2025 | — | IVERMECTIN and FENBENDAZOLE Testimonial - 73 year old with Leukoplakia on Vocal Cords |

| # | 年 | 結果 | タイトル（原文） |
|---|---|---|---|
| 23 | 2025 | 改善 | IVERMECTIN and FENBENDAZOLE Testimonial - 74 year old former Olympic athlete with Myelodysplastic Syndrome (MDS) post Moderna COVID-19 mRNA Vaccines - first improvement in blood counts in 2 years! |
| 24 | 2025 | — | IVERMECTIN and FENBENDAZOLE Testimonial - 83 year old FLORIDA Man with Stage 3 Follicular Lymphoma has a dramatic response (almost 100% resolution), Oncologist refuses to believe it! |
| 25 | 2025 | — | IVERMECTIN and FENBENDAZOLE Testimonial - CANINE Cancer - Lymphoma success story! |
| 26 | 2025 | 寛解 | IVERMECTIN and FENBENDAZOLE Testimonial - Farmer with Diffuse Large B-Cell Lymphoma "everywhere" gets to "Cancer Free" with secret "smoothies" so Hospital staff wouldn't find out! |
| 27 | 2025 | — | IVERMECTIN and FENBENDAZOLE Testimonial - Multiple Myeloma patient has full recovery after 5 months |
| 28 | 2025 | — | IVERMECTIN and FENBENDAZOLE Testimonial - Polycythemia Vera responds to the Joe Tippens Protocol! |
| 29 | 2025 | — | IVERMECTIN and FENBENDAZOLE Testimonial - Saving a 7 year old Australian Akita Inu Dog with Non-Hodgkin Lymphoma - one of my veterinary success stories! |
| 30 | 2025 | 寛解 | IVERMECTIN and FENBENDAZOLE Testimonial - Two blood Cancer Cases: Acute Myelogenous Leukemia (AML) patient becomes "cancer free" and Chronic Lymphocytic Leukemia (CLL) patient improves 1st time in 2yr |
| 31 | 2025 | — | IVERMECTIN and FENBENDAZOLE and DMSO Testimonial - 49 year old Canadian woman with Multiple Myeloma has incredible results after 3 months |
| 32 | 2025 | 改善 | IVERMECTIN and MEBENDAZOLE Testimonial - 38 year old Texas woman with Stage 4 Colorectal Mucinous Cancer metastatic to peritoneum - reports after 3 months - all tumors shrinking! |
| 33 | 2025 | 改善 | IVERMECTIN and MEBENDAZOLE Testimonial - 60 year old American woman with Multiple Myeloma sees improvement in blood work after 5 months! |
| 34 | 2025 | 改善 | IVERMECTIN and MEBENDAZOLE Testimonial - 60 year old Canadian patient with MDS (Myelodysplastic Syndrome) has full normalization of her bloodwork after 1 month! |
| 35 | 2025 | — | IVERMECTIN and MEBENDAZOLE Testimonial - 60 year old Chicago, Illinois woman with Multiple Myeloma reports after 1 year! |
| 36 | 2025 | — | IVERMECTIN and MEBENDAZOLE Testimonial - 68 year old Minnesota Man with MDS (Myelodysplastic Syndrome) sees correlation between Ivermectin and Mebendazole levels and blasts |
| 37 | 2025 | 寛解 | IVERMECTIN and MEBENDAZOLE Testimonial - 69 year old Texas woman with Stage 4 Breast cancer and bone metastases - after 2 months almost all bone mets are GONE! |
| 38 | 2025 | 寛解 | IVERMECTIN and MEBENDAZOLE Testimonial - 70 year old man in Casablanca, MOROCCO, with Stage 4 Lymphoma (Transformed from CLL) is now Cancer Free after 2.5 months! |
| 39 | 2025 | 寛解 | IVERMECTIN and MEBENDAZOLE Testimonial - 74 year old Arizona woman with Stage 4 Gastric Cancer reports after 4 months of no chemo - almost all metastatic disease is GONE! |
| 40 | 2025 | — | IVERMECTIN and MEBENDAZOLE Testimonial - 75 year old Florida man was diagnosed with Multiple Myeloma with bone lesions, reports after 3 months |
| 41 | 2025 | 寛解 | IVERMECTIN and MEBENDAZOLE Testimonial - 81 year old Pennsylvania woman with Acute Myeloid Leukemia (AML) achieves remission after 3 months! |
| 42 | 2025 | 改善 | IVERMECTIN, ALBENDAZOLE and MEBENDAZOLE Testimonial - 9 year old UK boy with T-cell lymphoblastic leukemia (T-ALL) shows massive improvement in 2 months! |
| 43 | 2025 | 寛解 | IVERMECTIN, FENBENDAZOLE and MEBENDAZOLE Testimonial - 46 year old man, sailing enthusiast living in Mexico, with 13cm Vertebral Lymphoma, almost cancer free after 5 months! |
| 44 | 2025 | 寛解 | IVERMECTIN, FENBENDAZOLE, CBD Oil Testimonial - 63 year old California man with Stage 4 Prostate Cancer to bones, reports after 3 months: PSA 44 to 0.17, almost all metastatic disease gone! |
| 45 | 2025 | 改善 | IVERMECTIN, FENBENDAZOLE, CBD Oil Testimonial - 66 year old Ontario man with Stage 4 Prostate Cancer, Gleason 9, reports after 2 months - all metastases are shrinking |
| 46 | 2025 | 寛解 | IVERMECTIN, FENBENDAZOLE, CBD Oil Testimonial - 70 year old Oklahoma man with Stage 4 Follicular Lymphoma metastatic to bones reports after 6 months - Remission!! |
| 47 | 2025 | 改善 | IVERMECTIN, FENBENDAZOLE, CBD Oil Testimonial - 82 year old TEXAS man with Stage 4 Prostate Cancer Reports after 5 months - almost all metastases are resolved!! |
| 48 | 2025 | 寛解 | IVERMECTIN, FENBENDAZOLE, CBD Oil, MODIFIED CITRUS PECTIN Testimonial - 62 year old man in the BAHAMAS with Stage 4 Prostate Cancer after 3 months: PSA 195 to 0.9 and all lymph node metastases gone! |
| 49 | 2025 | 改善 | IVERMECTIN, FENBENDAZOLE, MEBENDAZOLE and CBD OIL Testimonial - 68 year old Texas Woman with Stage 4 Colon Cancer reports after 4 months - all tumors shrinking |
| 50 | 2025 | 寛解 | IVERMECTIN, MEBENDAZOLE, CBD Oil Testimonial - 52 year old Massachusetts woman with severe Multiple Myeloma and 8cm Plasmacytoma reports after 12 months - she is in Remission! |

| # | 年 | 結果 | タイトル（原文） |
|---|---|---|---|
| 51 | 2025 | 改善 | IVERMECTIN, MEBENDAZOLE, CBD Oil Testimonial - 81 year old California man with Stage 4 Renal Cell Carcinoma metastatic to skin, lungs, adrenal, reports after 3 months - all tumors shrinking |
| 52 | 2025 | 改善 | IVERMECTIN, MEBENDAZOLE, CBD Oil and Modified Citrus Pectin Testimonial - 55 year old California man with Stage 4 Colon Cancer reports after 3 months - all tumors are shrinking |
| 53 | 2025 | — | PEDIATRIC IVERMECTIN TESTIMONIAL - 8 year old New York girl with Non-Hodgkin T-Cell Lymphoblastic Lymphoma has been taking Ivermectin and her bone marrow biopsies have been clean |
| 54 | 2025 | — | TESTIMONIAL with CLL LEUKEMIA - Case Report of Unexpectedly Long Survival of Patient With Chronic Lymphocytic Leukemia, with Integrative Methods |
| 55 | 2025 | — | TOCOTRIENOL (Vitamin E) TESTIMONIAL - Dr Joseph Keenan OF U of Minnesota talks about curing his Non-Hodgkin's Lymphoma (Follicular) |
| 56 | 2026 | 寛解 | IVERMECTIN ONLY Testimonial - 60s year old Canadian man with CLL Leukemia reports after 6 months: in Remission!! |
| 57 | 2026 | 寛解 | IVERMECTIN and FENBENDAZOLE Testimonial - 40 year old Canadian man with DLBCL Lymphoma 9cm and 4cm masses in the right supraspinatus muscle reports after 8 months - Cancer Free! |
| 58 | 2026 | 改善 | IVERMECTIN and FENBENDAZOLE Testimonial - 45 year old ROMANIAN woman with AML Acute Myeloid Leukemia reports after 6 months...blasts decrease 36% to16% to 8%.. |
| 59 | 2026 | 改善 | IVERMECTIN and FENBENDAZOLE Testimonial - 49 year old Illinois man diagnosed with new Stage 4 Prostate cancer reports after 2 months: dramatic improvement!! PSA 127 to 1.1, all tumors shrinking! |
| 60 | 2026 | 寛解 | IVERMECTIN and FENBENDAZOLE Testimonial - 49 year old man in Georgia with DLBCL Lymphoma reports after 20 months: Cancer Free! |
| 61 | 2026 | 改善 | IVERMECTIN and FENBENDAZOLE Testimonial - 50 year old Kansas man with Stage 4 Rectal Cancer reports after 3 months: all tumors shrinking! |
| 62 | 2026 | — | IVERMECTIN and FENBENDAZOLE Testimonial - 56 year old Illinois man with Chronic Myeloid Leukemia (CML) shares his success story! |
| 63 | 2026 | 寛解 | IVERMECTIN and FENBENDAZOLE Testimonial - 57 year old woman in AUSTRALIA with NHL Lymphoma multiple neck lymph nodes up to 4cm reports after 2 months - cancer free!! |
| 64 | 2026 | — | IVERMECTIN and FENBENDAZOLE Testimonial - 59 year old Victoria, AUSTRALIA man with Stage 3 Blastoid Mantle Cell Lymphoma was told to "say his goodbyes". He is doing great after 4 months!! |
| 65 | 2026 | 寛解 | IVERMECTIN and FENBENDAZOLE Testimonial - 65 year old Canadian man with T-Cell Anaplastic Lymphoma of the Tonsil reports after 6 months: In Remission! |
| 66 | 2026 | 改善 | IVERMECTIN and FENBENDAZOLE Testimonial - 67 year old Minnesota woman with DLBCL Lymphoma reports after 9 months - tumors shrunk and she avoided CAR-T Therapy! |
| 67 | 2026 | 改善 | IVERMECTIN and FENBENDAZOLE Testimonial - 67 year old man in ITALY with Stage 4 Gastric Cancer reports after 4 months: all tumors shrinking |
| 68 | 2026 | 寛解 | IVERMECTIN and FENBENDAZOLE Testimonial - 67F Minnesota woman with DLBCL Lymphoma reports after 18 months - DLBCL disappeared, shocking Mayo Oncologists who halted Stem Cell Transplant! |
| 69 | 2026 | — | IVERMECTIN and FENBENDAZOLE Testimonial - 68 year old Colorado man with Mantle Cell Lymphoma in the neck reports after 9 months |
| 70 | 2026 | 寛解 | IVERMECTIN and FENBENDAZOLE Testimonial - 70 year old UK woman with NHL B-Cell Lymphoma reports after 5 months - in near remission! |
| 71 | 2026 | — | IVERMECTIN and FENBENDAZOLE Testimonial - 71 year old Ontario man with Marginal Zone Lymphoma reports after 3 months |
| 72 | 2026 | 寛解 | IVERMECTIN and FENBENDAZOLE Testimonial - 72 year old Canadian man with B-Cell Lymphoma reports after 15 months: in remission! |
| 73 | 2026 | 寛解 | IVERMECTIN and FENBENDAZOLE Testimonial - 72 year old Quebec man with Hodgkin Lymphoma reports after 20 months: Cancer Free! |
| 74 | 2026 | — | IVERMECTIN and FENBENDAZOLE Testimonial - 73 year old Canadian-Japanese man with aggressive DLBCL Lymphoma (double hit) reports after 2 months |
| 75 | 2026 | 寛解 | IVERMECTIN and FENBENDAZOLE Testimonial - 73 year old New York woman with Mantle Cell Lymphoma of neck and axillary nodes reports after 5 months: Cancer Free! |
| 76 | 2026 | 寛解 | IVERMECTIN and FENBENDAZOLE Testimonial - 75 year old woman in THAILAND with DLBCL Lymphoma reports after 6 months: Cancer free but story doesn't have a happy ending. |
| 77 | 2026 | 寛解 | IVERMECTIN and FENBENDAZOLE Testimonial - 85 year old ARIZONA Man with B-Cell Lymphoma reports after 10 months - in Remission!! |

| # | 年 | 結果 | タイトル（原文） |
|---|---|---|---|
| 78 | 2026 | 改善 | IVERMECTIN and MEBENDAZOLE Testimonial - 44 year old Cameroon woman in NIGERIA with Multiple Myeloma & bone lesions reports after 12 months: complete resolution on PET of bone lesions & normal blood!! |
| 79 | 2026 | 改善 | IVERMECTIN and MEBENDAZOLE Testimonial - 51 year old Massachusetts woman with Stage 4 Breast Cancer to liver reports after 4 months: all metastases are shrinking! |
| 80 | 2026 | 改善 | IVERMECTIN and MEBENDAZOLE Testimonial - 55 year old California man with Stage 4 Colon Cancer reports after 6 months - all tumors are shrinking |
| 81 | 2026 | 改善 | IVERMECTIN and MEBENDAZOLE Testimonial - 56 year old North Carolina man with CLL Leukemia reports after 8 months - normalization of blood work, Oncologist changes follow-up from 3 to 6 months |
| 82 | 2026 | 改善 | IVERMECTIN and MEBENDAZOLE Testimonial - 60 year old California woman with Stage 4 Colon Cancer metastatic to Peritoneum reports after 8 months: all tumors shrinking!! |
| 83 | 2026 | 寛解 | IVERMECTIN and MEBENDAZOLE Testimonial - 75 year old TEXAS woman with Breast and Neck masses reports after 14 months. Almost all masses are gone or improved. No chemo. No Radiation. No Hormones. |
| 84 | 2026 | — | IVERMECTIN, FENBENDAZOLE and CBD Oil Testimonial - 66 year old OHIO man with Stage 4 Prostate Cancer metastatic to Bones reports after 5 months - all bone metastases HEALED! |
| 85 | 2026 | 寛解 | IVERMECTIN, FENBENDAZOLE and IP6 Testimonial - 60 year old Massachusetts man with Stage 4 DLBCL LYMPHOMA metastatic to bones achieves remission in less than 2 months! |
| 86 | 2026 | — | IVERMECTIN, FENBENDAZOLE and MEBENDAZOLE Testimonial - 36 year old man in South France with Stage 4 Hodgkin Lymphoma reports after 1 month |
| 87 | 2026 | 改善 | IVERMECTIN, FENBENDAZOLE and MEBENDAZOLE Testimonial - 42 year old woman in Netherlands with Stage 4 Rectal Adenocarcinoma reports after 6 months: All tumors shrinking! |
| 88 | 2026 | 寛解 | IVERMECTIN, FENBENDAZOLE and MEBENDAZOLE Testimonial - 56 year old Pennsylvania woman with Stage 4 Triple Negative Breast Cancer reports after 12 months: almost all disease is GONE! |
| 89 | 2026 | 改善 | IVERMECTIN, FENBENDAZOLE and MEBENDAZOLE Testimonial - 65 year old Illinois woman with Stage 4 Endometrial Cancer to bones reports after 3 months: all tumors shrinking! |
| 90 | 2026 | 寛解 | IVERMECTIN, FENBENDAZOLE, CBD, MCP Testimonial - 55 year old NEVADA woman with Stage 4 Rectal Squamous Cell Carcinoma reports after 6 months: 9cm tumor shrinks to 2.9cm and all metastatic disease gone |
| 91 | 2026 | 改善 | IVERMECTIN, FENBENDAZOLE, MEBENDAZOLE Testimonial - 30 year old UK man with AML Leukemia reports after 1 month: Blasts drop from 40.8% to 0.10% |
| 92 | 2026 | 改善 | IVERMECTIN, FENBENDAZOLE, MEBENDAZOLE Testimonial - 70 year old Pennsylvania man with Prostate Cancer reports after 15 months - PSA 107 to 0.2 and 95% skeleton involvement all clear!! |
| 93 | 2026 | — | IVERMECTIN, FENBENDAZOLE, MEBENDAZOLE and DMSO Testimonial - 65 year old Arkansas woman with CLL / SLL Leukemia for 19 years reports after 14 months |
| 94 | 2026 | 寛解 | IVERMECTIN, MEBENDAZOLE and CBD Testimonial - 68 year old Colorado man with Stage 3 Mantle Cell Lymphoma in the neck reports after 8 months: 90% cancer gone! |
| 95 | 2026 | 改善 | IVERMECTIN, MEBENDAZOLE and FENBENDAZOLE Testimonial - 46 year old Washington man with Stage 4 Colon Cancer reports after 4 months: all tumors shrinking up to 75%!! |
| 96 | 2026 | 寛解 | IVERMECTIN, MEBENDAZOLE, CBD, Curcumin Testimonial - 18 year old North Carolina boy with Hodgkin Lymphoma reports after 6 months - complete remission! |
| 97 | 2026 | — | IVERMECTIN, MEBENDAZOLE, CBD, Curcumin Testimonial - 72 year old Illinois woman with Multiple Myeloma reports after 8 months |
| 98 | 2026 | 寛解 | IVERMECTIN, MEBENDAZOLE, CBD, DMSO Testimonial - 31 year old Arizona Man with Plasmacytoma (Multiple Myeloma) reports after 8 months: Cancer Free! |
| 99 | 2026 | — | IVERMECTIN, MEBENDAZOLE, HYDROXYCHLOROQUINE Testimonial - 68 year old woman in Poland with Multiple Myeloma reports after 6 months |

## 肺がん (98)

| # | 年 | 結果 | タイトル（原文） |
|---|---|---|---|
| 1 | 2024 | — | IVERMECTIN Testimonial - 60s year old woman with Stage 4 Lung Cancer (Pfizer Turbo Cancer?) does extremely well after 6 weeks high dose Ivermectin and chemo combination! |
| 2 | 2024 | 改善 | IVERMECTIN Testimonial - Stage 4 Melanoma patient (young female) has improvement in lung and liver lesions after conventional immunotherapy reached its limit |
| 3 | 2024 | 改善 | IVERMECTIN and FENBENDAZOLE Testimonial - 40s year old woman with Stage 4 NCSCL Lung Cancer - dramatic improvement after 3 months! |

| # | 年 | 結果 | タイトル（原文） |
|---|---|---|---|
| 4 | 2025 | 改善 | IVERMECTIN & FENBENDAZOLE Testimonial - 60s year old Stage 4 Lung Cancer Patient has dramatic response with 37% shrinkage of Lung primary & 100% shrinkage of adrenal and splenic metastases! |
| 5 | 2025 | 改善 | IVERMECTIN AND FENBENDAZOLE Testimonial - 66 year old Florida Woman with a new Lung Cancer reports after 6 months with a 95% Lung tumor shrinkage!! |
| 6 | 2025 | 改善 | IVERMECTIN Testimonial - 78 year old Canadian Man with New Lung Cancer sees tumor shrink by 70% in 1 month!! |
| 7 | 2025 | — | IVERMECTIN Testimonial - Chronic Cough months after a Lung Infection |
| 8 | 2025 | — | IVERMECTIN and CHLORINE DIOXIDE Testimonial - Farmer clears his Lung Cancer, leaving his surgeons dumbfounded |
| 9 | 2025 | — | IVERMECTIN and FENBENDAZOLE TESTIMONIAL - 60s year old Nebraska woman with Stage 4 Lung Cancer was saved from Hospice after only 1 month! |
| 10 | 2025 | 改善 | IVERMECTIN and FENBENDAZOLE Testimonial - 35 year old UK woman with Stage 4 Colorectal cancer metastatic to lungs has improvement after 2.5 months! |
| 11 | 2025 | — | IVERMECTIN and FENBENDAZOLE Testimonial - 37 year old woman from Portugal with Stage 4 Colorectal Cancer and lung metastases reports after 6 months |
| 12 | 2025 | 改善 | IVERMECTIN and FENBENDAZOLE Testimonial - 40s year old California Man with Stage 4 Lung Cancer (post three Pfizer COVID-19 Vaccines, Turbo Cancer?) sees dramatic improvement in 3 months |
| 13 | 2025 | 寛解 | IVERMECTIN and FENBENDAZOLE Testimonial - 42 year old woman with Stage 4 Kidney Cancer to lungs, liver and shoulder, is Cancer Free after one year! |
| 14 | 2025 | 寛解 | IVERMECTIN and FENBENDAZOLE Testimonial - 45 year old UK woman with Stage 4 Non-Small Cell Lung Cancer with lymph node, liver and adrenal metastases, has 75% of disease gone after 4 months! |
| 15 | 2025 | 改善 | IVERMECTIN and FENBENDAZOLE Testimonial - 45 year old USA man with Stage 4 Lung Cancer sees 75% tumor shrinkage after 4 months! |
| 16 | 2025 | — | IVERMECTIN and FENBENDAZOLE Testimonial - 48 year old Oklahoma woman with Stage 4 Lung Cancer and extensive bone and adrenal metastases has almost complete resolution after 6 weeks! |
| 17 | 2025 | — | IVERMECTIN and FENBENDAZOLE Testimonial - 52 year old California man diagnosed with Stage 4 Colon Cancer metastatic to liver and lungs has a dramatic response on PET/CT after only 2 months! |
| 18 | 2025 | — | IVERMECTIN and FENBENDAZOLE Testimonial - 53 year old USA man with Stage 4 NSCLC Lung Cancer metastatic to lymph nodes, adrenals, has almost complete resolution after 1 month! |
| 19 | 2025 | 改善 | IVERMECTIN and FENBENDAZOLE Testimonial - 55 year old Texas man with Multifocal Neuroendocrine Lung Cancer reports after 1 year (95% tumor shrinkage) - Surgeon was left completely speechless! |
| 20 | 2025 | — | IVERMECTIN and FENBENDAZOLE Testimonial - 55 year old man in SERBIA with Stage 4 Colon Cancer Metastatic to liver and lungs reports after 3 months |
| 21 | 2025 | 寛解 | IVERMECTIN and FENBENDAZOLE Testimonial - 57 year old Canadian woman with Stage 4 Rectal Cancer with liver and lung metastases sees dramatic results! Liver mets shrink in half, lung mets gone! |
| 22 | 2025 | 寛解 | IVERMECTIN and FENBENDAZOLE Testimonial - 61 year old New Jersey woman with Stage 3 SCLC Lung Ca reports after 4 months - complete remission - Oncologist shocked and at a loss for words!! |
| 23 | 2025 | 改善 | IVERMECTIN and FENBENDAZOLE Testimonial - 61 year old Texas woman with Stage 4 NSCLC Lung Cancer to bones sees dramatic improvement after 2.5 months (75-81% tumor shrinkage) |
| 24 | 2025 | — | IVERMECTIN and FENBENDAZOLE Testimonial - 63 year old Australian man diagnosed with Stage 4 Small Cell Lung Cancer metastatic to lymph nodes reports after 3 months - almost complete resolution! |
| 25 | 2025 | 寛解 | IVERMECTIN and FENBENDAZOLE Testimonial - 63 year old Florida man with Stage 4 Renal Cell Clear Cell Cancer metastatic to lungs becomes "CANCER FREE" after 3 months! |
| 26 | 2025 | — | IVERMECTIN and FENBENDAZOLE Testimonial - 64 year old Idaho man with Stage 4 NSCLC Lung cancer and Thyroid Cancer reports after 2 months |
| 27 | 2025 | 改善 | IVERMECTIN and FENBENDAZOLE Testimonial - 68 year old UK woman with Stage 4 Small Cell Lung Cancer has dramatic response after 3 months, 99.5% tumor shrinkage! |
| 28 | 2025 | 改善 | IVERMECTIN and FENBENDAZOLE Testimonial - 68M with Stage 4 Clear Cell Renal Cell Carcinoma - shrinking lung metastases by 60-70%! |
| 29 | 2025 | 改善 | IVERMECTIN and FENBENDAZOLE Testimonial - 69 year old Alberta woman with Stage 4 Small Cell Lung Cancer responds dramatically! Lung masses and lymph nodes shrink on CT. |
| 30 | 2025 | — | IVERMECTIN and FENBENDAZOLE Testimonial - 69 year old Florida Man with 8cm Stage 3 Small Cell Lung Cancer reports after 2 months (shocking CT imaging included) |
| 31 | 2025 | 改善 | IVERMECTIN and FENBENDAZOLE Testimonial - 70 year old woman Stage 4 Spindle Cell Sarcoma with lung metastases has tumor shrinkage |

| # | 年 | 結果 | タイトル（原文） |
|---|---|---|---|
| 32 | 2025 | — | IVERMECTIN and FENBENDAZOLE Testimonial - 72 year old Canadian Stage 4 Lung Cancer patient clears a 30 year Scalp Psoriasis problem! |
| 33 | 2025 | 寛解 | IVERMECTIN and FENBENDAZOLE Testimonial - 72 year old woman with Stage 4 NSCLC Lung Cancer has a dramatic response in 3 months with most metastases completely disappearing! |
| 34 | 2025 | 改善 | IVERMECTIN and FENBENDAZOLE Testimonial - 73 year old California woman with Stage 4 NSCLC Lung Cancer metastatic to liver and nodes has 40% tumor shrinkage after 1 month |
| 35 | 2025 | 改善 | IVERMECTIN and FENBENDAZOLE Testimonial - 75 year old Stage 4 Urothelial Bladder Cancer patient with metastases to lungs, liver, bones and lymph nodes has dramatic improvement on PET/CT! |
| 36 | 2025 | 改善 | IVERMECTIN and FENBENDAZOLE Testimonial - 78 year old GERMAN man with NSCLC Lung Cancer sees dramatic tumor shrinkage (96%) after 5 months! |
| 37 | 2025 | — | IVERMECTIN and FENBENDAZOLE Testimonial - 81 year old California man with Stage 4 Lung Cancer (8.4cm) metastatic to left adrenal (3.9cm) - update at 5 months - almost complete resolution! |
| 38 | 2025 | — | IVERMECTIN and FENBENDAZOLE Testimonial - 83 year old Canadian woman with Newly diagnosed Lung Cancer reports after 4 months |
| 39 | 2025 | 改善 | IVERMECTIN and FENBENDAZOLE Testimonial 72 year old Ohio man with Stage 4 Lung Cancer sees shrinkage of lung tumors up to 96% after only 1 month! |
| 40 | 2025 | 改善 | IVERMECTIN and FENBENDZOLE Testimonial - 53 yo UK man with Stage 4 Lung Cancer reports after 10 months, Lung Tumor continues to shrink (70% shrinkage) - patient outlives prognosis given by Oncologist! |
| 41 | 2025 | — | IVERMECTIN and FENBENDZOLE Testimonial - 89 year old Florida woman with multifocal Lung Cancer reports after 5 months |
| 42 | 2025 | 改善 | IVERMECTIN and MEBENDAZOLE Testimonial - 2 year old girl in India with Wilm's Tumor (Kidney Cancer) metastatic to the lungs is improving. My youngest cancer patient! |
| 43 | 2025 | — | IVERMECTIN and MEBENDAZOLE Testimonial - 25 year old woman in Greece with Stage 4 Ewing Sarcoma metastatic to the lungs, sees positive results after 2 months |
| 44 | 2025 | — | IVERMECTIN and MEBENDAZOLE Testimonial - 49 year old woman from Lebanon with aggressive undifferentiated Stage 4 Lung Cancer has miraculous PET four months later! |
| 45 | 2025 | — | IVERMECTIN and MEBENDAZOLE Testimonial - 53 year old man in INDIA was diagnosed with Stage 4 Myxofibrosarcoma of leg with lung and abdominal metastases - has a dramatic response in 2.5 months! |
| 46 | 2025 | 寛解 | IVERMECTIN and MEBENDAZOLE Testimonial - 62 year old man with Head and Neck Squamous Cell Carcinoma of Tonsil (HPV+) progressing with Lung Metastases - Cancer Free after 2.5 months! |
| 47 | 2025 | — | IVERMECTIN and MEBENDAZOLE Testimonial - 69 year old Australian man with Stage 4 Esophageal cancer and lung metastases reports after 2 months |
| 48 | 2025 | — | IVERMECTIN and MEBENDAZOLE and CBD Oil Testimonial - 69 year old Pennsylvania woman with Stage 4 NSCLC Lung Cancer metastatic to bones, reports after 4 months |
| 49 | 2025 | — | IVERMECTIN, FENBENDAZOLE and MEBENDAZOLE Testimonial - 51 year old UK man with Stage 4 Mixed Germ Cell Testicular Cancer metastatic to the lung reports after 6 months! Surgeon is absolutely shocked. |
| 50 | 2025 | — | IVERMECTIN, FENBENDAZOLE and MEBENDAZOLE Testimonial - 61 year old Texas woman with 2 cancers: Sarcoma of arm metastatic to adrenal, and Neuroendocrine Cancer of the Lung reports after 3 months |
| 51 | 2025 | — | IVERMECTIN, FENBENDAZOLE, ARTEMISIA ANNUA Testimonial - 61 year old woman from Skopje, North Macedonia with NSCLC Lung Cancer (and Large Cell Neuroendocrine Lung Ca) reports after 3 months |
| 52 | 2025 | 改善 | IVERMECTIN, FENBENDAZOLE, CBD Oil Testimonial - 46 year old Massachusetts woman with 5.3cm advanced Lung Cancer after 3 Moderna mRNA Vaccines reports after 4 months - dramatic tumor shrinkage to 1.0cm |
| 53 | 2025 | — | IVERMECTIN, FENBENDAZOLE, CBD Oil Testimonial - 54 year old California woman with Stage 4 NSCLC Lung Cancer reports after 4 months - the results are stunning! |
| 54 | 2025 | 寛解 | IVERMECTIN, FENBENDAZOLE, CBD Oil Testimonial - 72 year old Ohio man with Stage 4 NSCLC Lung Cancer reports after 8 months - in remission |
| 55 | 2025 | 改善 | IVERMECTIN, FENBENDAZOLE, MEBENDAZOLE, ITRACONAZOLE, DOXYCYCLINE, DMSO Testimonial - 59 year old South Carolina woman with Stage 3 NSCLC Lung Ca reports after 3 months - 91% tumor shrinkage |
| 56 | 2025 | 寛解 | IVERMECTIN, MEBENDAZOLE and FENBENDAZOLE Testimonial - 44 yo Texas man was diagnosed with Stage 4 TURBO Lung Cancer after 2 Pfizer vaccines (high Spike protein 4 years later) - now NED after 4 months! |
| 57 | 2025 | 改善 | VIDEO TESTIMONIAL - Stage 4 Lung Cancer resolved in 8 months with Fenbendazole and CBD Oil |
| 58 | 2026 | — | IVERMECTIN and FENBENDAZOLE (with Tagrisso) Testimonial - 67 year old woman in Minnesota with Stage 4 NSCLC Lung Cancer metastatic to bone reports after 11 months |

| # | 年 | 結果 | タイトル（原文） |
|---|---|---|---|
| 59 | 2026 | 改善 | IVERMECTIN and FENBENDAZOLE Testimonial - 52 year old SERBIAN man with Stage 4 Lung Cancer reports after 2 months: tumor shrinks 50%!! |
| 60 | 2026 | 寛解 | IVERMECTIN and FENBENDAZOLE Testimonial - 53 year old UK man with Stage 4 NSCLC Lung Cancer reports after 12 months: now Cancer Free!! |
| 61 | 2026 | 寛解 | IVERMECTIN and FENBENDAZOLE Testimonial - 54 year old Australian man with (3 Pfizer COVID-19 Vaccines) Stage 4 Esophageal Adenocarcinoma metastatic to liver and lungs reports after 12 months: NED! |
| 62 | 2026 | 改善 | IVERMECTIN and FENBENDAZOLE Testimonial - 54 year old California woman with Stage 4 NSCLC Lung Cancer 6.4x5.3cm with soft tissue metastases reports after 8 months: 93% lung mass tumor shrinkage! |
| 63 | 2026 | 改善 | IVERMECTIN and FENBENDAZOLE Testimonial - 61 year old woman from North Macedonia with Lung Cancer reports after 14 months: 5.3cm Lung tumor shrunk to 3.0cm |
| 64 | 2026 | 寛解 | IVERMECTIN and FENBENDAZOLE Testimonial - 62 year old woman in MOROCCO with Stage 4 Lung Cancer to bones reports after 1.5 months: CANCER FREE!! |
| 65 | 2026 | 寛解 | IVERMECTIN and FENBENDAZOLE Testimonial - 65 year old Pennsylvania woman with Stage 4 NSCLC Lung Cancer reports after 6 months - CANCER FREE |
| 66 | 2026 | 改善 | IVERMECTIN and FENBENDAZOLE Testimonial - 65 year old woman in FRANCE with Stage 4 Small Cell Lung Cancer reports incredible results - tumors shrink by 90%! |
| 67 | 2026 | — | IVERMECTIN and FENBENDAZOLE Testimonial - 66 year old North Carolina Lawyer with Stage 4 NSCLC Lung Cancer Reports after 12 months - Fascinating Story!! |
| 68 | 2026 | — | IVERMECTIN and FENBENDAZOLE Testimonial - 66 year old Ontario woman with Small Cell LUNG Cancer with right hilar and subcarinal masses has excellent response after 5 months |
| 69 | 2026 | — | IVERMECTIN and FENBENDAZOLE Testimonial - 67 year old MINNESOTA woman with Stage 4 NSCLC Lung Cancer reports after 3 months - miraculous turnaround! |
| 70 | 2026 | 寛解 | IVERMECTIN and FENBENDAZOLE Testimonial - 67 year old West Virginia woman with Neuroendocrine Lung Cancer Large Cell reports after 5 months: CANCER FREE!! |
| 71 | 2026 | — | IVERMECTIN and FENBENDAZOLE Testimonial - 68 year old woman in CZECH REPUBLIC with Stage 4 Lung Cancer metastatic to bones reports after 10 months |
| 72 | 2026 | 改善 | IVERMECTIN and FENBENDAZOLE Testimonial - 73 year old woman in NORTHERN IRELAND with Stage 4 Small Cell Lung Cancer reports after 3 months: 50% tumor shrinkage! |
| 73 | 2026 | 寛解 | IVERMECTIN and FENBENDAZOLE Testimonial - 78 year old Canadian man with a large 5.3cm Lung Cancer reports after 10 months - Cancer Free!! |
| 74 | 2026 | 改善 | IVERMECTIN and FENBENDAZOLE Testimonial - 83 year old man in LEBANON with multifocal Lung Cancer reports after 5 months - dramatic tumor shrinkage by 83% |
| 75 | 2026 | 寛解 | IVERMECTIN and FENBENDAZOLE Testimonial - 85 year old Pennsylvania woman with Lung Cancer reports after 6 months: Cancer Free!! |
| 76 | 2026 | 改善 | IVERMECTIN and FENBENDAZOLE Testimonial - 86 year old California woman with Stage 4 Thyroid Cancer metastatic to lungs reports after 6 months: stable or shrinking |
| 77 | 2026 | 寛解 | IVERMECTIN and MEBENDAZOLE Testimonial - 1 year old Texas boy with Wilm's Tumor 8cm kidney mass and lung metastases reports after 3 months - Lung metastases gone! WORLD FIRST... |
| 78 | 2026 | 安定 | IVERMECTIN and MEBENDAZOLE Testimonial - 55 year old UK man with Stage 4 Spindle Cell Sarcoma metastatic to the Lungs reports after 16 months: Stable disease! |
| 79 | 2026 | 寛解 | IVERMECTIN and MEBENDAZOLE Testimonial - 63 year old woman in URUGUAY with Lung Cancer Recurrence reports after 5 months: No evidence of disease! |
| 80 | 2026 | 改善 | IVERMECTIN and MEBENDAZOLE Testimonial - 64 year old woman in RUSSIA with Stage 4 Colon Cancer with pelvic and lung metastases reports after 4 months: improving! |
| 81 | 2026 | 寛解 | IVERMECTIN and MEBENDAZOLE Testimonial - 68 year old California man with Stage 4 Kidney Cancer metastatic to lungs reports after 15 months: In remission! |
| 82 | 2026 | — | IVERMECTIN, FENBENDAZOLE Testimonial - 68 year old UK Man with NSCLC Lung Ca reports after 14 months |
| 83 | 2026 | — | IVERMECTIN, FENBENDAZOLE Testimonial from another FLORIDA DOCTOR - 72 year old Nurse with 6cm Lung Mass sees complete resolution after 6 months!! |
| 84 | 2026 | 改善 | IVERMECTIN, FENBENDAZOLE and CBD Oil Testimonial - 54 year old Arizona woman with Stage 4 NSCLC Lung Cancer and extensive metastases reports after 3 months with dramatic improvements! |
| 85 | 2026 | 改善 | IVERMECTIN, FENBENDAZOLE and MEBENDAZOLE Testimonial - 37 year old UK woman with Stage 4 SCLC Lung Cancer reports after 4 months: 96% tumor shrinkage - first good news!! |

| # | 年 | 結果 | タイトル（原文） |
|---|---|---|---|
| 86 | 2026 | — | IVERMECTIN, FENBENDAZOLE and MEBENDAZOLE Testimonial - 51 year old Engineer from CZECH REPUBLIC with Stage 4 NSCLC Lung Cancer Reports after 4 months - Oncologist is surprised! |
| 87 | 2026 | 改善 | IVERMECTIN, FENBENDAZOLE and MEBENDAZOLE Testimonial - 59 year old ARIZONA woman with Stage 4 Mesothelioma, Pleural, reports after 3 months - shrinking nodules! World First. |
| 88 | 2026 | — | IVERMECTIN, FENBENDAZOLE and MEBENDAZOLE Testimonial - 80 year old man with Stage 4 NSCLC Lung Cancer reports after 6 months: Oncologist shocked! |
| 89 | 2026 | 改善 | IVERMECTIN, FENBENDAZOLE and MEBENDAZOLE Testimonial - 81yo Canadian woman with early stage Lung Cancer reports after 12 months - Lung Tumor shrinks with no chemo, no radiation, no Oncology treatment! |
| 90 | 2026 | — | IVERMECTIN, FENBENDAZOLE, CBD Oil Testimonial - 64 year old Oklahoma woman with Stage 4 NSCLC Lung Cancer reports after 3 months |
| 91 | 2026 | — | IVERMECTIN, FENBENDAZOLE, CBD and MCP Testimonial - 65 year old Tennessee woman with Stage 4 Lung Cancer metastatic to bones who was given 2 months to live, survived almost three years! |
| 92 | 2026 | 寛解 | IVERMECTIN, FENBENDAZOLE, DMSO, CBD Oil Testimonial - 59 year old South Carolina woman with Stage 3 NSCLC Lung Cancer and bulky 6-7cm tumors, reports after 5 months - in remission! |
| 93 | 2026 | — | IVERMECTIN, FENBENDAZOLE, MCP, CBD Testimonial - 63 year old Canadian woman with Stage 4 Lung Cancer reports after 17 months |
| 94 | 2026 | 改善 | IVERMECTIN, FENBENDAZOLE, MEBENDAZOLE, CBD Testimonial - 65 year old North Carolina man with Stage 4 Lung Cancer metastatic to bones reports after 4 months: tumors shrinking! |
| 95 | 2026 | 寛解 | IVERMECTIN, FENBENDAZOLE, MELATONIN, CBD Oil Testimonial - 67 year old Pennsylvania woman with Stage 4 Small Cell Lung Cancer reports after 8 months: Cancer Free! |
| 96 | 2026 | 寛解 | IVERMECTIN, MEBENDAZOLE and FENBENDAZOLE Testimonial - 63 year old Louisiana woman with Mesothelioma and Salivary Gland Cancer reports after 9 months - Cancer Free! Oncologist shocked! |
| 97 | 2026 | 改善 | IVERMECTIN, MEBENDAZOLE and FENBENDAZOLE Testimonial - 87 year old Texas man with Stage 4 Small Cell Lung Cancer reports after 4 months: major improvements!! |
| 98 | 2026 | 寛解 | IVERMECTIN, MEBENDAZOLE, CBD Oil Testimonial - 69 year old AUSTRALIAN man with Stage 4 Esophageal Cancer metastatic to lungs reports after 1 year: NED! |

## 前立腺がん (98)

| # | 年 | 結果 | タイトル（原文） |
|---|---|---|---|
| 1 | 2024 | 改善 | IVERMECTIN and FENBENDAZOLE Testimonial - 60s year old Early Stage Prostate Cancer patient, Gleason 7, PSA drop 4.6 to 2.46 in 35 days! |
| 2 | 2024 | 改善 | IVERMECTIN and FENBENDAZOLE Testimonial - 79 year old Canadian man with Stage 4 Prostate Cancer to Lymph nodes - everything is shrinking 4 months later! |
| 3 | 2024 | 改善 | IVERMECTIN and FENBENDAZOLE Testimonial - Stage 4 Prostate Cancer patient - PSA drops 1533 to 968 in 12 days - is fatigue and bone pain normal? |
| 4 | 2024 | 改善 | IVERMECTIN and FENBENDAZOLE Testimonial - Stage 4 Prostate Cancer patient from Ecuador, Gleason 8, goes on Protocol and PSA drops from 800 to 18 in 3 months! |
| 5 | 2025 | 改善 | IVERMECTIN Testimonial - 57 year old Firefighter with Prostate Cancer sees PIRADS-5 reduce to PIRADS-2 |
| 6 | 2025 | 寛解 | IVERMECTIN Testimonial - 76 year old Stage 4 Prostate Cancer patient took Ivermectin for 4 months for a single bone metastasis in sacrum - now cancer free |
| 7 | 2025 | — | IVERMECTIN and FENBEDAZOLE and CBD Oil Testimonial - 77 year old North Carolina man with Stage 4 Prostate Cancer metastatic to lungs, bones, has almost complete resolution of cancer after 5 months!! |
| 8 | 2025 | — | IVERMECTIN and FENBENDAZOLE - Six short but incredible Prostate Cancer Testimonials! |
| 9 | 2025 | 改善 | IVERMECTIN and FENBENDAZOLE TESTIMONIAL - 87 year old WA man with Stage 4 Prostate Cancer metastatic to bones & spine, has dramatic response, PSA 2093 to 39, shocks Oncologist! |
| 10 | 2025 | 寛解 | IVERMECTIN and FENBENDAZOLE Testimonial - 54 year old Physician from Georgia was diagnosed with Prostate Cancer Recurrence, reports after 4 months that he is in remission! |
| 11 | 2025 | — | IVERMECTIN and FENBENDAZOLE Testimonial - 58 year old man from WA, USA, with Stage 4 Prostate Cancer to bones, Gleason 9, reports after 3 months |
| 12 | 2025 | — | IVERMECTIN and FENBENDAZOLE Testimonial - 60 year old North Carolina man with Stage 4 Prostate Cancer to bones, Gleason 9, has amazing response after 6 months |

| # | 年 | 結果 | タイトル（原文） |
|---|---|---|---|
| 13 | 2025 | 改善 | IVERMECTIN and FENBENDAZOLE Testimonial - 60 year old USA man diagnosed with Stage 4 Prostate Cancer Gleason 9 and bone metastases. PSA dropped from 141 to 0.25 in 3 months! |
| 14 | 2025 | 改善 | IVERMECTIN and FENBENDAZOLE Testimonial - 61 year old Houston, Texas man with newly diagnosed Prostate Cancer reports after 3 months - his Gleason Score dropped! |
| 15 | 2025 | 改善 | IVERMECTIN and FENBENDAZOLE Testimonial - 61 year old NC man with Gleason 8 Prostate Cancer has no spread on surgery and drops to Gleason 7, as PSA also drops |
| 16 | 2025 | — | IVERMECTIN and FENBENDAZOLE Testimonial - 63 year old Missouri man with Stage 4 Prostate Cancer reports after 3 months, downstaged to Stage 2 or lower! |
| 17 | 2025 | — | IVERMECTIN and FENBENDAZOLE Testimonial - 63 year old NY man with Stage 4 Prostate mCRPC sees PSA drop for first time |
| 18 | 2025 | — | IVERMECTIN and FENBENDAZOLE Testimonial - 63 year old New York man with Stage 4 Prostate Cancer reports after 4 months |
| 19 | 2025 | 改善 | IVERMECTIN and FENBENDAZOLE Testimonial - 64 year old Nevada man with Stage 4 Prostate Cancer metastatic to lungs and spine - PSA drops 79 to 0.32 after 4 months |
| 20 | 2025 | 改善 | IVERMECTIN and FENBENDAZOLE Testimonial - 65 year old Florida man with new Prostate Cancer sees improvement after 4 months |
| 21 | 2025 | — | IVERMECTIN and FENBENDAZOLE Testimonial - 65 year old OHIO man with Stage 4 Prostate Cancer Metastatic to bones reports after 7 months |
| 22 | 2025 | 改善 | IVERMECTIN and FENBENDAZOLE Testimonial - 66 year old Australian man with 5 small children and Stage 4 Prostate Cancer sees "profound" improvement according to his urologist after 5 months |
| 23 | 2025 | — | IVERMECTIN and FENBENDAZOLE Testimonial - 66 year old TEXAS man with Stage 4 Prostate Cancer has a miraculous response after 4 months! |
| 24 | 2025 | — | IVERMECTIN and FENBENDAZOLE Testimonial - 68 year old California man with Stage 4 Prostate Cancer was abandoned by Oncology as a paraplegic, after the cancer destroyed his vertebrae. He now walks. |
| 25 | 2025 | — | IVERMECTIN and FENBENDAZOLE Testimonial - 68 year old Texas man with Stage 4 Prostate Cancer metastatic to lungs and bones reports after 12 months!! |
| 26 | 2025 | 改善 | IVERMECTIN and FENBENDAZOLE Testimonial - 69 year old Canadian man with Stage 4 Prostate Cancer has major improvement after 4 months! |
| 27 | 2025 | — | IVERMECTIN and FENBENDAZOLE Testimonial - 69 year old Nevada man with Stage 4 Prostate Cancer has incredible clinical response - from needing a walker to hiking again!! |
| 28 | 2025 | 寛解 | IVERMECTIN and FENBENDAZOLE Testimonial - 69 year old man diagnosed with Inoperable Prostate Cancer reports after 1.5 years (18 months) - no conventional therapy and cancer is gone. |
| 29 | 2025 | — | IVERMECTIN and FENBENDAZOLE Testimonial - 72 year old Canadian man with Stage 4 Prostate Cancer reports after 8 months |
| 30 | 2025 | — | IVERMECTIN and FENBENDAZOLE Testimonial - 76 year old Canadian man with Stage 4 Prostate Cancer reports after 2 months |
| 31 | 2025 | — | IVERMECTIN and FENBENDAZOLE Testimonial - 76 year old Idaho man cures his Early Stage Prostate Cancer in 6 months. No conventional cancer treatment. |
| 32 | 2025 | — | IVERMECTIN and FENBENDAZOLE Testimonial - 77 year old Australian man with newly diagnosed Stage 4 Prostate Cancer reports after 3 months |
| 33 | 2025 | 改善 | IVERMECTIN and FENBENDAZOLE Testimonial - 78 year old Australian man with Stage 4 Prostate Cancer sees PSA 385 to 1.2 and tumors shrinking! |
| 34 | 2025 | — | IVERMECTIN and FENBENDAZOLE Testimonial - 87 year old Washington man with Stage 4 Prostate Cancer reports after 6 months |
| 35 | 2025 | — | IVERMECTIN and FENBENDAZOLE Testimonial - Florida man with Stage 2 Prostate Cancer and PSA 8.9 clears it completely within 5 months! |
| 36 | 2025 | 改善 | IVERMECTIN and MEBENDAZOLE Testimonial - 60s year old UK patient with new Stage 4 Prostate Cancer metastatic to bones, with one barely functioning kidney, sees 99% drop in PSA, metastases shrinking! |
| 37 | 2025 | 改善 | IVERMECTIN, FENBENDAZOLE and MEBENDAZOLE Testimonial - 66 year old Stage 4 Prostate Cancer patient battling Gleason 9 for 10 years. We went to war with his stubborn cancer. PSA 2798 to 33!! |
| 38 | 2025 | — | IVERMECTIN, FENBENDAZOLE, CBD Oil Testimonial - 67 year old Missouri Physician with Stage 4 Prostate Cancer and positive surgical margins, reports after 5 months |
| 39 | 2025 | 寛解 | IVERMECTIN, FENBENDAZOLE, CBD Oil Testimonial - 68 yo Virginia man with Stage 4 Prostate Cancer Gleason 9 reports after 6 months: complete remission. Oncologist: "these kinds of results rarely happen" |

| # | 年 | 結果 | タイトル（原文） |
|---|---|---|---|
| 40 | 2025 | 寛解 | IVERMECTIN, FENBENDAZOLE, CBD Oil and Modified Citrus Pectin Testimonial - 66 yo Australian man Stage 4 Prostate Cancer reports after 8 months - PSA drop 736 to 5, most extraprostatic disease gone |
| 41 | 2025 | — | IVERMECTIN, FENBENDAZOLE, CBD Oil and Modified Citrus Pectin Testimonial - 75 year old Nevada man with Stage 4 Prostate Cancer reports after 6 months!! |
| 42 | 2025 | — | IVERMECTIN, FENBENDAZOLE, CBD Oil and Modified Citrus Pectin Testimonial - 78 year old Idaho man (Vietnam Veteran) with Early Stage 2 Prostate Cancer reports after 5 months |
| 43 | 2025 | 寛解 | IVERMECTIN, FENBENDAZOLE, CBD, MCP Testimonial - 75 year old South Africa man with Stage 4 Prostate Cancer reports after 10 months: PSA 289 to 0.9, most metastases improved or gone! |
| 44 | 2025 | 改善 | IVERMECTIN, FENBENDAZOLE, CBD, MCP Testimonial - 87 year old Washington man with Stage 4 Prostate Cancer reports after 8 months: PSA 2093 to 3.1, best in 10 years! |
| 45 | 2025 | 改善 | Ivermectin and Fenbendazole Testimonial - Alberta man avoids radical prostatectomy and full pelvic radiation, PSA 9.0 to 1.7 and doing great! |
| 46 | 2025 | 改善 | SODIUM BICARBONATE and HONEY Testimonial - Man with Prostate Cancer reduces PSA from 5.8 to 0.8 in 2 weeks - Literature Review and Deep Dive - is there something to this? |
| 47 | 2026 | — | IVERMECTIN Testimonial - GERMAN Doctor shares his success story with Prostate Cancer recurrence and 12 months of Ivermectin - 90% drop in Circulating Cancer Cells! |
| 48 | 2026 | 改善 | IVERMECTIN and FENBENDAZOLE Testimonial - 49 year old Illinois man with Stage 4 Prostate Cancer reports after 6 months: dramatic improvement... |
| 49 | 2026 | 寛解 | IVERMECTIN and FENBENDAZOLE Testimonial - 51 year old Illinois man with Stage 4 Prostate Neuroendocrine cancer reports after 4 months - Cancer Free! |
| 50 | 2026 | 改善 | IVERMECTIN and FENBENDAZOLE Testimonial - 53 year old CONNECTICUT man with Prostate Cancer reports after 6 months: PSA dropped 948 to 1.4!! |
| 51 | 2026 | 改善 | IVERMECTIN and FENBENDAZOLE Testimonial - 53 year old man from Connecticut with Stage 4 Prostate Cancer to bones reports after 6 months: PSA drops 99.9%! |
| 52 | 2026 | 改善 | IVERMECTIN and FENBENDAZOLE Testimonial - 61 year old COLORADO Man with new Prostate Cancer Gleason 6 reports after 3 months: PSA drops, tumors shrink, PIRADS goes down |
| 53 | 2026 | — | IVERMECTIN and FENBENDAZOLE Testimonial - 62 year old FLORIDA man with Stage 4 Prostate Cancer (Neuroendocrine) to bones reports after 2 months - major turnaround! |
| 54 | 2026 | 改善 | IVERMECTIN and FENBENDAZOLE Testimonial - 63 year old California man with Stage 4 Prostate Cancer Gleason 9 - reports after to 10 months: PSA 44 to < 0.01! |
| 55 | 2026 | — | IVERMECTIN and FENBENDAZOLE Testimonial - 63 year old man with Stage 4 Prostate cancer and extensive metastases reports after 6 months with a miraculous turnaround!! |
| 56 | 2026 | — | IVERMECTIN and FENBENDAZOLE Testimonial - 65 year old man in ITALY with Stage 4 Prostate Cancer to bones reports after 2 months: PSA continues to drop! |
| 57 | 2026 | 改善 | IVERMECTIN and FENBENDAZOLE Testimonial - 66 year old Canadian man with New Stage 4 Prostate Cancer (Gleason 9) reports after 8 months: nodal metastases shrunk, PSA 42 to 0.2! |
| 58 | 2026 | — | IVERMECTIN and FENBENDAZOLE Testimonial - 66 year old Texas Man with Stage 4 Prostate Cancer to bones reports after 8 months: healed bone metastases! No chemo, no hormones... |
| 59 | 2026 | — | IVERMECTIN and FENBENDAZOLE Testimonial - 66 year old Texas man with Stage 4 Prostate Cancer and extensive bone metastases reports after 10 months |
| 60 | 2026 | — | IVERMECTIN and FENBENDAZOLE Testimonial - 67 year old man with new Prostate Cancer skeptical of repurposed drugs, reports after 3 months: “I did not really think it would work” |
| 61 | 2026 | 改善 | IVERMECTIN and FENBENDAZOLE Testimonial - 68 year old Ohio man with Prostate Cancer reports after 9 months: PSA dropping 30% while refusing conventional Oncology treatments |
| 62 | 2026 | 改善 | IVERMECTIN and FENBENDAZOLE Testimonial - 69 year old Utah man with Prostate Cancer Reports after 1 year: PSA dropped from 8.2 to 2.1! |
| 63 | 2026 | 寛解 | IVERMECTIN and FENBENDAZOLE Testimonial - 70 year old FLORIDA man with Stage 4 Prostate Cancer metastatic to bones reports after 12 months: Cancer Free! |
| 64 | 2026 | — | IVERMECTIN and FENBENDAZOLE Testimonial - 71 year old Canadian man with Prostate Cancer metastatic to pelvic nodes reports after 18 months |
| 65 | 2026 | 改善 | IVERMECTIN and FENBENDAZOLE Testimonial - 73 year old NEVADA Man with Prostate Cancer Gleason 8 reports after 6 months - PSA starts dropping first time in 2 years! |
| 66 | 2026 | 寛解 | IVERMECTIN and FENBENDAZOLE Testimonial - 75 year old man from SWEDEN with Stage 4 Prostate Cancer reports after 5 months: almost cancer free! |

| # | 年 | 結果 | タイトル（原文） |
|---|---|---|---|
| 67 | 2026 | 寛解 | IVERMECTIN and FENBENDAZOLE Testimonial - 75 year old man in Bangalore INDIA with Prostate Cancer reports after 5 months - PSA 30 to 0.26, 2.5cm tumor almost gone!! |
| 68 | 2026 | 改善 | IVERMECTIN and FENBENDAZOLE Testimonial - 77 year old Arizona Man with Stage 4 Prostate Cancer reports after 18 months!! Still improving!! |
| 69 | 2026 | — | IVERMECTIN and FENBENDAZOLE Testimonial - 77 year old Australian man with Stage 4 Prostate Cancer reports after 3 months |
| 70 | 2026 | 改善 | IVERMECTIN and FENBENDAZOLE Testimonial - 84 year old Florida Man with Stage 4 Prostate Cancer Reports after 4 months: PSA 425 to 2.2, ALK Phos 3655 to 209! |
| 71 | 2026 | 改善 | IVERMECTIN and FENBENDAZOLE Testimonial - 84 year old man in Maryland with Prostate Cancer Gleason 9 reports after 10 months: PSA dropped 7.7 to 0.3! |
| 72 | 2026 | — | IVERMECTIN and FENBENDAZOLE Testimonial - US AIRFORCE VETERAN with new Prostate Cancer diagnosis gives a detailed account of his 12 month journey with our ISOM Protocol |
| 73 | 2026 | — | IVERMECTIN and FENBENDAZOLE Testimonial from a California Doctor - When a family member has Stage 4 Prostate Cancer and is told there is "no treatment" |
| 74 | 2026 | 改善 | IVERMECTIN and FENBENDAZOLE Testimonials - 53 year old CT man with Stage 4 Prostate Cancer reports after 5 months - 99% drop in PSA, 50% tumor shrinkage |
| 75 | 2026 | — | IVERMECTIN and FENBENDAZOLE and IV MISTLETOE (Viscum album L) Testimonial - 56 year old UK man with Prostate Cancer reports after 3 months - surgery and radiation cancelled!! |
| 76 | 2026 | 改善 | IVERMECTIN and MEBENDAZOLE Testimonial - 60 year old North Carolina man with early stage Prostate Cancer reports after 3 months: PSA drop 12.5 to 3.6! |
| 77 | 2026 | 改善 | IVERMECTIN and MEBENDAZOLE Testimonial - 68 year old US Airforce Airman with Prostate Cancer reports after 12 months: tumor shrinking, PSA falling! |
| 78 | 2026 | 寛解 | IVERMECTIN and MEBENDAZOLE Testimonial - 70s year old Florida Doctor with Stage 3 Prostate Cancer reports an unexpected and unusual benefit after 10 months! Colon polyps disappear! |
| 79 | 2026 | — | IVERMECTIN, FENBENDAZOLE Testimonial - 66 year old Ontario man with Stage 4 Prostate Cancer reports after 10 months |
| 80 | 2026 | 改善 | IVERMECTIN, FENBENDAZOLE and CBD Testimonial - 72 year old New Jersey man with Stage 3 Prostate Cancer reports after 8 months (caught their Oncologist lying in reports on Ivermectin!) PSA 6.1 to 1.25 |
| 81 | 2026 | — | IVERMECTIN, FENBENDAZOLE and MEBENDAZOLE Testimonial - 80 year old man in SAUDI ARABIA with Stage 4 Prostate Cancer metastatic to bones reports after 3 months: incredible response! |
| 82 | 2026 | — | IVERMECTIN, FENBENDAZOLE, CBD Oil Testimonial - 60s year old California man with suspected Prostate Cancer (1.3cm) reports after 3 months - No Cancer on biopsy!! |
| 83 | 2026 | — | IVERMECTIN, FENBENDAZOLE, CBD Oil Testimonial - 66 year old Utah man, Senior Vice President with new Prostate Cancer reports after 5 months - incredible response! |
| 84 | 2026 | 改善 | IVERMECTIN, FENBENDAZOLE, CBD Oil, Phellinus Linteus (Mesima) Testimonial - 56 yo Illinois man with Prostate Cancer, Gleason 6 on "active surveillance" reports after 3 months: PSA drops 8.9 to 5.9 |
| 85 | 2026 | — | IVERMECTIN, FENBENDAZOLE, MCP, CBD Oil Testimonial - 56 year old Ohio man with Prostate Cancer reports after 5 months |
| 86 | 2026 | 改善 | IVERMECTIN, FENBENDAZOLE, MCP, CBD Testimonial - 49 year old Illinois man with Stage 4 Prostate Cancer reports after 6 months: PSA dropped 127 to 0.44 |
| 87 | 2026 | 改善 | IVERMECTIN, FENBENDAZOLE, MCP, CBD Testimonial - 62 year old Switzerland man with Prostate Cancer Gleason 6, PSA 9.27 reports after 3.5 months: PSA dropped 9.27 to 4.88! |
| 88 | 2026 | 改善 | IVERMECTIN, FENBENDAZOLE, MCP, CBD Testimonial - 63 year old OHIO Man with Stage 4 Prostate cancer - reports after 6 months - tumors shrinking!! Chemo avoided! |
| 89 | 2026 | — | IVERMECTIN, FENBENDAZOLE, MCP, CBD Testimonial - 65 year old Florida man with Stage 4 Prostate Cancer reports after 6 months |
| 90 | 2026 | — | IVERMECTIN, FENBENDAZOLE, MCP, CBD Testimonial - 65 year old Illinois man with Stage 4 Prostate Cancer reports after 16 months |
| 91 | 2026 | 改善 | IVERMECTIN, FENBENDAZOLE, MCP, CBD Testimonial - 65 year old Illinois man with Stage 4 Prostate Cancer to bones reports after 8 months: PSA 477 to 1.03 |
| 92 | 2026 | 寛解 | IVERMECTIN, FENBENDAZOLE, MCP, CBD Testimonial - 68 year old Brazil man with Stage 4 Prostate Cancer to bones reports after 10 months: PSA 7.43 to 0.006 (remission) |
| 93 | 2026 | — | IVERMECTIN, FENBENDAZOLE, MCP, CBD Testimonial - 69 year old Texas man with Prostate Cancer Gleason 9 reports after 6 months |
| 94 | 2026 | — | IVERMECTIN, FENBENDAZOLE, MCP, CBD Testimonial - 70 year old Iowa man with Prostate Cancer reports after 4 months: |

| # | 年 | 結果 | タイトル（原文） |
|---|---|---|---|
| 95 | 2026 | 寛解 | IVERMECTIN, FENBENDAZOLE, MCP, CBD Testimonial - 71 year old Wyoming Man with Prostate Cancer reports after 3 months: 1.2cm Prostate lesion PI-RADS4 disappeared, PSA 3.0 to 1.5! |
| 96 | 2026 | — | IVERMECTIN, FENBENDAZOLE, MEBENDAZOLE Testimonial - 64 year old man from SPAIN with Stage 4 Prostate Cancer reports after 9 months |
| 97 | 2026 | 改善 | IVERMECTIN, FENBENDAZOLE, MEBENDAZOLE, MCP, CBD Testimonial - 50 year old QLD Australian man with Prostate Cancer Gleason 7 reports after 11 months: tumor shrinking! |
| 98 | 2026 | — | LIVE TESTIMONIAL: Update from Rob Carson (Prostate Cancer, Ivermectin, Mebendazole, etc) |

## 脳腫瘍 (81)

| # | 年 | 結果 | タイトル（原文） |
|---|---|---|---|
| 1 | 2024 | 改善 | IVERMECTIN & FENBENDAZOLE Testimonial - taking care of man's best friend - shrinking a dog's brain tumor and curing epileptic crises |
| 2 | 2024 | 改善 | IVERMECTIN, FENBENDAZOLE and LACTOFERRIN Testimonial - (SPAIN) 70s year old Stage 4 Breast Cancer patient with bone and brain metastases sees dramatic improvements in Quality of Life |
| 3 | 2025 | — | IVERMECTIN and FENBENDAZOLE Testimonial - 41 year old Canadian man with Grade 3 Oligodendroglioma Brain Cancer opts out of chemo & radiation - doing extremely well! |
| 4 | 2025 | 改善 | IVERMECTIN and FENBENDAZOLE Testimonial - 61 year old Kentucky woman with Oliogodendroglioma (Grade 2) reports brain tumor shrinkage after 5 months! |
| 5 | 2025 | — | IVERMECTIN and FENBENDAZOLE Testimonial - 67 year old New York woman with Stage 4 NSCLC Lung Cancer metastatic to lymph nodes, brain, adrenals reports after 5 months |
| 6 | 2025 | 改善 | IVERMECTIN and FENBENDAZOLE Testimonial - 69 year old WA woman was diagnosed with 2 types of Stage 4 Lung Cancer (NSCLC & Neuroendocrine Large Cell) metastatic to brain. Improved in only 2 months! |
| 7 | 2025 | 寛解 | IVERMECTIN and FENBENDAZOLE Testimonial - 79 year old Canadian woman with Stage 4 Diffuse Large B-Cell Lymphoma recurrence in the brain with 2 months to live, now cancer free! |
| 8 | 2025 | — | IVERMECTIN and FENBENDAZOLE Testimonial - Boxer Dog with High Grade Glioma has a result the surgeons have never seen! |
| 9 | 2025 | — | IVERMECTIN and FENBENDAZOLE Testimonial - Stage 4 Lung Cancer patient in India with metastases to brain, liver and bones, sees dramatic recovery including "complete resolution" of liver & bone mets! |
| 10 | 2025 | — | IVERMECTIN and MEBENDAZOLE (and Dr.Thomas Seyfried) Testimonial - 50 year old woman with Glioblastoma shares her story after given 7 months to live - 16 months later, 4 MRIs, NO RECURRENCE |
| 11 | 2025 | 改善 | IVERMECTIN and MEBENDAZOLE Testimonial - 15 year old Canadian boy with high grade GLIOMA after 2 Pfizer COVID-19 mRNA Vaccines, reports after 2 months - up to 70% tumor shrinkage!! |
| 12 | 2025 | 改善 | IVERMECTIN and MEBENDAZOLE Testimonial - 26 year old UK woman with Stage 4 Breast Cancer Triple Negative with brain metastases responds incredibly well after 4 weeks (shrinking lung mets & brain mets) |
| 13 | 2025 | — | IVERMECTIN and MEBENDAZOLE Testimonial - 33 year old Australian woman with Stage 4 Breast cancer to Brain metastases has almost complete resolution after 3 months |
| 14 | 2025 | — | IVERMECTIN and MEBENDAZOLE Testimonial - 35 year old Canadian woman with Grade 4 ASTROCYTOMA reports after 7 months. No recurrence! |
| 15 | 2025 | 改善 | IVERMECTIN and MEBENDAZOLE Testimonial - 36 year old California woman with multifocal Grade 4 Astrocytoma is now improving after 2 months! |
| 16 | 2025 | 改善 | IVERMECTIN and MEBENDAZOLE Testimonial - 51 year old Toronto man with Glioblastoma reports after 6 months - has tumor shrinkage that baffles Oncologists! |
| 17 | 2025 | — | IVERMECTIN and MEBENDAZOLE Testimonial - 52 year old Canadian woman with Stage 4 Breast Cancer to metastases to the brain reports after 3 months |
| 18 | 2025 | 改善 | IVERMECTIN and MEBENDAZOLE Testimonial - 55 year old New Jersey woman who developed GLIOBLASTOMA after 2 Pfizer Vaccines reports after 3 months - 46% tumor shrinkage!! |
| 19 | 2025 | — | IVERMECTIN and MEBENDAZOLE Testimonial - 57 year old Florida man with Glioblastoma Brain Tumor gives incredible report after 3 months! |
| 20 | 2025 | — | IVERMECTIN and MEBENDAZOLE Testimonial - 57 year old Quebec woman diagnosed with Glioblastoma in Dec.2024, reports after 8 months |
| 21 | 2025 | — | IVERMECTIN and MEBENDAZOLE Testimonial - 59 year old New York woman with High Grade GLIOMA has excellent results after 4 months! |

| # | 年 | 結果 | タイトル（原文） |
|---|---|---|---|
| 22 | 2025 | 改善 | IVERMECTIN and MEBENDAZOLE Testimonial - 61 year old Ontario woman with Stage 4 Breast Cancer Triple Negative metastatic to Brain reports after 5 months - all tumors are shrinking! |
| 23 | 2025 | 改善 | IVERMECTIN and MEBENDAZOLE Testimonial - 64 year old Canadian woman with Stage 4 NSCLC Lung Cancer with Brain metastases has incredible response (up to 90% brain lesion shrinkage)! |
| 24 | 2025 | — | IVERMECTIN and MEBENDAZOLE Testimonial - 66 year old Ontario man with Glioblastoma (unmethylated) reports after 5 months - no recurrence |
| 25 | 2025 | — | IVERMECTIN and MEBENDAZOLE Testimonial - 69 year old Kentucky man with Glioblastoma reports after being on Protocol for 12 months |
| 26 | 2025 | — | IVERMECTIN and MEBENDAZOLE Testimonial - 7 year old boy in Siberia, Russia, with Cervicomedullary Ganglioglioma reports after 3 months |
| 27 | 2025 | 改善 | IVERMECTIN and MEBENDAZOLE Testimonial - 70 year old California woman with Stage 4 NSCLC Lung Cancer with brain mets reports after 2 months: 74% tumor volume shrinkage (no chemo) |
| 28 | 2025 | 改善 | IVERMECTIN and MEBENDAZOLE Testimonial - 72 year old woman in Egypt with Stage 4 Breast Cancer and Lung Cancer metastatic to the brain has up to 96% tumor volume reduction |
| 29 | 2025 | — | IVERMECTIN and MEBENDAZOLE Testimonial - 74 year old Canadian man with Glioblastoma gives an exciting update after 3 months! |
| 30 | 2025 | 改善 | IVERMECTIN and MEBENDAZOLE Testimonial - 75 year old man in INDIA with Stage 4 Small Cell Lung Cancer and multiple Brain metastases reports after 5 months - brain tumor volume shrinkage up to 86%!! |
| 31 | 2025 | — | IVERMECTIN and MEBENDAZOLE Testimonial - 76 year old San Francisco woman with Stage 4 Mullerian Carcinoma (Ovarian) with brain metastases reports after 3 months |
| 32 | 2025 | — | IVERMECTIN and MEBENDAZOLE Testimonial - 77 year old Canadian woman with Stage 4 NSCLC Lung Cancer to brain reports after 6 months - Oncologist shocked! |
| 33 | 2025 | — | IVERMECTIN and MEBENDAZOLE and DMSO Testimonial - 34 year old Pennsylvania woman with Stage 4 Breast Cancer metastatic to brain, lung, liver, spine, has incredible results after 3 months! |
| 34 | 2025 | 改善 | IVERMECTIN, FENBENDAZOLE and MEBENDAZOLE Testimonial - 57 year old Airline Pilot diagnosed with Stage 4 Lung Cancer with brain metastases which shrunk dramatically after 2.5 months! |
| 35 | 2025 | — | IVERMECTIN, FENBENDAZOLE and MEBENDAZOLE Testimonial - 59 year old Pennsylvania woman with Stage 4 Lung Ca metastatic to nodes, bones, brain reports after 8 months - doctors shocked!! |
| 36 | 2025 | — | IVERMECTIN, MEBENDAZOLE and CBD Oil Testimonial - 54 year old Kentucky man with Glioblastoma reports after 5 months |
| 37 | 2025 | 改善 | IVERMECTIN, MEBENDAZOLE and FENBENDAZOLE Testimonial - 12 year old New York boy with ASTROCYTOMA reports after 6 months - 40% tumor shrinkage! |
| 38 | 2025 | 改善 | IVERMECTIN, MEBENDAZOLE and FENBENDAZOLE Testimonial - 5 year old boy from SWITZERLAND with a brain tumor (Diffuse Intrinsic Pontine Glioma, or DIPG) reports after 4 months with tumor shrinkage! |
| 39 | 2025 | — | IVERMECTIN, MEBENDAZOLE, FEBENDZOLE, CBD Oil Testimonial - 62 year old New Jersey woman with Stage 4 Small Cell Lung Cancer metastatic to brain reports a miraculous CT results less than 2 months in |
| 40 | 2025 | 寛解 | IVERMECTIN, MEBENDAZOLE, FENBENDAZOLE Testimonial - 47 year old man in TURKEY with Glioblastoma reports after 9 months - clean scans!! I got an invitation to Turkey! |
| 41 | 2025 | 寛解 | PEDIATRIC IVERMECTIN and MEBENDAZOLE TESTIMONIAL - 7 year old British Columbia girl with 8cm Chondrosarcoma Brain Cancer reports after 4 months - in remission |
| 42 | 2026 | — | BREAKING NEWS: IVERMECTIN and MEBENDAZOLE Testimonial - 17 year old Canadian boy with Diffuse Intrinsic Pontine Glioma (DIPG) SAVED FROM HOSPICE!!! |
| 43 | 2026 | — | BREAKING NEWS: IVERMECTIN and MEBENDAZOLE Testimonial - 9 year old boy in COLOMBIA with MEDULLOBLASTOMA in Cerebellum reports after 3 months: Brain tumor cleared completely!! |
| 44 | 2026 | 寛解 | FENBENDAZOLE, ALBENDAZOLE Testimonial - 65 year old BULGARIAN man with Stage 4 Small Cell Lung Cancer reports after 2 months: Tumor shrinks from 10cm to 2cm, brain mets gone!! |
| 45 | 2026 | 改善 | IVERMECTIN (with DMSO), FENBENDAZOLE and MEBENDAZOLE Testimonial - 69 year old woman in SCOTLAND with a Glioblastoma IDH1 wildtype reports after 6 months: Tumor shrinking!! |
| 46 | 2026 | — | IVERMECTIN and FENBENDAZOLE Testimonial - 59 year old California man with Stage 4 Lung Cancer metastatic to brain reports after 7 months |
| 47 | 2026 | 安定 | IVERMECTIN and FENBENDAZOLE Testimonial - 72 year old TEXAS woman with Stage 4 NSCLC Lung Cancer with brain metastases reports after 6 months: stable and doing well! |
| 48 | 2026 | — | IVERMECTIN and FENBENDAZOLE Testimonial - 78 year old Ohio man with Stage 4 Prostate Cancer metastatic to Brain reports after 8 months |

| # | 年 | 結果 | タイトル（原文） |
|---|---|---|---|
| 49 | 2026 | 安定 | IVERMECTIN and MEBENDAZOLE Testimonial - 11 year old UK girl with GLIOMA reports after 14 months: No growth! |
| 50 | 2026 | 安定 | IVERMECTIN and MEBENDAZOLE Testimonial - 24 year old NEW ZEALAND Man with Astrocytoma Grade 3 reports after 10 months: No growth!! |
| 51 | 2026 | — | IVERMECTIN and MEBENDAZOLE Testimonial - 30 year old Canadian woman with rare Brain Sarcoma reports after 3 months: clear scan! |
| 52 | 2026 | — | IVERMECTIN and MEBENDAZOLE Testimonial - 35 year old Canadian woman with 6cm Glioblastoma brain tumor reports after 10 months: No regrowth!! |
| 53 | 2026 | — | IVERMECTIN and MEBENDAZOLE Testimonial - 41 year old Utah woman with Glioblastoma IDH-wildtype reports after 6 months |
| 54 | 2026 | 安定 | IVERMECTIN and MEBENDAZOLE Testimonial - 47 year old California woman with Anaplastic XANTHOASTROCYTOMA Grade 3 Reports after 11 months - No growth! |
| 55 | 2026 | — | IVERMECTIN and MEBENDAZOLE Testimonial - 50 year old INDIANA Man with Glioblastoma reports after 10 months: No residual disease, No recurrence |
| 56 | 2026 | 改善 | IVERMECTIN and MEBENDAZOLE Testimonial - 51 year old Canadian man with Glioblastoma reports after 12 months - tumor continues to shrink on NO CHEMO! |
| 57 | 2026 | — | IVERMECTIN and MEBENDAZOLE Testimonial - 55 year old Canadian man with Oligodendroglioma Anaplastic Grade 3 IDH-1 reports after 8 months - Stabilized for the first time!! |
| 58 | 2026 | 安定 | IVERMECTIN and MEBENDAZOLE Testimonial - 60 year old OHIO woman with Glioblastoma IDH Wild Type reports after 16 months - STABLE! |
| 59 | 2026 | 安定 | IVERMECTIN and MEBENDAZOLE Testimonial - 61 year old California woman with Glioblastoma reports after 10 months: Stable |
| 60 | 2026 | 改善 | IVERMECTIN and MEBENDAZOLE Testimonial - 61 year old Kentucky woman with Oligodendroglioma 7.6cm Brain Tumor reports after 11 months: Brain Tumor shrinking! |
| 61 | 2026 | 改善 | IVERMECTIN and MEBENDAZOLE Testimonial - 65 year old woman from Chennai, INDIA living in California with Stage 4 Breast Ca TNBC metastatic to brain, reports after 3 months - all tumors shrinking! |
| 62 | 2026 | 改善 | IVERMECTIN and MEBENDAZOLE Testimonial - 69 year old OHIO woman with Stage 4 Lung cancer and brain metastases reports after 6 months: brain tumors shrinking! |
| 63 | 2026 | 安定 | IVERMECTIN and MEBENDAZOLE Testimonial - 71 year old COLORADO Woman with GLIOBLASTOMA reports after 6 months: no growth, no recurrence! No chemo needed!! |
| 64 | 2026 | — | IVERMECTIN and MEBENDAZOLE Testimonial - 80 year old New York man with Glioblastoma reports after 4 months |
| 65 | 2026 | — | IVERMECTIN and MEBENDAZOLE Testimonial - 9 year old boy from COLOMBIA with Medulloblastoma (Cerebellar) reports after 3 months: clean Brain MRI! |
| 66 | 2026 | — | IVERMECTIN, FENBENDAZOLE and MEBENDAZOLE Testimonial - 62 year old Michigan man with Stage 4 Melanoma with extensive metastases (including brain) reports after 3 months: complete metabolic response!! |
| 67 | 2026 | 寛解 | IVERMECTIN, FENBENDAZOLE and MEBENDAZOLE Testimonial - 72 year old Florida woman with Stage 4 NSCLC Lung Cancer metastatic to the brain reports after 8 months: Brain mets gone! |
| 68 | 2026 | 改善 | IVERMECTIN, FENBENDAZOLE, MEBENDAZOLE Testimonial - 52 year old Illinois man with Stage 4 NSCLC Lung Cancer metastatic to bones, brain reports after 2 months: CEA dropped 719 to 18!! |
| 69 | 2026 | 寛解 | IVERMECTIN, FENBENDAZOLE, MEBENDAZOLE Testimonial - 75 year old man in India with Stage 4 NSCLC Lung Cancer metastatic to brain, reports after 9 months: No evidence of Disease! |
| 70 | 2026 | 改善 | IVERMECTIN, FENBENDAZOLE, MEBENDAZOLE, CBD Testimonial - 52 year old Illinois man with Stage 4 Lung Cancer metastatic to brain and bones reports after 6 months: incredible improvement! |
| 71 | 2026 | 安定 | IVERMECTIN, MEBENDAZOLE and CBD Oil Testimonial - 55 year old Canadian man with Anaplastic Oligodendroglioma told to go on palliative care, reports after 14 months: tumor stopped growing! |
| 72 | 2026 | — | IVERMECTIN, MEBENDAZOLE and CBD Testimonial - 71 year old TEXAS man with Glioblastoma (methylated) reports after 6 months: clear scans |
| 73 | 2026 | 改善 | IVERMECTIN, MEBENDAZOLE and FENBENDAZOLE Testimonial - 12 year old New York boy with Glioma reports after 15 months: Improving on MRI!! |
| 74 | 2026 | 安定 | IVERMECTIN, MEBENDAZOLE and FENBENDAZOLE Testimonial - 31 year old man in POLAND with ASTROCYTOMA Anaplastic Grade 3 - reports after 3 months: STABLE!! |
| 75 | 2026 | — | IVERMECTIN, MEBENDAZOLE and FENBENDAZOLE Testimonial - 61 year old Washington woman with Stage 4 Breast Cancer metastatic to the brain, reports after 6 months |

| # | 年 | 結果 | タイトル（原文） |
|---|---|---|---|
| 76 | 2026 | 改善 | IVERMECTIN, MEBENDAZOLE, CBD Oil Testimonial - 34 year old South Carolina man with GLIOBLASTOMA IDH-Wildtype reports after 3 months: Tumor shrinking! |
| 77 | 2026 | — | IVERMECTIN, MEBENDAZOLE, CBD, MCP Testimonial - 72 year old TEXAS Woman with Stage 4 Breast Cancer metastatic to brain reports after 11 months |
| 78 | 2026 | 安定 | IVERMECTIN, MEBENDAZOLE, NICLOSAMIDE Testimonial - 67 year old Czech man in FRANCE with Oligodendroglioma reports after 6 months: Stable tumor, seizures have stopped! |
| 79 | 2026 | — | IVERMECTIN, MEBENDAZOLE, NITAZOXANIDE Testimonial - 55 year old Canadian man with Glioblastoma reports after 4 months |
| 80 | 2026 | — | Pediatric IVERMECTIN and MEBENDAZOLE Testimonial - 7 year old Australian girl with Ependymoma reports after 5 months: no recurrence or progression! |
| 81 | 2026 | — | SERRAPEPTASE - 20 short Testimonials - cleared up skin tags, scars, varicose veins, plaque, brain fog, headaches (migraines)... |

## 大腸がん (77)

| # | 年 | 結果 | タイトル（原文） |
|---|---|---|---|
| 1 | 2024 | 寛解 | IVERMECTIN & FENBENDAZOLE Testimonial in Stage 4 Colorectal Cancer with liver metastases patient in his 60s - dropping CEA and chemo side effects disappear completely! |
| 2 | 2024 | — | IVERMECTIN Testimonial - Stage 3 Rectal Cancer responds incredibly to lower dose of Ivermectin! 90% drop in CEA after Oncologist said "don't take Ivermectin" and patient did the opposite |
| 3 | 2024 | — | IVERMECTIN and FENBENDAZOLE - Stage 4 Colorectal Cancer Testimonial - how quickly can we see results? |
| 4 | 2024 | — | IVERMECTIN and FENBENDAZOLE Testimonial - 60s year old Stage 4 Colon Cancer patient with liver metastases sees 90% drop in Mean Tumor Molecules on Signatera test in 3 months! |
| 5 | 2024 | 改善 | IVERMECTIN and FENBENDAZOLE Testimonial - 84 year old Colon Cancer patient from Argentina "essentially on his deathbed" sees significant improvement with low doses |
| 6 | 2025 | — | FENBENDAZOLE and CBD Testimonial - 40 year old British man with terminal Stage 4 Colon Cancer made it into mainstream media |
| 7 | 2025 | — | IVERMECTIN and FENBENDAZOLE Testimonial - 27 year old College Athlete with Stage 4 Colon Cancer to liver after COVID-19 mRNA Vaccines, has excellent response! |
| 8 | 2025 | 改善 | IVERMECTIN and FENBENDAZOLE Testimonial - 27 year old USA College Athlete with Stage 4 Colon Cancer metastatic to liver, has 99% drop in CEA and up to 86% shrinkage of liver metastases after 3 months! |
| 9 | 2025 | 寛解 | IVERMECTIN and FENBENDAZOLE Testimonial - 34 year old Slovenian man with Stage 4 Colon Cancer metastatic to the liver has almost complete response after 4 months! |
| 10 | 2025 | 改善 | IVERMECTIN and FENBENDAZOLE Testimonial - 34 year old man from Slovenia with Stage 4 Colon Cancer reports after 3 months: CEA 679 to 10, up to 50% tumor shrinkage after starting! |
| 11 | 2025 | — | IVERMECTIN and FENBENDAZOLE Testimonial - 47 year old Washington woman with Stage 4 Appendix Goblet Cell Cancer reports after 4 months |
| 12 | 2025 | 改善 | IVERMECTIN and FENBENDAZOLE Testimonial - 49 year old NC woman with Stage 4 Colorectal Cancer metastatic to liver responds after 2 months, liver metastases shrink 84%! |
| 13 | 2025 | 寛解 | IVERMECTIN and FENBENDAZOLE Testimonial - 49 year old South Carolina woman with Stage 4 Colorectal cancer metastatic to liver reports after 5 months, tumors almost completely gone |
| 14 | 2025 | 改善 | IVERMECTIN and FENBENDAZOLE Testimonial - 49 year old woman from Slovakia with Stage 3 Rectal Cancer sees improvement in 2 months and is eligible for surgery |
| 15 | 2025 | 改善 | IVERMECTIN and FENBENDAZOLE Testimonial - 51 year old California man with Stage 4 Colon Cancer metastatic to peritoneum has 89% tumor shrinkage! |
| 16 | 2025 | — | IVERMECTIN and FENBENDAZOLE Testimonial - 51 year old UK man with Stage 4 Colon Cancer metastatic to peritoneum has amazing results after 2.5 months |
| 17 | 2025 | — | IVERMECTIN and FENBENDAZOLE Testimonial - 52 year old Colorado patient with Stage 4 Colorectal cancer almost completely clears his cancer. Oncologist said there was only 1% chance of this outcome! |
| 18 | 2025 | — | IVERMECTIN and FENBENDAZOLE Testimonial - 55 year old Toronto patient with Stage 4 Rectal Cancer metastatic to peritoneum reports after 2.5 months |
| 19 | 2025 | — | IVERMECTIN and FENBENDAZOLE Testimonial - 57 year old Florida man with Stage 4 Rectal Cancer to liver (post 2 Pfizer COVID-19 Vaccines) reports after 5 months: 100% resolution of liver metastases |

| # | 年 | 結果 | タイトル（原文） |
|---|---|---|---|
| 20 | 2025 | — | IVERMECTIN and FENBENDAZOLE Testimonial - 59 year old Canadian woman with Stage 4 Colon Cancer metastatic to liver, lymph nodes, reports after 1.5 months |
| 21 | 2025 | — | IVERMECTIN and FENBENDAZOLE Testimonial - 60s year old patient talks about his Stage 4 Colorectal Cancer and Ivermectin/Fenbendazole Journey, and the shock his surgeon expressed... |
| 22 | 2025 | — | IVERMECTIN and FENBENDAZOLE Testimonial - 62 year old Connecticut man with Stage 4 Colon Cancer Signet Ring reports after 3 months |
| 23 | 2025 | 寛解 | IVERMECTIN and FENBENDAZOLE Testimonial - 62 year old USA man with Stage 4 Colorectal Cancer has recurrence after 6 years in remission, has fantastic results on Protocol + Radiation (no chemo) |
| 24 | 2025 | — | IVERMECTIN and FENBENDAZOLE Testimonial - 64 year old man from Yerevan, ARMENIA with Stage 4 Rectal cancer and 14cm liver mets has incredible response after 3 weeks. Oncologist shocked! |
| 25 | 2025 | — | IVERMECTIN and FENBENDAZOLE Testimonial - 70 year old Canadian man with Stage 3 rectal cancer, update after 7 months |
| 26 | 2025 | 寛解 | IVERMECTIN and FENBENDAZOLE Testimonial - 77 year old woman with Stage 4 Anorectal Neuroendocrine Small Cell Cancer Carcinoma with liver and bone metastases becomes Cancer Free after 5 months! |
| 27 | 2025 | — | IVERMECTIN and FENBENDAZOLE Testimonial - Stage 4 Rectal Cancer (small cell Neuroendocrine) with metastases to the liver and bones has a dramatic response to therapy. |
| 28 | 2025 | — | IVERMECTIN and MEBENDAZOLE Testimonial - 36 year old mother with Stage 3C Colon Cancer, 10cm tumor and then recurrence in multiple lymph nodes, achieves negative PET scan after 3 months! |
| 29 | 2025 | — | IVERMECTIN and MEBENDAZOLE Testimonial - 39 year old Texas woman with Stage 4 Colon Cancer metastatic to liver has amazing results after 4 months! |
| 30 | 2025 | — | IVERMECTIN and MEBENDAZOLE Testimonial - 48 year old Philippine man (husband of a physician) with Stage 4 Appendiceal Adenocarcinoma has dramatic results after 2 months! |
| 31 | 2025 | 寛解 | IVERMECTIN and MEBENDAZOLE Testimonial - 57 year old FLORIDA man with Stage 4 Colorectal Cancer metastatic to the liver was told it was inoperable and incurable - 10 months later he is CANCER FREE! |
| 32 | 2025 | 改善 | IVERMECTIN and MEBENDAZOLE Testimonial - 57 year old man with Stage 4 Colorectal Cancer sees dramatic improvement in 3 months! CEA drops from 96 to 3.3, liver metastasis shrinks 88% |
| 33 | 2025 | 寛解 | IVERMECTIN and MEBENDAZOLE Testimonial - 58 year old man with Stage 4 Colon Cancer was failing chemo. Went on Ivermectin & Mebendazole and almost 100% cancer gone after just 4 months! |
| 34 | 2025 | — | IVERMECTIN and MEBENDAZOLE Testimonial - 61 year old FLORIDA man with Stage 4 Primary Appendix Cancer reports after 6 months |
| 35 | 2025 | 改善 | IVERMECTIN and MEBENDAZOLE Testimonial - 61 year old Florida man with Stage 4 Appendix Cancer has an incredible response after only 2 months! 68% tumor volume reduction |
| 36 | 2025 | — | IVERMECTIN and MEBENDAZOLE Testimonial - 63 year old Canadian Man with Stage 4 Neuroendocrine Cancer of small bowel has great response after 1 month! |
| 37 | 2025 | 寛解 | IVERMECTIN and MEBENDAZOLE Testimonial - 64 year old woman with Stage 3B Colon Cancer did not want chemo, and was declared "Cancer Free" 3 months later! |
| 38 | 2025 | 改善 | IVERMECTIN and MEBENDAZOLE Testimonial - 69 year old man from Peru with Stage 4 Melanoma (Anorectal) reports after 4 months - dramatic improvement in quality of life! |
| 39 | 2025 | — | IVERMECTIN and MEBENDAZOLE Testimonial - 79 year old Michigan man with Stage 4 Colon Cancer metastatic to peritoneum has a great response after only 2 months! |
| 40 | 2025 | 寛解 | IVERMECTIN, FENBENDAZOLE and METHYLENE BLUE Testimonial - Stage 4 Colon and Gastric Cancer patient with 12-19 months to live, is now Cancer Free! |
| 41 | 2025 | 寛解 | IVERMECTIN, FENBENDAZOLE and PRAZIQUANTEL Testimonial - Colon Cancer patient from Guatemala had aggressive recurrence - refused surgery & chemo and went for a horse paste - now Cancer Free! |
| 42 | 2025 | — | IVERMECTIN, FENBENDAZOLE, GRAVIOLA Testimonial - Man with Stage 4 Colon Cancer and 6 months to live has a dramatic turnaround after 1.5 years! |
| 43 | 2026 | — | IVERMECTIN Testimonial: 63 year old American woman takes Ivermectin for 3 years: large Colorectal polyps clear up completely! |
| 44 | 2026 | 寛解 | IVERMECTIN and FENBENDAZOLE Testimonial - 34 year old SLOVENIA man with Stage 4 Colon Cancer gives update after 6 months!! Oncologist shocked - near complete response, from a liver FULL of Cancer! |
| 45 | 2026 | 改善 | IVERMECTIN and FENBENDAZOLE Testimonial - 37 year old FRENCH man with Stage 4 Rectal Cancer reports after 1 month - 50% tumor shrinkage!! |
| 46 | 2026 | 改善 | IVERMECTIN and FENBENDAZOLE Testimonial - 42 year old New York man with Colorectal cancer reports after 9 months: shrinking tumors |

| # | 年 | 結果 | タイトル（原文） |
|---|---|---|---|
| 47 | 2026 | 寛解 | IVERMECTIN and FENBENDAZOLE Testimonial - 42 year old woman in ARGENTINA with Stage 4 Rectal Adenocarcinoma reports after 8 months: in REMISSION! |
| 48 | 2026 | 寛解 | IVERMECTIN and FENBENDAZOLE Testimonial - 55 year old Canadian man with Stage 3 Rectal Cancer reports after 6 months: 6.7cm Rectal Tumor GONE |
| 49 | 2026 | 改善 | IVERMECTIN and FENBENDAZOLE Testimonial - 55 year old TEXAS man with Stage 4 Neuroendocrine Cancer of the Small Bowel reports after 3 months: normalized cancer markers in bloodwork |
| 50 | 2026 | — | IVERMECTIN and FENBENDAZOLE Testimonial - 60 year old North Carolina man with Stage 4 Rectal Adenoca metastatic to liver reports after 4 months |
| 51 | 2026 | 寛解 | IVERMECTIN and FENBENDAZOLE Testimonial - 63 year old California man with Stage 4 Rectal Cancer and 6cm tumor reports after 3 months: incredible response! 6cm tumor gone... |
| 52 | 2026 | — | IVERMECTIN and FENBENDAZOLE Testimonial - 65 year old Washington man with Stage 2 Rectal Cancer responds after 6 months - became eligible for surgery, which was a success! |
| 53 | 2026 | 寛解 | IVERMECTIN and FENBENDAZOLE Testimonial - 66 year old American woman with Stage 4 Rectal Neuroendocrine Cancer reports after 3 months - IN REMISSION! |
| 54 | 2026 | — | IVERMECTIN and FENBENDAZOLE Testimonial - 69 year old Ohio woman with Colorectal Cancer reports after 9 months - surgery was a success! |
| 55 | 2026 | 寛解 | IVERMECTIN and FENBENDAZOLE Testimonial - 70 year old Canadian man with Stage 3 Rectal Cancer reports after 14 months: CANCER FREE!!! |
| 56 | 2026 | 寛解 | IVERMECTIN and FENBENDAZOLE Testimonial - 78 year old AUSTRALIAN woman with Stage 4 Colon Cancer reports after 6 months: Remission |
| 57 | 2026 | — | IVERMECTIN and MEBENDAZOLE Testimonial - 48 year old South Carolina man with Stage 4 Colorectal Cancer reports after 3 months - NO evidence of active metabolic disease |
| 58 | 2026 | 改善 | IVERMECTIN and MEBENDAZOLE Testimonial - 49 year old Florida woman with Stage 4 Colon Cancer metastatic to liver and lymph nodes reports after 4 months: Tumors shrunk up to 70% and going for surgery! |
| 59 | 2026 | 改善 | IVERMECTIN and MEBENDAZOLE Testimonial - 51 year old Colorado man with Stage 3C Colon Cancer Reports after 7 months: lymph nodes shrinking |
| 60 | 2026 | 寛解 | IVERMECTIN and MEBENDAZOLE Testimonial - 57 year old CANADIAN man with Stage 3 Colon Cancer reports after 6 months: Cancer Free |
| 61 | 2026 | 寛解 | IVERMECTIN and MEBENDAZOLE Testimonial - 57 year old Ontario woman with Stage 4 Colon Cancer metastatic to liver reports after 6 months: CANCER FREE!! |
| 62 | 2026 | — | IVERMECTIN and MEBENDAZOLE Testimonial - 59 year old man in Scotland with Colon Cancer reports after 12 months |
| 63 | 2026 | 寛解 | IVERMECTIN and MEBENDAZOLE Testimonial - 62 year old AUSTRALIA woman with Rectal Cancer reports after 8 months: Cancer Free! |
| 64 | 2026 | 寛解 | IVERMECTIN and MEBENDAZOLE Testimonial - 65 year old Canadian man with Colon and Rectal Cancers reports after 7 months: Cancer Free! |
| 65 | 2026 | — | IVERMECTIN and MEBENDAZOLE Testimonial - 65 year old Canadian woman with Early Stage Colon Cancer reports after 3 months |
| 66 | 2026 | 寛解 | IVERMECTIN and MEBENDAZOLE Testimonial - 72 year old Utah woman with Stage 4 Colon Cancer reports after 3 months - Cancer Free! |
| 67 | 2026 | 寛解 | IVERMECTIN and MEBENDAZOLE Testimonial - 82 year old Tennessee man with Stage 4 Rectal Cancer is given 6 months to live - 6 months later he is CANCER FREE!! |
| 68 | 2026 | 改善 | IVERMECTIN, FENBENDAZOLE and CHLORINE DIOXIDE Testimonial - 66 year old Ontario woman with Stage 4 Colon Cancer metastatic to liver reports after 6 months - liver metastases shrinking! |
| 69 | 2026 | — | IVERMECTIN, FENBENDAZOLE and MEBENDAZOLE Testimonial - 49 year old Texas man with Stage 4 Colon Cancer reports after 9 months |
| 70 | 2026 | — | IVERMECTIN, FENBENDAZOLE and MEBENDAZOLE Testimonial - 60 year old California woman with Stage 4 Appendix ca to peritoneum, reports after 15 months |
| 71 | 2026 | 改善 | IVERMECTIN, FENBENDAZOLE and MEBENDAZOLE Testimonial - 77 year old California woman with Stage 4 Appendix Neuroendocrine cancer reports after 3 months of no conventional Oncology - tumor shrunk 85%! |
| 72 | 2026 | 改善 | IVERMECTIN, FENBENDAZOLE, CBD Oil, Modified Citrus Pectin Testimonial - 56 year old Pennsylvania man with Stage 4 Colorectal Cancer reports after 6 months: metastases shrinking, Signatera falling |
| 73 | 2026 | 改善 | IVERMECTIN, FENBENDAZOLE, CBD, MCP Testimonial: 58 year old Canadian woman with Stage 4 Colon Cancer and liver metastases reports after 10 months: tumors shrinking! |

| # | 年 | 結果 | タイトル（原文） |
|---|---|---|---|
| 74 | 2026 | 寛解 | IVERMECTIN, FENBENDAZOLE, MCP, CBD Testimonial - 46 year old American Man in South Korea with Stage 4 Rectal Adenocarcinoma reports after 12 months: Cancer Free! |
| 75 | 2026 | 寛解 | IVERMECTIN, FENBENDAZOLE, MCP, CBD Testimonial - 63 year old Pennsylvania man with Colon Cancer reports after 10 months - CANCER FREE |
| 76 | 2026 | — | IVERMECTIN, FENBENDAZOLE, MCP, CBD Testimonial - 79 year old Arizona woman with Stage 4 Colon Cancer reports after 13 months! |
| 77 | 2026 | 改善 | IVERMECTIN, MEBENDAZOLE, FENBENDAZOLE Testimonial - 40 year old OHIO man with Stage 4 Colon Cancer with Peritoneal Metastases reports after 5 months: metastases are shrinking! |

## 膵臓がん (61)

| # | 年 | 結果 | タイトル（原文） |
|---|---|---|---|
| 1 | 2024 | — | IVERMECTIN and FENBENDAZOLE Testimonial - 40s year old man with Stage 4 Pancreatic Cancer post 2x Pfizer mRNA Vaccines, sees 91% drop in CA19-9 in 2 months! |
| 2 | 2024 | — | IVERMECTIN and FENBENDAZOLE Testimonial - 50s man with Stage 3 Pancreatic Cancer - incredible response to therapy after 8 weeks - 75% drop in CA19-9 |
| 3 | 2024 | 改善 | IVERMECTIN and FENBENDAZOLE Testimonial - Pancreatic Cancer - CA19-9 drops 1349 to 450 in less than 2 months - loving daughter outsmarts Oncologist! |
| 4 | 2025 | 改善 | FENBENDAZOLE and MEBENDAZOLE Testimonial - 77 year old Stage 4 Pancreatic Cancer patient sees 99.9% drop in CA19-9 levels and shrinkage of tumors by 70 to 87%! |
| 5 | 2025 | 改善 | IVERMECTIN and FENBEDAZOLE Testimonial - 46 year old USA man with Stage 4 Pancreatic Cancer sees dramatic improvement after 2 months! |
| 6 | 2025 | — | IVERMECTIN and FENBENDAZOLE Testimonial - 52 year old man with inoperable Stage 3 Pancreatic Cancer has interesting response! |
| 7 | 2025 | — | IVERMECTIN and FENBENDAZOLE Testimonial - 53 year old Pennsylvania man with Stage 4 Pancreatic Cancer reports no evidence of cancer after 6 months!! His Oncologists were not happy with his success! |
| 8 | 2025 | — | IVERMECTIN and FENBENDAZOLE Testimonial - 53 year old man with Stage 4 Pancreatic Cancer reports back after first 3 weeks... |
| 9 | 2025 | 改善 | IVERMECTIN and FENBENDAZOLE Testimonial - 54 year old man from FRANCE with Stage 4 Pancreatic Cancer to liver: on chemo tumors shrunk 17%, but after 1 month of IVM/FBZ+chemo, tumors shrunk up to 93%!! |
| 10 | 2025 | — | IVERMECTIN and FENBENDAZOLE Testimonial - 57 year old California man with Stage 2 Pancreatic Cancer (history of two Moderna mRNA vaccines) has excellent response after only 2 months! |
| 11 | 2025 | 改善 | IVERMECTIN and FENBENDAZOLE Testimonial - 57 year old California man with Stage 2 Pancreatic Cancer has incredible response to 4 months of therapy |
| 12 | 2025 | — | IVERMECTIN and FENBENDAZOLE Testimonial - 57 year old South Korean man with Stage 4 Pancreatic Cancer metastatic to the liver reports after one month |
| 13 | 2025 | 改善 | IVERMECTIN and FENBENDAZOLE Testimonial - 57 year old man with Stage 4 Pancreatic Cancer sees 87% drop in CA19.9 from 10951 to 1438! |
| 14 | 2025 | — | IVERMECTIN and FENBENDAZOLE Testimonial - 60 year old Arizona man with Stage 4 Pancreatic Cancer reports after 4 months |
| 15 | 2025 | 改善 | IVERMECTIN and FENBENDAZOLE Testimonial - 63 year old woman in Philippines with Stage 4 Pancreatic Cancer sees 80% tumor shrinkage after 1 month! |
| 16 | 2025 | — | IVERMECTIN and FENBENDAZOLE Testimonial - 64 year old Ontario man with Stage 4 Pancreatic Cancer to liver has incredible response after 2 months, CA19-9 down 93% |
| 17 | 2025 | 改善 | IVERMECTIN and FENBENDAZOLE Testimonial - 66 year old Netherlands Man with Stage 4 Pancreatic Cancer with a solitary liver metastasis. In 4 months, it shrunk by 99.7%! Shocking story! |
| 18 | 2025 | 寛解 | IVERMECTIN and FENBENDAZOLE Testimonial - 67 year old Maryland woman was diagnosed with a Pancreatic Cancer 2.3cm, failed 3 months of chemo with Stage 4 spread to the liver. She is now Cancer Free! |
| 19 | 2025 | 改善 | IVERMECTIN and FENBENDAZOLE Testimonial - 68 year old man from Jordan with Stage 4 Pancreatic Cancer metastatic to the liver, reports after 3 months, all tumors are shrinking... |
| 20 | 2025 | — | IVERMECTIN and FENBENDAZOLE Testimonial - 69 year old New York man with Stage 4 Pancreatic Cancer and CA19-9 14934 reports after 2 months |
| 21 | 2025 | 改善 | IVERMECTIN and FENBENDAZOLE Testimonial - 71 year old Florida man with an Early Stage Pancreatic Adenocarcinoma reports 60% tumor shrinkage after 3 months! |

| # | 年 | 結果 | タイトル（原文） |
|---|---|---|---|
| 22 | 2025 | — | IVERMECTIN and FENBENDAZOLE Testimonial - 78 year old California man with poorly differentiated Stage 4 Neuroendocrine Pancreatic Cancer had a dramatic response after 3 months! |
| 23 | 2025 | 寛解 | IVERMECTIN and FENBENDAZOLE Testimonial - 78 year old Nebraska man with Stage 3 Pancreatic cancer reports after 10 months - Cancer Free! |
| 24 | 2025 | 寛解 | IVERMECTIN and FENBENDAZOLE Testimonial - Stage 4 Pancreatic Cancer patient offered euthanasia (MAID) becomes cancer free a few months later! |
| 25 | 2025 | 改善 | IVERMECTIN and FENBENDAZOLE Testimonial - Stage 4 Pancreatic Cancer post Moderna mRNA Vaccines - 46 year old USA patient improves dramatically after only 2 months! All tumors and metastases shrink! |
| 26 | 2025 | 改善 | IVERMECTIN and MEBENDAZOLE Testimonial - 66 year old man with Stage 4 Inoperable Pancreatic Cancer on 3rd line chemo and growing pancreatic mass - gets cancer under control with tumor shrinkage! |
| 27 | 2025 | — | IVERMECTIN and MEBENDAZOLE Testimonial - 67 year old Minnesota man with Stage 4 Pancreatic Cancer reports after 5 months |
| 28 | 2025 | 寛解 | IVERMECTIN, FENBENDAZOLE, CBD Oil Testimonial - 66 year old Netherlands man with Stage 4 Pancreatic Cancer updates us after 11 months! In Remission!! |
| 29 | 2025 | 改善 | IVERMECTIN, FENBENDAZOLE, CBD Oil Testimonial - 69 year old South Korean woman in FLORIDA with Stage 4 Pancreatic Cancer reports after 4 months - CA19-9 drops 5937 to 26, PET scan completely cleared! |
| 30 | 2025 | — | IVERMECTIN, FENBENDAZOLE, CBD, MCP Testimonial - 65 year old Manchester, ENGLAND man with Stage 4 Pancreatic Cancer reports after 3 months - almost complete resolution of liver metastases! |
| 31 | 2025 | — | IVERMECTIN, FENBENDAZOLE, Modified Citrus Pectin, CBD Oil Testimonial - 62 year old California man with Stage 4 Pancreatic Cancer recurrence turns things around after 7 months... |
| 32 | 2025 | — | MEBENDAZOLE Testimonial - 67 year old Michigan woman with Stage 4 Pancreatic Cancer post Whipple reports after 2 months |
| 33 | 2026 | 改善 | FENBENDAZOLE, MEBENDAZOLE, METFORMIN, LOVASTATIN, BERBERINE Testimonial - 77 year old man with Stage 4 Pancreatic Cancer sees 99.95% drop in CA19-9 and tumor shrinkage after 12 months! |
| 34 | 2026 | 寛解 | IVERMECTIN and FENBENDAZOLE TESTIMONIAL - 68 year old man from the MIDDLE EAST with Stage 4 Pancreatic Cancer reports after 8 months: IN REMISSION!! |
| 35 | 2026 | 改善 | IVERMECTIN and FENBENDAZOLE Testimonial - 43 year old Quebec, Canada woman with Stage 4 Pancreatic Cancer reports after 7 months - Tumor markers fall 60-75% but Pancreatic tumor not shrinking ?! |
| 36 | 2026 | 寛解 | IVERMECTIN and FENBENDAZOLE Testimonial - 53 year old Pennsylvania man with Stage 4 Pancreatic Cancer reports after 12 months: CANCER FREE!! |
| 37 | 2026 | 改善 | IVERMECTIN and FENBENDAZOLE Testimonial - 56 year old Canadian man with Stage 4 Pancreatic Cancer reports after 6 months: dramatic tumor shrinkage! |
| 38 | 2026 | 安定 | IVERMECTIN and FENBENDAZOLE Testimonial - 59 year old Ohio woman with Stage 4 Neuroendocrine Pancreatic Cancer metastatic to liver reports after 4 months: stable! |
| 39 | 2026 | 改善 | IVERMECTIN and FENBENDAZOLE Testimonial - 62 year old Australian man with Stage 4 Pancreatic Cancer to liver reports after 3 months: improving...No chemo...Oncologist amazed by results! |
| 40 | 2026 | 寛解 | IVERMECTIN and FENBENDAZOLE Testimonial - 63 year old Ontario woman diagnosed with Stage 4 Pancreatic Cancer reports after 2 months: Cancer Free! |
| 41 | 2026 | 改善 | IVERMECTIN and FENBENDAZOLE Testimonial - 64 year old Illinois woman with Inoperable Pancreatic Cancer reports after 3 months - tumor shrinks and is now operable!! |
| 42 | 2026 | 改善 | IVERMECTIN and FENBENDAZOLE Testimonial - 65 year old GEORGIA man with Stage 4 Pancreatic Cancer reports after 3 months: tumor shrinkage! |
| 43 | 2026 | 改善 | IVERMECTIN and FENBENDAZOLE Testimonial - 67 year old ONTARIO woman with Stage 4 Pancreatic Cancer reports after 6 months: CA19-9 drops 97000 to 187... |
| 44 | 2026 | 改善 | IVERMECTIN and FENBENDAZOLE Testimonial - 68 year old Kentucky woman with new Pancreatic Cancer reports after 4 months - Oncologists told her, her tumor wouldn't shrink, it shrunk 82%! |
| 45 | 2026 | — | IVERMECTIN and FENBENDAZOLE Testimonial - 70 year old Manitoba man with Stage 4 Pancreatic Cancer reports after 7 months: Oncologists shocked! |
| 46 | 2026 | 改善 | IVERMECTIN and FENBENDAZOLE Testimonial - 71 year old Canadian man with Stage 4 Pancreatic Cancer reports after 3 months: CA19 drops 522 to 36, liver mets shrinking!! |
| 47 | 2026 | 改善 | IVERMECTIN and FENBENDAZOLE Testimonial - 71 year old man with Stage 4 Neuroendocrine Cancer of Pancreas metastatic to liver, reports after 7 months: tumors shrinking! |
| 48 | 2026 | 改善 | IVERMECTIN and FENBENDAZOLE Testimonial - 71 year old woman in SLOVAKIA with Stage 4 Pancreatic Cancer reports after 6 months: tumors shrinking!! |

| # | 年 | 結果 | タイトル（原文） |
|---|---|---|---|
| 49 | 2026 | 改善 | IVERMECTIN and FENBENDAZOLE Testimonial - 75 year old California woman with Stage 2 Pancreatic Cancer reports after 10 months: CA19-9 normalized, Pancreatic mass shrunk! The sooner the better... |
| 50 | 2026 | — | IVERMECTIN and FENBENDAZOLE Testimonial - 75 year old California woman with Stage 3 Pancreatic Cancer reports after 11 months |
| 51 | 2026 | 安定 | IVERMECTIN and FENBENDAZOLE Testimonial - 89 year old Maryland woman with Pancreatic Adenocarcinoma reports after 9 months: Stable Disease while mainstream Oncology fumbles! |
| 52 | 2026 | 寛解 | IVERMECTIN and MEBENDAZOLE Testimonial - 38 year old TEXAS woman with Stage 4 Pancreatic Adenocarcinoma (G2) reports after 2 months - all metastases are shrinking or gone!! |
| 53 | 2026 | — | IVERMECTIN and MEBENDAZOLE Testimonial - 67 year old Minnesota woman with Pancreatic Cancer reports after 16 months |
| 54 | 2026 | 改善 | IVERMECTIN, FENBENDAZOLE and MEBENDAZOLE Testimonial - 77 year old Canadian woman with Stage 4 Pancreatic Cancer was given 2 months to live, doing well and improving 2 years later!! |
| 55 | 2026 | 寛解 | IVERMECTIN, FENBENDAZOLE, HBOT Testimonial - 70 year old NEW ZEALAND man with Stage 4 Pancreatic Cancer given 2-3 months to live, reports after 1 year - NED! No chemo, radiation or Oncology. |
| 56 | 2026 | — | IVERMECTIN, FENBENDAZOLE, MCP, CBD Testimonial - 61 year old Tennessee man with Pancreatic Cancer and 6cm tumor reports after 6 months |
| 57 | 2026 | 改善 | IVERMECTIN, FENBENDAZOLE, MCP, CBD Testimonial - 67 year old California man with Stage 4 Pancreatic Cancer reports after 3 months: CA19-9 from 35000 to 8000 in a difficult case |
| 58 | 2026 | 寛解 | IVERMECTIN, FENBENDAZOLE, MCP, CBD Testimonial - 75 year old woman with Pancreatic Cancer reports after 1 year: CA19-9 from 19000 to 26, Pancreatic tumor gone! |
| 59 | 2026 | 寛解 | IVERMECTIN, FENBENDAZOLE, MEBENDAZOLE Testimonial - 43 year old Argentina woman from Quebec with Pancreatic Cancer 5cm unresectable mass reports after 11 months: Cancer Free!! |
| 60 | 2026 | 改善 | IVERMECTIN, FENBENDAZOLE, MEBENDAZOLE Testimonial - 75 year old man in ROMANIA with Stage 4 Pancreatic Cancer reports after 4 months: 92% tumor shrinkage, 95% CA19 drop! |
| 61 | 2026 | — | IVERMECTIN, FENBENDAZOLE, MEBENDAZOLE, HBOT Testimonial - 69 year old man in Punjab INDIA with Stage 4 Pancreatic Cancer metastatic to brain reports after 3 months |

## 卵巣がん (35)

| # | 年 | 結果 | タイトル（原文） |
|---|---|---|---|
| 1 | 2024 | 寛解 | IVERMECTIN & FENBEDAZOLE Testimonial - 40s year old Mayo Clinic Stage 4 Ovarian Cancer patient declared "Cancer Free" after 2 months |
| 2 | 2024 | — | IVERMECTIN & MEBENDAZOLE Testimonial: Stage 3A Ovarian Adenocarcinoma - CA125 cancer marker drop by 30% in just 3 weeks of high dose regimen |
| 3 | 2024 | — | IVERMECTIN and VITILIGO Testimonial - an interesting reaction while undergoing Ivermectin treatment for Ovarian Cancer |
| 4 | 2025 | 寛解 | IVERMECTIN Testimonial - Stage 4 Ovarian Cancer patient becomes Cancer Free after 3 months (Testimonial posted on MWD) |
| 5 | 2025 | 寛解 | IVERMECTIN and FENBENDAZOLE Testimonial - 54 year old woman from Victoria, AUSTRALIA with Stage 4 Ovarian Cancer reports after 7 months - almost in remission! |
| 6 | 2025 | 改善 | IVERMECTIN and FENBENDAZOLE Testimonial - 60s year old Stage 4 Ovarian Cancer who failed chemo, saved from the brink with CA125 dropping from 237 down to 12! |
| 7 | 2025 | 改善 | IVERMECTIN and FENBENDAZOLE Testimonial - 63 year old Maryland woman with Stage 2 Fallopian Tube Cancer reports after 1 year! |
| 8 | 2025 | 寛解 | IVERMECTIN and FENBENDAZOLE Testimonial - 63 year old woman (USA) with Stage 2 Fallopian Tube Cancer becomes cancer free - Oncologist: "in his whole career he has never seen anything like it" |
| 9 | 2025 | 寛解 | IVERMECTIN and FENBENDAZOLE Testimonial - 67 year old WA woman diagnosed with Stage 4 Ovarian Cancer almost cancer free after 2 months! |
| 10 | 2025 | — | IVERMECTIN and FENBENDAZOLE Testimonial - 70 year old Georgia woman was diagnosed with Stage 1 Ovarian Cancer (Endometriod) reports after 3 months |
| 11 | 2025 | — | IVERMECTIN and MEBENDAZOLE Testimonial - 50 year old woman in ENGLAND with newly diagnosed Stage 4 Ovarian Cancer reports after 4 months - is now a surgical candidate! |
| 12 | 2025 | 改善 | IVERMECTIN and MEBENDAZOLE Testimonial - 54 year old UK woman with Stage 3C Ovarian Cancer has CA125 drop from 7200 to 30 after 2 months. And will have less complicated surgery due to tumor shrinkage! |
| 13 | 2025 | — | IVERMECTIN and MEBENDAZOLE Testimonial - 57 year old Canadian retired ICU nurse with Stage 3C Ovarian Cancer reports after 4 months |

| # | 年 | 結果 | タイトル（原文） |
|---|---|---|---|
| 14 | 2025 | — | IVERMECTIN and MEBENDAZOLE Testimonial - 60s year old woman from Boston with Stage 4 Ovarian Cancer reports after 3 months |
| 15 | 2025 | — | IVERMECTIN and MEBENDAZOLE Testimonial - 62 year old California woman with BRCA2 mutation had Stage 4 Ovarian Cancer recurrence to the peritoneum, reports after 5 months |
| 16 | 2025 | — | IVERMECTIN and MEBENDAZOLE Testimonial - 63 year old woman with Stage 3 Ovarian Cancer and rapidly progressing, sees dramatic 76% drop in CA125 Cancer marker in less than 3 months! |
| 17 | 2025 | 寛解 | IVERMECTIN and MEBENDAZOLE Testimonial - 63 year old woman with Stage 4 Ovarian Cancer metastatic to peritoneum sees CA125 drop from 2138 to 357, most cancer gone on PET! |
| 18 | 2025 | — | IVERMECTIN and MEBENDAZOLE Testimonial - 66 year old Idaho woman with Stage 4 Ovarian Cancer, failing conventional Oncology after 4 years - reports after 5 months |
| 19 | 2025 | 改善 | IVERMECTIN and MEBENDAZOLE Testimonial - 67 year old woman with Stage 4 Ovarian Cancer has dramatic drop in CA125 over 3 months and lymph node metastasis shrinks by 84%! |
| 20 | 2025 | — | IVERMECTIN and MEBENDAZOLE Testimonials - OVARIAN CANCER - Two Stage 4 Ovarian Cancer Cases doing incredibly well on Ivermectin and Mebendazole! |
| 21 | 2025 | 寛解 | IVERMECTIN, MEBENDAZOLE, Vitamin B17, Graviola (Soursop) Testimonial - 79 year old woman in France with Stage 4 Ovarian Cancer achieves an impossible remission in 2 months! |
| 22 | 2025 | 改善 | Ivermectin and Mebendazole Testimonial - 63 year old woman from France with Stage 4 Ovarian cancer has excellent response, CA125 from 165 to 32 and improved PET/CT scan |
| 23 | 2026 | — | IVERMECTIN and MEBENDAZOLE Testimonial - 50 year old UK woman with Stage 4 Ovarian Cancer reports after 1 year |
| 24 | 2026 | — | IVERMECTIN and MEBENDAZOLE Testimonial - 55 year old woman in ALBANIA with Stage 4 Ovarian Cancer Reports after 1 week - is it possible? |
| 25 | 2026 | 改善 | IVERMECTIN and MEBENDAZOLE Testimonial - 61 year old Michigan woman with Stage 4 Ovarian Cancer High Grade Serous reports after 2 months - ascites resolved, peritoneal carcinomatosis shrinking! |
| 26 | 2026 | 寛解 | IVERMECTIN and MEBENDAZOLE Testimonial - 64 year old Illinois woman with Stage 3C Ovarian Cancer reports after 12 months: NED! |
| 27 | 2026 | 寛解 | IVERMECTIN and MEBENDAZOLE Testimonial - 65 year old Australian woman with Stage 4 Ovarian Cancer reports after 4 months: Cancer Free!! |
| 28 | 2026 | 寛解 | IVERMECTIN and MEBENDAZOLE Testimonial - 65 year old California Woman with Stage 4 Ovarian Cancer Reports after 16 months: Cancer Free! |
| 29 | 2026 | 改善 | IVERMECTIN and MEBENDAZOLE Testimonial - 65 year old Manitoba woman with Stage 4 Ovarian Cancer metastatic to mesentery reports after 6 months: tumors shrinking! |
| 30 | 2026 | — | IVERMECTIN and MEBENDAZOLE Testimonial - 65 year old woman in AUSTRALIA with Stage 4 Ovarian Cancer reports after 3 months - Inoperable Cancer becomes OPERABLE! |
| 31 | 2026 | 改善 | IVERMECTIN and MEBENDAZOLE Testimonial - 74 year old Toronto woman with Stage 4 Ovarian Cancer reports after 4 months: from Hospice to 90% tumor marker drop!! |
| 32 | 2026 | 改善 | IVERMECTIN, FENBENDAZOLE, MEBENDAZOLE Testimonial - 67 year old NEW ZEALAND woman with Stage 4 Ovarian Cancer reports after 3 months: CA125 drops for the first time!! |
| 33 | 2026 | 改善 | IVERMECTIN, MEBENDAZOLE and FENBENDAZOLE Testimonial - 49 year old woman in IRELAND with Stage 4 Ovarian Cancer reports after 6 months - doing much better than Oncologists expected! |
| 34 | 2026 | 寛解 | IVERMECTIN, MEBENDAZOLE and FENBENDAZOLE Testimonial - 67 year old Illinois woman with Stage 4 Ovarian Cancer reports after 6 months: Cancer Free!! |
| 35 | 2026 | 改善 | IVERMECTIN, MEBENDAZOLE, FENBENDAZOLE, CBD Testimonial - 71 year old woman in Puerto Rico with Stage 4 Ovarian Cancer reports after 6 months: significant improvement! |

## 皮膚がん（メラノーマ等） (23)

| # | 年 | 結果 | タイトル（原文） |
|---|---|---|---|
| 1 | 2024 | 寛解 | FENBENDAZOLE PASTE Testimonial - SKIN CANCER Basal Cell Carcinoma on right cheek disappears after two months!! Canadian patient takes matters into his own hands and wins! |
| 2 | 2024 | 寛解 | FENBENDAZOLE Testimonial in Stage 4 Melanoma Cancer patient - didn't listen to Oncologist's advice to stop Fenben, and is now cancer free |
| 3 | 2024 | 改善 | IVERMECTIN & FENBENDAZOLE & Topical Ivermectin Testimonial - 70s year old US patient with Squamous Cell Carcinoma of Tongue seeing improvement - mainstream doctors coming on board! |

| # | 年 | 結果 | タイトル（原文） |
|---|---|---|---|
| 4 | 2024 | — | IVERMECTIN and CHLORINE DIOXIDE Testimonial - Alberta Health Services almost killed her daughter with Remdesivir - now, sick again, she recovered without risking AHS hospitals |
| 5 | 2025 | — | CANINE CANCER - IVERMECTIN and FENBENDAZOLE Testimonial - 8 year old Golden Retriever with aggressive oral squamous cell carcinoma |
| 6 | 2025 | — | FENBENDAZOLE Paste and IVERMECTIN Paste Topical Testimonials - Basal Cell Carcinomas, benign moles and other skin lesions - Two testimonials |
| 7 | 2025 | — | IVERMECTIN Paste and FENBENDAZOLE Testimonial - Man with Head and Neck Squamous Cell Carcinoma gets to "No active disease" |
| 8 | 2025 | 寛解 | IVERMECTIN and FENBENDAZOLE Testimonial - 60s year old Squamous Cell Carcinoma Patient at base of tongue - My 1st Ivermectin Clinic Cancer Patient is Cancer Free after 6 months! |
| 9 | 2025 | 寛解 | IVERMECTIN and FENBENDAZOLE Testimonial - 81 year old woman living in Shanghai, CHINA with Stage 4 Melanoma, reports after 3 months! Most cancer is gone. |
| 10 | 2025 | 寛解 | IVERMECTIN and FENBENDAZOLE Testimonial - Australian Man with Stage 4 Malignant Melanoma with metastases to clavicle, aorta, abdomen and leg gets to "Cancer Free" after 12 months! |
| 11 | 2025 | — | IVERMECTIN and FENBENDAZOLE Testimonial - Two dogs with Cancer - Herding Dog with Melanoma, Golden Retriever with "too many tumors to count" - both doing great! |
| 12 | 2025 | 寛解 | IVERMECTIN and FENBENDAZOLE Testimonial - Wife with Stage 4 Melanoma - now Cancer Free after 45 days with high dose Ivermectin! |
| 13 | 2025 | 改善 | IVERMECTIN and MEBENDAZOLE Testimonial - 59 year old Michigan woman with Skin Cancer (SCC and BCC) sees major improvements after 4 months |
| 14 | 2025 | 寛解 | IVERMECTIN and MEBENDAZOLE Testimonial - 63 year old Florida Man with Stage 3 SCC Tongue Cancer (HPV+) metastatic to lymph nodes has complete response after 3 months! |
| 15 | 2025 | — | IVERMECTIN and MEBENDAZOLE Testimonial - 67 year old woman from Zimbabwe with Stage 4 H&N SCC of Oropharynx has excellent response after less than 3 months! |
| 16 | 2025 | — | IVERMECTIN, MEBENDAZOLE and FENBENDAZOLE Testimonial - 46 year old Oklahoma man with Squamous Cell Carcinoma of Base of Tongue combines it with Proton Radiation - they have never seen such a case |
| 17 | 2025 | — | Topical CBD Oil Testimonial - A pensioner with a painful scaly skin lesion on the left ear (Squamous Cell Carcinoma vs Chondrodermatitis Nodularis) cleared it after 1 month of using topical CBD Oil! |
| 18 | 2026 | — | IVERMECTIN and MEBENDAZOLE Testimonial - 58 year old HONG KONG Man with Stage 4 Head and Neck SCC of Hypopharynx reports after 3 months: almost complete resolution!! |
| 19 | 2026 | 寛解 | IVERMECTIN and MEBENDAZOLE Testimonial - 69 year old CALIFORNIA man with Head and Neck SCC Cancer of Oropharynx, 6.1cm tumor mass reports after 6 months: Cancer Free!! |
| 20 | 2026 | 寛解 | IVERMECTIN and MEBENDAZOLE and Topical Ivermectin Testimonial - 66 year old Texas nurse with Basal Cell Carcinoma at the nose/cheek junction reports after 4 months - cancer free! |
| 21 | 2026 | 寛解 | IVERMECTIN, FENBENDAZOLE and MEBENDAZOLE Testimonial - 74 year old California woman with Stage 3 Anal SCC reports after 8 months: Cancer Free! |
| 22 | 2026 | 寛解 | IVERMECTIN, FENBENDAZOLE, CBD Testimonial - 68 year old Hawaii man with Stage 4 Melanoma reports after 12 months: Cancer Free!! |
| 23 | 2026 | — | IVERMECTIN, MEBENDAZOLE, and FENBENDAZOLE Testimonial - 76 year old woman in FRANCE with Anal SCC reports after 6 months - French Oncologist surprised and confused! |

## 子宮・子宮頸がん (19)

| # | 年 | 結果 | タイトル（原文） |
|---|---|---|---|
| 1 | 2024 | 改善 | IVERMECTIN & FENBENDAZOLE Testimonial - 50s year old Stage 4 Cervical Cancer patient - CA125 drops 46% in 2 months on high dose protocol! |
| 2 | 2025 | — | IVERMECTIN and FENBENDAZOLE Testimonial - 65 year old woman in WALES, UK with Stage 4 Endometrial CarcinoSarcoma reports after 3 months |
| 3 | 2025 | — | IVERMECTIN and FENBENDAZOLE Testimonial - 68 year old Ontario woman with Stage 3 Endometrial Cancer awaits surgery for 2 months...the surgeon was shocked |
| 4 | 2025 | — | IVERMECTIN and FENBENDAZOLE Testimonials - ENDOMETRIAL Cancer - Four patients from Canada, USA and Germany respond |
| 5 | 2025 | — | IVERMECTIN, MEBENDAZOLE and FENBENDAZOLE Testimonial - 66 year old California woman with Stage 4 Endometrial cancer reports after 4 months. Key adjustment makes a huge difference... |

| # | 年 | 結果 | タイトル（原文） |
|---|---|---|---|
| 6 | 2026 | — | IVERMECTIN and FENBENDAZOLE Testimonial - 58 year old woman in Romania with a 7.5cm Cervical Adenocarcinoma and numerous lymph nodes reports after 8 months |
| 7 | 2026 | 寛解 | IVERMECTIN and FENBENDAZOLE Testimonial - 62 year old FLORIDA woman with Early Stage Endometrial cancer reports after 6 months - Cancer Free! |
| 8 | 2026 | 寛解 | IVERMECTIN and FENBENDAZOLE Testimonial - 62 year old Florida woman with aggressive Endometrial Cancer (Dedifferentiated) reports after 7 months: Cancer Free! |
| 9 | 2026 | — | IVERMECTIN and FENBENDAZOLE Testimonial - 68 year old Louisiana woman with Stage 3 Endometrial Cancer operated, reports after 3 months, residual disease eliminated with no chemo! |
| 10 | 2026 | 寛解 | IVERMECTIN and FENBENDAZOLE Testimonial - 72 year old Kansas woman with Stage 3A Endometroid Adenocarcinoma reports after 18 months: Still NED! |
| 11 | 2026 | 改善 | IVERMECTIN and FENBENDAZOLE Testimonial - 74 year old Canadian woman with a 7cm Endometrial Cancer reports after 15 months: tumors shrunk 78% and remained stable! |
| 12 | 2026 | 改善 | IVERMECTIN and MEBENDAZOLE Testimonial - 30 year old Canadian woman with Stage 4 Cervical Cancer reports after 4 months - Tumor shrinkage!! |
| 13 | 2026 | 改善 | IVERMECTIN and MEBENDAZOLE Testimonial - 48 year old Texas woman with Stage 2 Cervical Cancer (6cm tumor) reports after 5 months (had radiation but no chemo): significant tumor shrinkage! |
| 14 | 2026 | 改善 | IVERMECTIN and MEBENDAZOLE Testimonial - 62 year old Canadian woman with Stage 4 Endometrial Cancer reports after 3 months: tumors shrinking! |
| 15 | 2026 | 寛解 | IVERMECTIN and MEBENDAZOLE Testimonial - 73 year old Indiana woman with Stage 4 Cervical Cancer who failed KEYTRUDA, reports after 4 months - CANCER FREE!! |
| 16 | 2026 | — | IVERMECTIN, FENBENDAZOLE and MEBENDAZOLE Testimonial - 47 year old woman in Brazil with Stage 4 Uterine Cancer reports after 3 months |
| 17 | 2026 | 改善 | IVERMECTIN, FENBENDAZOLE and MEBENDAZOLE Testimonial - 65 year old Illinois woman with Stage 4 Endometrial Cancer (post Moderna) failed Chemo - then did repurposed drugs only and tumors are shrinking! |
| 18 | 2026 | 改善 | IVERMECTIN, FENBENDAZOLE and MEBENDAZOLE Testimonial - 68 year old Canadian woman with Stage 4 Endometrial Cancer metastatic to peritoneum reports after 5 months with shrinking tumors |
| 19 | 2026 | 改善 | IVERMECTIN, MEBENDAZOLE and FENBENDAZOLE Testimonial - 35 year old INDIANA woman with Stage 3C Cervical Cancer reports after 4 months - tumor shrunk 5.3cm to 1.5cm!! |

## 胃・食道がん (19)

| # | 年 | 結果 | タイトル（原文） |
|---|---|---|---|
| 1 | 2024 | 改善 | IVERMECTIN and FENBENDAZOLE Testimonial - 60s year old California man with Stage 2 Gastric Cancer improves significantly on PET/CT after 2 months! (no chemo, no immunotherapy, no radiation) |
| 2 | 2025 | 寛解 | IVERMECTIN and FENBENDAZOLE Testimonial - 37 year old Tasmania, AUSTRALIA man with Esophageal Cancer becomes cancer free after only 2 months! |
| 3 | 2025 | — | IVERMECTIN and FENBENDAZOLE Testimonial - 47 year old Australian woman with Stage 4 Gastric Cancer has almost complete resolution of metastases after 2 months |
| 4 | 2025 | 改善 | IVERMECTIN and FENBENDAZOLE Testimonial - 55 year old Stage 4 Gastric Cancer patient with metastases to bones sees dramatic improvement! 99% drop in CA19-9 and CEA! |
| 5 | 2025 | 寛解 | IVERMECTIN and MEBENDAZOLE Testimonial - 22 year old Canadian man with Stage 4 Esophageal Cancer (history of 2 Pfizer vaccines) achieves remission after 5 months!! |
| 6 | 2025 | — | IVERMECTIN and MEBENDAZOLE Testimonial - 72 year old Dallas, Texas woman with Stage 4 Gastric Cancer outlives her Oncologist's life expectancy prediction |
| 7 | 2025 | — | IVERMECTIN, FENBENDAZOLE, CBD Oil Testimonial - 68 year old Virginia woman with Stage 4 Gastric Cancer shocks Oncologist and Cancer Surgeon after 5 months - no evidence of cancer on PET |
| 8 | 2025 | 寛解 | IVERMECTIN, MEBENDAZOLE and CBD Oil Testimonial - 63 year old British Columbia man with Esophageal Cancer and growing metastatic lymph nodes reports after 6 months - cancer free |
| 9 | 2025 | 寛解 | IVERMECTIN, MEBENDAZOLE, CBD Oil Testimonial - 22 year old Canadian young man with Stage 4 Esophageal Cancer (history of 2 Pfizer COVID-19 Vaccines 2021) - goes into complete remission after 5 months |
| 10 | 2025 | 寛解 | IVERMECTIN, MEBENDAZOLE, CBD Oil, MCP Testimonial - 57 yo UK man with Esophageal Cancer was told he is not a surgical candidate. 4 months later, his tumor shrunk 2/3, he had surgery & is Cancer Free!! |
| 11 | 2026 | — | IVERMECTIN and FENBENDAZOLE Testimonial - 43 year old Canadian man with Stage 4 Gastric Cancer reports after 4 months |

| # | 年 | 結果 | タイトル（原文） |
|---|---|---|---|
| 12 | 2026 | 寛解 | IVERMECTIN and FENBENDAZOLE Testimonial - 53 year old Ontario man with Stage 4 Gastric Cancer 10cm tumor reports after 10 months: almost Cancer Free!! |
| 13 | 2026 | 寛解 | IVERMECTIN and FENBENDAZOLE Testimonial - 54 year old AUSTRALIAN man with Stage 4 Gastro-Esophageal Cancer reports after 3 months - from "6-18 months to live" to "Cancer Free" |
| 14 | 2026 | — | IVERMECTIN and FENBENDAZOLE Testimonial - 67 year old Italian man with Stage 4 GastroEsophageal Adenocarcinoma was doing so well that his Oncologists were shocked...but couldn't overcome depression |
| 15 | 2026 | 寛解 | IVERMECTIN and FENBENDAZOLE Testimonial - 71 year old Texas man with Stage 4 Esophageal Cancer reports after 4 months - Oncologist told him he was terminal, now he is Cancer Free! |
| 16 | 2026 | 寛解 | IVERMECTIN and MEBENDAZOLE Testimonial - 22 year old Canadian man with Stage 4 Esophageal Turbo Cancer (Pfizer) reports after 8 months: Cancer Free! |
| 17 | 2026 | — | IVERMECTIN and MEBENDAZOLE Testimonial - 62 year old Maryland woman with Stage 2 Gastric Cancer reports after 3 months - Johns Hopkins Oncologists don't know about their own Mebendazole patent!! |
| 18 | 2026 | — | IVERMECTIN and MEBENDAZOLE Testimonial - 67 year old FLORIDA woman with Stage 4 Gastric Cancer reports after 3 months: incredible response |
| 19 | 2026 | 安定 | IVERMECTIN and MEBENDAZOLE Testimonial - 76 year old Canadian man with GastroEsophageal Cancer reports after 12 months: STABLE!! |

## 膀胱がん (18)

| # | 年 | 結果 | タイトル（原文） |
|---|---|---|---|
| 1 | 2025 | 寛解 | IVERMECTIN and FENBENDAZOLE Testimonial - 57 year old Chicago man with Stage 4 Small Cell Carcinoma of the Bladder - cancer free after 2 months! |
| 2 | 2025 | 寛解 | IVERMECTIN and FENBENDAZOLE Testimonial - 65 year old patient from Sweden with recurrent Bladder Cancer becomes "Cancer Free" for the first time in 2.5 years! |
| 3 | 2025 | — | IVERMECTIN and FENBENDAZOLE Testimonial - 69 year old Canadian man was diagnosed with high grade Invasive Bladder Cancer |
| 4 | 2025 | 寛解 | IVERMECTIN and FENBENDAZOLE Testimonial - Bladder Cancer (Papillary Urothelial Carcinoma) - "Cancer Free for the first time since 2014" |
| 5 | 2025 | — | IVERMECTIN, FENBENDAZOLE, CBD Oil Testimonial - 61 year old Virginia man with Bladder Cancer (papillary urothelial carcinoma) reports after 6 months - two clear cystoscopies... |
| 6 | 2026 | — | IVERMECTIN and FENBENDAZOLE Testimonial - 50s year old North Carolina woman with recurrent bladder cancer reports after 8 months |
| 7 | 2026 | 寛解 | IVERMECTIN and FENBENDAZOLE Testimonial - 52 year old Russian man with Bladder Cancer failed BCG. Surgeons wanted to remove his bladder. He's now cancer free and with a bladder!! |
| 8 | 2026 | 寛解 | IVERMECTIN and FENBENDAZOLE Testimonial - 67 year old New York man with Bladder Cancer Urothelial High Grade reports after 8 months: Cancer Free |
| 9 | 2026 | 寛解 | IVERMECTIN and FENBENDAZOLE Testimonial - 67 yo New Hampshire man with Stage 4 Bladder Cancer metastatic to pelvis and chest reports after 10 months: CANCER FREE!! |
| 10 | 2026 | 寛解 | IVERMECTIN and FENBENDAZOLE Testimonial - 76 year old California man with High Grade Urothelial Bladder Cancer reports after 5 months - Cancer Free! |
| 11 | 2026 | — | IVERMECTIN and FENBENDAZOLE Testimonial - 76 year old US Army Veteran with recurrent Bladder cancers and multiple surgeries reports after 9 months with a miraculous result! |
| 12 | 2026 | 寛解 | IVERMECTIN and FENBENDAZOLE Testimonial - 77 year old AUSTRALIAN man with Bladder Cancer (TCC) reports after 4 months: Cancer Free and Bladder "preserved"! |
| 13 | 2026 | — | IVERMECTIN, FENBENDAZOLE Testimonial - 61 year old Florida man with Invasive Bladder Cancer reports after 6 months |
| 14 | 2026 | — | IVERMECTIN, FENBENDAZOLE and MEBENDAZOLE Testimonial - 82 year old California man with Neuroendocrine Bladder Cancer reports after 6 months |
| 15 | 2026 | — | IVERMECTIN, FENBENDAZOLE, Apricot seeds, Soursop Testimonial - 69 year old Maryland man with Stage 4 Bladder Cancer reports after 4 months |
| 16 | 2026 | — | IVERMECTIN, FENBENDAZOLE, CBD Oil, MCP Testimonial - 63 year old Florida man with Recurrent Bladder Cancers reports after 5 months - biopsy is negative! |
| 17 | 2026 | — | IVERMECTIN, FENBENDAZOLE, CBD, MCP Testimonial - 63 year old FLORIDA Man with recurrent Bladder Cancer since 2017 reports after 8 months: No recurrence! |

| # | 年 | 結果 | タイトル（原文） |
|---|---|---|---|
| 18 | 2026 | 寛解 | IVERMECTIN, FENBENDAZOLE, MCP, CBD Testimonial - 73 year old Florida woman with muscle invasive Bladder Cancer reports after 6 months: cancer free! |

## その他・部位不明のがん (17)

| # | 年 | 結果 | タイトル（原文） |
|---|---|---|---|
| 1 | 2024 | — | IVERMECTIN Testimonial from Italy - Dr.Andrea Stramezzi and I are working together to help terminal Cancer patients in Europe! |
| 2 | 2024 | — | IVERMECTIN and FENBENDAZOLE - Testimonial in a patient with Advanced Epiglottis Cancer (who was offered no treatment options) |
| 3 | 2024 | — | IVERMECTIN and FENBENDAZOLE stopping Cancer - 30 Testimonials as of August 2024 |
| 4 | 2025 | 改善 | BREAKING NEWS: My August 2024 Cancer Patients on Ivermectin, Mebendazole and Fenbendazole are starting to report back to me with test results and the testimonials are jaw dropping!! |
| 5 | 2025 | 寛解 | DMSO and IVERMECTIN PASTE Testimonial - SPINAL CANCER Disappears with New Topical Application Method |
| 6 | 2025 | — | IVERMECTIN Topical Cream Testimonial - 88 year old Alberta farmer with Ear Cancer has 4 tubes of Ivermectin paste sent to him by his son |
| 7 | 2025 | 寛解 | IVERMECTIN and FENBENDAZOLE Testimonial - 33 year old UK woman with Stage 4A Vaginal Adenocarcinoma (HPV+) reports complete remission after 5 months |
| 8 | 2025 | 寛解 | IVERMECTIN and FENBENDAZOLE Testimonials - The "I'm Cancer Free" Emails that make my day!! |
| 9 | 2026 | — | CASTOR OIL 20 Mini-Testimonials - Cancer Patients report their experiences, and non-cancer patients get rid of benign lesions, and more! |
| 10 | 2026 | — | FELINE FENBENDAZOLE and TURKEY TAIL Testimonial - 14 year old kitty Thumbelina with aggressive Mammary Cancer |
| 11 | 2026 | 改善 | IVERMECTIN and FENBENDAZOLE Testimonial - 57 year old SLOVENIA man with a rare Stage 4 PECOMA (Abdominal) reports after 3 months: Tumors shrinking!! Proper dosing matters... |
| 12 | 2026 | 寛解 | IVERMECTIN and FENBENDAZOLE Testimonial - 64 year old woman in South Carolina with Rectosigmoid Cancer reports after 12 months! Now Cancer free for 9 months! |
| 13 | 2026 | 改善 | IVERMECTIN and MEBENDAZOLE Testimonial - 11 year old South Carolina boy with a 8.2cm aggressive Chordoma reports after 4 months: major tumor shrinkage! |
| 14 | 2026 | 改善 | IVERMECTIN and MEBENDAZOLE Testimonial - 72 year old man in Wuhan CHINA with HNSCC of Epiglottis reports after 3 months: tumors shrinking! |
| 15 | 2026 | 改善 | IVERMECTIN, FENBENDAZOLE and CBD Testimonial - 35 year old California man with Thymic Carcinoma reports after 12 months: tumors shrinking! |
| 16 | 2026 | — | IVERMECTIN, FENBENDAZOLE and MEBENDAZOLE Mini-Testimonials - Messages from Cancer patients |
| 17 | 2026 | — | NEWS: WAR ON CANCER PATIENTS - Stolen and Altered Cancer Testimonials on Twitter are becoming a huge problem! |

## 肝臓・胆道がん (16)

| # | 年 | 結果 | タイトル（原文） |
|---|---|---|---|
| 1 | 2024 | — | IVERMECTIN Testimonial - Doctor Cures her terminal Stage 4 GallBladder Cancer! (report by Philippine doctor Dr.Landrito) |
| 2 | 2024 | 寛解 | IVERMECTIN and FENBENDAZOLE Testimonial - 53 year old Stage 4 Cholangiocarcinoma Cancer patient with 15cm tumor declared "Cancer Free" after reaching out to me 14 months ago!! |
| 3 | 2025 | — | FENBENDAZOLE and CHLORINE DIOXIDE Testimonial - CAT with Liver Cancer was offered euthanasia, now doing well after 2 months! |
| 4 | 2025 | — | FENBENDAZOLE and CHLORINE DIOXIDE Testimonial - CAT with a liver tumor at end of life lives! |
| 5 | 2025 | — | IVERMECTIN and FENBENDAZOLE Testimonial - 44 year old Australian Man with Hepatocellular Carcinoma (HCC) reports after 3 months |
| 6 | 2025 | — | IVERMECTIN and FENBENDAZOLE Testimonial - 48 year old TEXAS woman with Stage 4 Cholangiocarcinoma. "She lasted in Palliative Care Unit twice as long as anyone expected" |
| 7 | 2025 | — | IVERMECTIN, FENBENDAZOLE and MEBENDAZOLE Testimonial - 40s year old woman, International Athlete, was diagnosed with 11cm Cholangiocarcinoma (inoperable). Had a dramatic response after 5 months! |
| 8 | 2025 | 寛解 | IVERMECTIN, FENBENDAZOLE and MEBENDAZOLE Testimonial - FROM THE BRINK OF DEATH - Stage 4 Melanoma patient with extensive liver metastases given 2-3 days to live! Survives and most metastases are gone! |

| # | 年 | 結果 | タイトル（原文） |
|---|---|---|---|
| 9 | 2025 | 寛解 | IVERMECTIN, FENBENDAZOLE, CBD Oil Testimonial - 85 year old Toronto, Ontario man with Cholangiocarcinoma (Klatskin Tumor) reports after 4 months - goes from progressing to Complete Remission!! |
| 10 | 2026 | — | IVERMECTIN and FENBENDAZOLE Testimonial - 46 year old TEXAS man with Cholangiocarcinoma reports after 7 months |
| 11 | 2026 | 寛解 | IVERMECTIN and FENBENDAZOLE Testimonial - 60s year old TEXAS Man with Stage 3B Cholangiocarcinoma takes matters into his own hands - now Cancer Free! |
| 12 | 2026 | — | IVERMECTIN and FENBENDAZOLE Testimonial - 73 year old Canadian woman with Stage 4 Cholangiocarcinoma reports after 3 months |
| 13 | 2026 | — | IVERMECTIN and MEBENDAZOLE Testimonial - 71 year old Oregon woman with Stage 4 Cholangiocarcinoma (intrahepatic, Klatskin Tumor) reports after 16 months |
| 14 | 2026 | 改善 | IVERMECTIN and MEBENDAZOLE Testimonial - 73 year old Massachusetts man with 2 liver cancers and liver transplant candidate reports after 10 months: tumors shrinking & will get his Liver Transplant!! |
| 15 | 2026 | 改善 | IVERMECTIN and MEBENDAZOLE Testimonial - 75 year old FLORIDA man with Intrahepatic Cholangiocarcinoma reports after 3 months: 14cm tumor necrotic inside!! |
| 16 | 2026 | 改善 | IVERMECTIN, FENBENDAZOLE and MEBENDAZOLE Testimonial - 77 year old UK woman with Cholangiocarcinoma reports after 8 months: tumors shrinking, doing better than others on chemo... |

## 肉腫・骨腫瘍 (11)

| # | 年 | 結果 | タイトル（原文） |
|---|---|---|---|
| 1 | 2024 | 寛解 | IVERMECTIN & FENBENDAZOLE Testimonial - 70 year old woman with Stage 4 Spindle Cell Sarcoma gets 60% tumor shrinkage & multiple metastases disappear with low dose protocol |
| 2 | 2024 | — | IVERMECTIN and FENBENDAZOLE Testimonial - Australian Cattle Dog/Labrador with splenic hemangiosarcoma doing well 7 months after diagnosis! |
| 3 | 2025 | — | IVERMECTIN Testimonial - Osteoarthritis relief |
| 4 | 2025 | — | IVERMECTIN and FENBEDAZOLE Testimonial - 72 year old ER Physician with Osteoarthritis reports back after 3 weeks |
| 5 | 2025 | — | IVERMECTIN and FENBENDAZOLE Testimonial - 65 year old Ontario Man with Stage 4 Angiosarcoma with bone marrow infiltration reports after 5 months |
| 6 | 2026 | 改善 | CANINE CANCER - FENBENDAZOLE and IVERMECTIN Testimonial - 9 year old Rottweiler with Histiocytic Sarcoma reports after 5 months - tumors are shrinking!! |
| 7 | 2026 | — | IVERMECTIN and MEBENDAZOLE Testimonial - 15 year old California girl with Synovial Sarcoma of Left Clavicle reports after 3 months - tumor almost completely dead! |
| 8 | 2026 | 改善 | IVERMECTIN and MEBENDAZOLE Testimonial - 55 year old UK man with Stage 4 Turbo Sarcoma reports after 6 months: improving! |
| 9 | 2026 | 寛解 | IVERMECTIN and MEBENDAZOLE Testimonial - 65 year old Man in IRELAND with Spindle Cell Sarcoma of the Back reports after 9 months: Cancer Free! |
| 10 | 2026 | 寛解 | IVERMECTIN, MEBENDAZOLE, CBD Oil Testimonial - 12 year old California boy with Radiation Induced SARCOMA reports after 7 months: Cancer Free! |
| 11 | 2026 | 寛解 | PEDIATRIC IVERMECTIN and MEBENDAZOLE Testimonial - 12 year old California boy with Stage 4 SARCOMA (Radiation Induced) Reports after 3 months: Cancer Free!! |

## 腎臓がん (9)

| # | 年 | 結果 | タイトル（原文） |
|---|---|---|---|
| 1 | 2025 | 改善 | IVERMECTIN and FENBENDAZOLE Testimonial - 58 year old California CEO with Stage 4 Kidney Cancer recurrence and extensive metastatic disease shows dying tumors after 10 weeks! |
| 2 | 2025 | 寛解 | IVERMECTIN and FENBENDAZOLE Testimonial - 60s year old Florida Stage 4 Clear Cell Renal Cell Carcinoma patient with multiple recurrences - now cancer free after 3 months! |
| 3 | 2025 | 改善 | IVERMECTIN and FENBENDAZOLE Testimonial - 74 year old North Carolina woman with new Renal Cell Carcinoma (papillary) has tumor shrinkage after 4 months |
| 4 | 2025 | 改善 | IVERMECTIN and FENBENDAZOLE Testimonial - 75 year old Southern Florida man with Stage 4 Renal Cell Carcinoma sees dramatic improvement after 6 months |
| 5 | 2025 | 改善 | IVERMECTIN and MEBENDAZOLE Testimonial - 42 year old Saudi Arabian woman with Stage 4 Renal Cell Carcinoma sees improvement after 2 months! |

| # | 年 | 結果 | タイトル（原文） |
|---|---|---|---|
| 6 | 2025 | 寛解 | IVERMECTIN and MEBENDAZOLE Testimonial - 68 year old North Carolina man with Stage 4 Renal Cell Clear Cell Carcinoma - Cancer Free after 9 months! |
| 7 | 2025 | — | IVERMECTIN and MEBENDAZOLE Testimonial: 86 year old Oregon man with Stage 2 Renal Cell Carcinoma reports after 3 months |
| 8 | 2026 | 寛解 | IVERMECTIN and FENBENDAZOLE Testimonial - 72 year old California woman with Stage 4 Renal Cancer recurrence in pelvis reports after 3 months - Cancer Free! |
| 9 | 2026 | 改善 | IVERMECTIN and MEBENDAZOLE Testimonial - 82 year old Texas man with Renal Cell Carcinoma treats himself for 12 months and Kidney tumor shrinks 7.1cm to 4.0cm! |

## 甲状腺がん (6)

| # | 年 | 結果 | タイトル（原文） |
|---|---|---|---|
| 1 | 2024 | 寛解 | IVERMECTIN Testimonial - Thyroid Cancer disappears after short term high dose Ivermectin Therapy |
| 2 | 2024 | — | IVERMECTIN Testimonial in Papillary Thyroid Cancer patient from Colombia with follow-up |
| 3 | 2024 | 寛解 | IVERMECTIN Testimonial with Follicular Thyroid Cancer - sometimes less is more - when a slow growing tumor disappears with a low dose of Ivermectin alone |
| 4 | 2024 | — | IVERMECTIN and FENBENDAZOLE Testimonial - Stage 4 Follicular Thyroid Cancer patient has amazing results with combo treatment with Lenvima! |
| 5 | 2026 | 寛解 | IVERMECTIN and MEBENDAZOLE Testimonial - 52 year old California man with Papillary Thyroid Cancer recurrence reports after 7 months: metastatic lymph node gone! |
| 6 | 2026 | — | IVERMECTIN and MEBENDAZOLE Testimonial - 67 year old Ontario woman with Stage 4 Thyroid Cancer metastatic to bone reports after 7 months with a miraculous PET/CT Scan! |

## 頭頸部がん (5)

| # | 年 | 結果 | タイトル（原文） |
|---|---|---|---|
| 1 | 2025 | — | DMSO: Vaccine Injury Testimonial - could Oral DMSO treat difficult COVID-19 Vaccine injuries? And at what dose? |
| 2 | 2025 | 改善 | IVERMECTIN & FENBENDAZOLE Testimonial - 71 year old Canadian man with aggressive Stage 4 Oropharynx cancer sees dramatic tumor shrinkage |
| 3 | 2025 | — | IVERMECTIN and MEBENDAZOLE Testimonial - 86 year old man with Salivary Gland Adenocarcinoma takes a Protocol for 7 weeks and has incredible results on surgery! |
| 4 | 2026 | 寛解 | IVERMECTIN and MEBENDAZOLE Testimonial - 44 year old Florida man with Stage 3 HNSCC of Oropharynx (tonsil) reports after 6 months: no evidence of disease |
| 5 | 2026 | 寛解 | IVERMECTIN, FENBENDAZOLE, MEBENDAZOLE, NICLOSAMIDE Testimonial - 57 year old New York woman with Stage 4 Tongue Cancer reports after 8 months: 90% of cancer GONE! World's First. |

## 消化管間質腫瘍（GIST） (3)

| # | 年 | 結果 | タイトル（原文） |
|---|---|---|---|
| 1 | 2025 | 改善 | IVERMECTIN and FENBEDAZOLE Testimonial - 28cm GIST (Gastrointestinal Stromal Tumor) starts shrinking in a patient who had to go off Gleevec due to side effects, 50% drop in tumor activity! |
| 2 | 2025 | 改善 | IVERMECTIN and MEBENDAZOLE Testimonial - 74 year old Arizona Man with a 30cm GIST Tumor reports after 4 months - tumor shrinkage and central necrosis |
| 3 | 2026 | — | IVERMECTIN and FENBENDAZOLE Testimonial - 49 year old Australian man with Stage 4 GIST reports after 9 months |

## 神経内分泌腫瘍 (3)

| # | 年 | 結果 | タイトル（原文） |
|---|---|---|---|
| 1 | 2025 | 寛解 | IVERMECTIN and MEBENDAZOLE Testimonial - 56 year old retired pediatric dentist with Stage 4 Neuroendocrine Cancer Unknown Primary, is almost cancer free after 2.5 months! |
| 2 | 2025 | 寛解 | IVERMECTIN, FENBENDAZOLE and CBD Oil Testimonial - 74 year old Maryland man with Stage 4 Small Cell Neuroendocrine Carcinoma of Urethra with extensive metastases reaches full remission after 5 months! |

| # | 年 | 結果 | タイトル（原文） |
|---|---|---|---|
| 3 | 2026 | 改善 | IVERMECTIN and FENBENDAZOLE Testimonial - 84 year old NEW JERSEY man with Pelvic Neuroendocrine mass reports after 6 months: tumors shrinking |

## 胸腺腫 (1)

| # | 年 | 結果 | タイトル（原文） |
|---|---|---|---|
| 1 | 2025 | 改善 | IVERMECTIN and FENBENDAZOLE Testimonial - 41 year old man in Japan with Thymoma and Myasthenia Gravis sees improvement in both after 3 months! |

# 付録B　その他の疾患に関する体験談

がん以外を扱った体験談53件です。

| # | 年 | タイトル（原文） |
|---|---|---|
| 1 | 2024 | IVERMECTIN TESTIMONIAL from UK Aug.26, 2024 |
| 2 | 2024 | IVERMECTIN Testimonial - Parkinson's Disease patient sees significant improvement in symptoms after one month of escalating dose regimen. |
| 3 | 2024 | IVERMECTIN Testimonial - Pfizer COVID-19 mRNA Vaccine Injuries - Young Australian woman recovers from multiple mRNA Vaccine injuries (polyarthritis, pericarditis, blood clots, and more) in 2 months! |
| 4 | 2024 | IVERMECTIN and "Worst Cystic Acne I've ever seen" Testimonial - 18 year old boy with Down Syndrome has a miraculous recovery with Ivermectin |
| 5 | 2024 | IVERMECTIN and Cystic Acne Testimonial - Cystic Acne is the most severe form |
| 6 | 2024 | IVERMECTIN and DEMENTIA Testimonial - 97 year old patient begins to remember with IVERMECTIN - one of the most touching stories I've received! |
| 7 | 2024 | IVERMECTIN and Dementia Testimonial from Brazil - 82 year old man with memory problems finds relief with Ivermectin after his family reads my previous testimonial |
| 8 | 2024 | IVERMECTIN and LYME DISEASE - Testimonial and Research |
| 9 | 2024 | IVERMECTIN and LYME Disease Testimonial - 40s year old woman with severe neuropathy, arthritis and fatigue healed with Ivermectin |
| 10 | 2024 | IVERMECTIN in DIVERTICULITIS Testimonial - one week makes a huge difference! |
| 11 | 2024 | IVERMECTIN is better than any allergy pill as it is long acting - Testimonial from a Canadian nurse who grew up with Ivermectin on a farm |
| 12 | 2024 | TOPICAL IVERMECTIN Testimonials |
| 13 | 2025 | DMSO / CASTOR Oil Eye Drops Testimonials - Vision Problems Successfully Treated - 11 short and fascinating Testimonials! |
| 14 | 2025 | FENBENDAZOLE Testimonial in Multiple Sclerosis - the research exists but it's hidden! |
| 15 | 2025 | IVERMECTIN Testimonial - 12 year old Gymnast diagnosed with Ankylosing Spondylitis sees major improvement! |
| 16 | 2025 | IVERMECTIN Testimonial - 40s year old man from France successfully treated Autoimmune Inflammatory Gastritis with Metaplasia with only Ivermectin. |
| 17 | 2025 | IVERMECTIN Testimonial - Diabetes Type 1 |
| 18 | 2025 | IVERMECTIN Testimonial - I helped a patient with Asthma, but just a few days ago, he was targeted by the FDA. This is outrageous! |
| 19 | 2025 | IVERMECTIN Testimonial - New York patient living in Taiwan, suffering from LYME DISEASE becomes completely symptom free after 2 months of Ivermectin! |
| 20 | 2025 | IVERMECTIN Testimonial - Topical use on a baby's severe facial rash |
| 21 | 2025 | IVERMECTIN Testimonial in Dementia - 92 year old mother in Japan has incredible response to low dose Ivermectin in her last months |
| 22 | 2025 | IVERMECTIN Testimonials - Vascular Dementia, Alzheimer's Dementia, Cognitive Decline, End of Life and more - 6 amazing cases unlike anything you've seen! |
| 23 | 2025 | IVERMECTIN Testimonials in Musculoskeletal Conditions - Three unusual and unexpected testimonials - back pain, muscle spasms, pneumothorax |
| 24 | 2025 | IVERMECTIN and DEMENTIA Testimonial - 93 year old Grandma recovers dramatically with low dose Ivermectin! |
| 25 | 2025 | IVERMECTIN and FENBENDAZOLE Testimonial - 16 year old Canadian boy with Lyme disease sees improvement after 3 months! |
| 26 | 2025 | IVERMECTIN and FENBENDAZOLE Testimonial - 68 year old woman with Abnormal pap test that returns negative after 4 months |
| 27 | 2025 | IVERMECTIN and FENBENDAZOLE Testimonial - 78 year old Nebraska PARKINSON'S DISEASE patient of 8 years, cured after 4 months! |
| 28 | 2025 | IVERMECTIN and FENBENDAZOLE Testimonial - 88 year old woman has improving Macular Degeneration, blindness in one eye, and Restless Leg Syndrome! |
| 29 | 2025 | IVERMECTIN and FENBENDAZOLE Testimonial - PSORIASIS - Eight Cases |
| 30 | 2025 | IVERMECTIN and FENBENDZOLE Testimonial - 43 year old Canadian man clears his PSORIASIS in 3 months! |

| # | 年 | タイトル（原文） |
|---|---|---|
| 31 | 2025 | IVERMECTIN and FIBROMYALGIA Testimonial - Five days into an unprecedented way of treating a severely debilitating disease. A little Christmas miracle |
| 32 | 2025 | IVERMECTIN and FIBROMYALGIA Testimonials - 20 Short Cases! |
| 33 | 2025 | IVERMECTIN and METFORMIN Testimonial - Man with Type 2 Diabetes reports improved glucose control |
| 34 | 2025 | IVERMECTIN, FENBENDAZOLE and MEBENDAZOLE Testimonials - 50 Testimonials since Big Pharma attacks started 3 weeks ago! (Part 1) |
| 35 | 2025 | IVERMECTIN, FENBENDAZOLE and MEBENDAZOLE Testimonials - 50 Testimonials since Big Pharma attacks started 3 weeks ago! (Part 2) |
| 36 | 2026 | BREAKING NEWS: Big Pharma is now posting FAKE Ivermectin, Mebendazole and Fenbendazole testimonials, using bots based in Africa! |
| 37 | 2026 | CANINE IVERMECTIN and FENBENDAZOLE Testimonial |
| 38 | 2026 | DMSO 55 Mini-Testimonials (Part 2) - what are people using DMSO for? Some uses are well known, others are surprising and shocking! |
| 39 | 2026 | DMSO 60 Mini-Testimonials (Part 1) - what are people using DMSO for? Some uses are well known, others are surprising and shocking! |
| 40 | 2026 | DMSO 68 Mini-Testimonials (Part 3) - what are people using DMSO for? Some uses are well known, others are surprising and shocking! |
| 41 | 2026 | IVERMECTIN AND FENBENDAZOLE TESTIMONIAL FROM FLORIDA ! |
| 42 | 2026 | IVERMECTIN and CASTOR OIL Testimonial - FIBROMYALGIA dramatically improved! |
| 43 | 2026 | IVERMECTIN and CROHN'S Disease (or Ulcerative Colitis) - 30 Testimonials (short) |
| 44 | 2026 | IVERMECTIN and DIABETES: 20 Testimonials (short) |
| 45 | 2026 | IVERMECTIN and FENBENDAZOLE Testimonial - 67 year old Priest in ITALY shares his experience after 6 months: PSA drops 10 to 5.8, imaging improves! |
| 46 | 2026 | IVERMECTIN and HERPES - 20 Quick Testimonials |
| 47 | 2026 | IVERMECTIN and LACTOFERRIN TESTIMONIAL - Oscar Nacu (Philippines, Aug.2022) |
| 48 | 2026 | IVERMECTIN and LUPUS (SLE) - 30 Testimonials (short) |
| 49 | 2026 | IVERMECTIN and LYME DISEASE (and Alpha-Gal Syndrome) - 50 Testimonials (short) |
| 50 | 2026 | IVERMECTIN and RHEUMATOID ARTHRITIS: 30 Testimonials (short) |
| 51 | 2026 | IVERMECTIN, FENBENDAZOLE and DMSO Testimonial - 64 year old Ohio man with Rheumatoid Arthritis reports after 2 months ("fantastic results")! |
| 52 | 2026 | IVERMECTIN, FENBENDAZOLE, DMSO, Quercetin Testimonial: 64 year old OHIO Man with Rheumatoid Arthritis for 30 years (Hydroxychloroquine stopped working) reports after 6 months: incredible improvements! |
| 53 | 2026 | IVERMECTIN, FENBENDAZOLE, Methylene Blue, Curcumin Testimonial - 79 year old Northern California man with Parkinson’s Disease reports after 8 months |

# 出典


1. Makis W, Baghli I, Martinez P. Fenbendazole as an Anticancer Agent? A Case Series of Self-Administration in Three Patients. Case Rep Oncol. 2025;18(1):856–863. doi:10.1159/000546362. PMID 40605964. pubmed.ncbi.nlm.nih.gov/40605964
2. Retraction Statement. Case Rep Oncol. 2026;19(1):169. karger.com/cro/article/19/1/169
3. Makis W, Baghli I, Marik P, ほか. Mitochondrial-Stem Cell Connection in Cancer Treatment: A Hybrid Orthomolecular Protocol. Journal of Orthomolecular Medicine, 2024年9月（タイトルは二次情報による）
4. Science Feedback. Lack of evidence for cancer treatment protocol that recommends antiparasitic drugs ivermectin and mebendazole. science.feedback.org
5. Makis Health（Substack）投稿一覧 2023〜2026年。makisw.substack.com（2026年11月16日取得）
6. W. Makis（X）「over 1000 Success Stories」「helped over 9000 Cancer patients」。x.com/MakisMedicine
7. Cancer Advisor. Dr William Makis Ivermectin Protocol 2026（146人の推計の出典）。cancer.aestheticsadvisor.com
8. PubMed著者検索「Makis W」、米国国立医学図書館、2026年11月16日

# 著者について

シン・キホ（Kiho Shin）。健康・消費者関連のデータを収集・分析しています。詳しくは kihoshin.com をご覧ください。

© 2026 Kiho Shin。付録に掲載した体験談のタイトルは、分析を目的としてMakis Health（makisw.substack.com）から引用したもので、著作権はそれぞれの著者に帰属します。データ取得日：2026年11月16日。誤りのご指摘はkihoshin.comまでお寄せください。